

Image not found or type unknown

HN : 5207054

Name : นายวิเล็ด ภูครองพลอย

Gender : ชาย

Age : 65 ปี

Operation Date : 29-05-2568 (11:30:)

โครงการคัดกรองมะเร็งลำไส้ (Colonoscopy Screening)
Screening Report (Colonoscopy)

ENDOSCOPIST

ASSISTANTS

ATTENDENT

นายแพทย์จักรกริช เลื่อนคำแสน วิทยาธรณ์, นวรัตน์

PATIENT IN: 11:26:

OPERATION TIME : 11:30:00 - 11:48:00 (18 Minutes)

WITHDRAWAL TIME : 11:35:00 - 11:48:00 (13 Minutes)

INSERTION TIME : 11:30:00 - 11:35:00 (5 Minutes)

PLACE :

ENDOSCOPE USED :

BRIEF HISTORY :

INDICATION : Fit Positive

ANESTHESIA : IV sedation
ประทีป

MEDICATION : N/A

BOWEL PREPARATION : Good

TECHNIQUE : None

FINDINGS:

Anal canal:	Normal
Rectum:	Normal
Sigmoid Colon:	polyp at sigmoid (20 cm)
Descending Colon:	Normal
Splenic flexure:	Normal
Transverse Colon:	Normal
Hepatic flexure:	Normal
Ascending Colon:	Normal
Appendiceal Orifice:	Normal
Cecum:	Normal
Terminal ileum:	Normal

POST-DIAGNOSTIC

K635 Colonic polyp

PROCEDURE

4523 Colonoscopy

4542 Polypectomy

COMPLICATION : None Complication

ESTIMATED BLOOD LOSS : N/A

BLOOD TRANSFUSION : N/A

PLAN : N/A



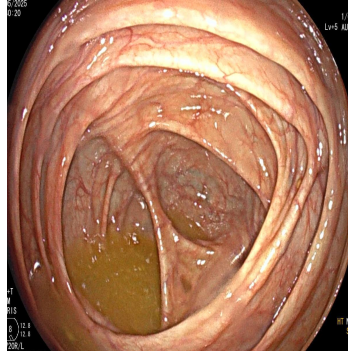

[1]Cecum



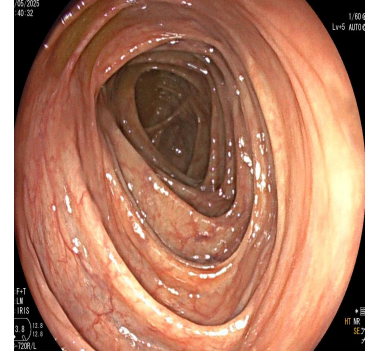

[2]Ascending Colon



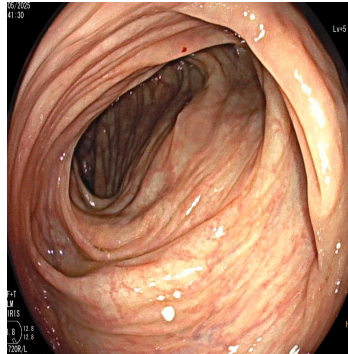

[3]Transverse Colon



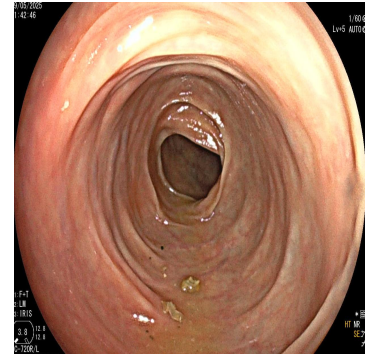

[4]Descending Colon



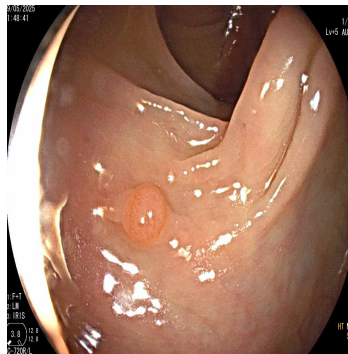

[5]Sigmoid Colon



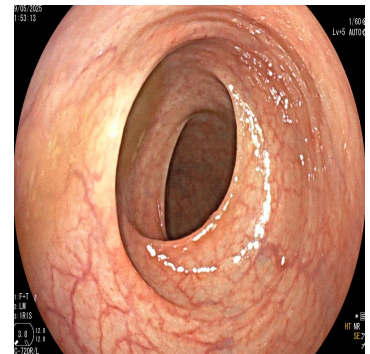

[6]Rectum

Signature _____ นายแพทย์จักรกริช เลื่อนคำแสน

Reported by EndoCAPTURE