



โรงพยาบาลยางตลาด

87 หมู่ที่ 20 ถนน ศรีจันทร์ ตำบล ยางตลาด อำเภอยางตลาด กาฬสินธุ์ 46120

HN : 5306913

Name : น.ส.พรรณิ บุญไชยโย

Gender : หญิง

Age : 59 ปี

Operation Date : 10-06-2568 (10:00:00)

โครงการคัดกรองมะเร็งลำไส้ (Colonoscopy Screening)

Screening Report (Colonoscopy)

ENDOSCOPIST

นพ.บัญชา ปัทธารัตน์

ASSISTANTS

N/A

ATTENDENT

PATIENT IN: 09:59:00

OPERATION TIME : -

WITHDRAWAL TIME :

INSERTION TIME :

PLACE :

ENDOSCOPE USED :

BRIEF HISTORY :

INDICATION : Fit Positive

ANESTHESIA : IV sedation

MEDICATION : N/A

BOWEL PREPARATION : Excellent

TECHNIQUE : None

FINDINGS:

Anal canal:	Normal
Rectum:	Normal
Sigmoid Colon:	Normal
Descending Colon:	Normal
Splenic flexure:	Normal
Transverse Colon:	sessile polyp 3 mm
Hepatic flexure:	Normal
Ascending Colon:	Normal
Appendiceal Orifice:	Normal
Cecum:	Normal
Terminal ileum:	N/A

POST-DIAGNOSTIC

K635 Colonic polyp

Diverticulosis/Diverticulum

PROCEDURE

4523 Colonoscopy

4542 Polypectomy

COMPLICATION : None Complication

ESTIMATED BLOOD LOSS : N/A

BLOOD TRANSFUSION : N/A

PLAN : N/A



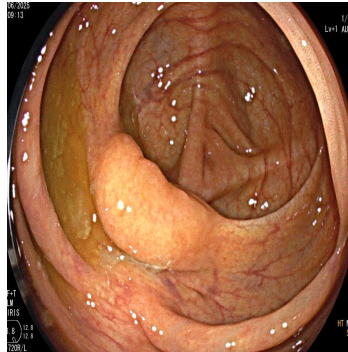

[1]Cecum



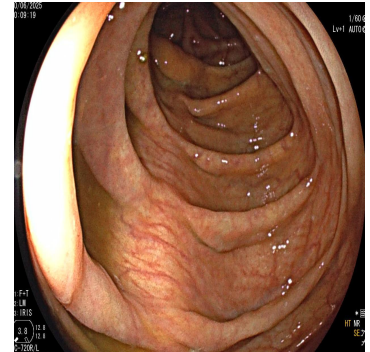

[2]Ascending Colon



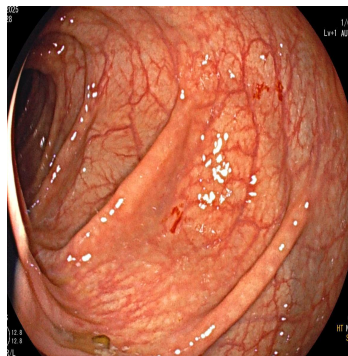

[3]Hepatic flexure



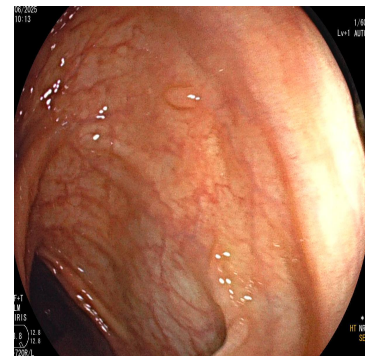

[4]Transverse Colon



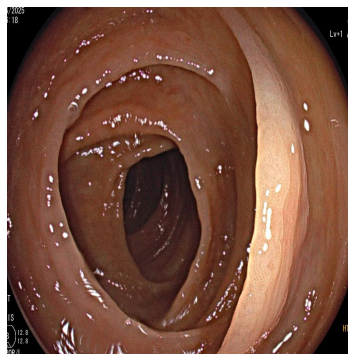

[5]Transverse Colon



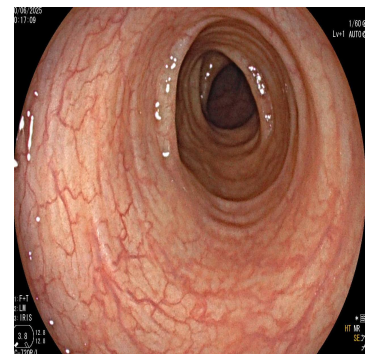

[6]Descending Colon



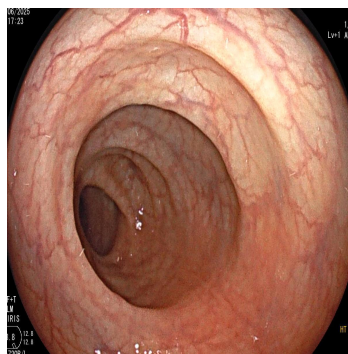

[7]Sigmoid Colon



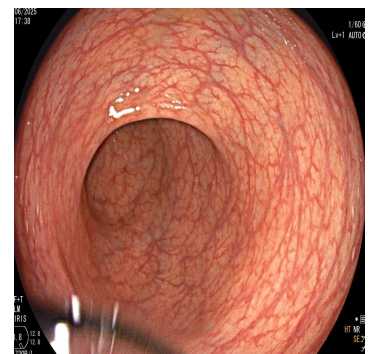

[8]Rectum

Signature

25 Dr.

นพ.บัญชา ปัทธารัตน์

Reported by EndoCAPTURE