



โรงพยาบาลยางตลาด

87 หมู่ที่ 20 ถนน ศรีจันทร์ ตำบล ยางตลาด อำเภอยางตลาด กาฬสินธุ์ 46120

HN : 5307831

Name : นางยนต์ จอฬา

Gender : หญิง

Age : 71 ปี

Operation Date : 01-07-2568 (10:52:00)

โครงการคัดกรองมะเร็งลำไส้ (Colonoscopy Screening)

Screening Report (Colonoscopy)

ENDOSCOPIST

นพ.บัญชา ปัทธารัตน์

ASSISTANTS

สุษานันท์, ธีรพงศ์, พาริดา

ATTENDENT

PATIENT IN: 10:50:00

OPERATION TIME : 10:52:00 - 11:11:00 (19 Minutes)

WITHDRAWAL TIME : 11:00:00 - 11:11:00 (11 Minutes)

INSERTION TIME : 10:52:00 - 11:00:00 (8 Minutes)

PLACE :

ENDOSCOPE USED :

BRIEF HISTORY :

INDICATION : LGIB

เจ็บ

ANESTHESIA : IV sedation

เจ็บเล็กน้อย

MEDICATION : N/A

Boston Bowel Prep Score : -

BOWEL PREPARATION : None

TECHNIQUE : None

FINDINGS:

Anal canal:

normal

Rectum:

circumferential mass 15 cm from AV, can pass scope

Sigmoid Colon:

pedunculate polyp 1.5 cm at 30 cm from AV

Descending Colon:

diverticulosis

Splenic flexure:

diverticulosis

Transverse Colon:

sessile polyp 5 mm

Hepatic flexure:

diverticulosis

Ascending Colon:

diverticulosis

Appendiceal Orifice: normal

Cecum:

diverticulosis

Terminal ileum:

N/A

POST-DIAGNOSTIC

C20 CA Rectum

K635 Colonic polyp

Diverticulosis/Diverticulum

PROCEDURE

4523 Colonoscopy

4542 Polypectomy

4525 Biopsy

Hemoclip 1 pcs.

COMPLICATION : No Immediate Complication

ESTIMATED BLOOD LOSS : N/A

BLOOD TRANSFUSION : N/A

PLAN : N/A



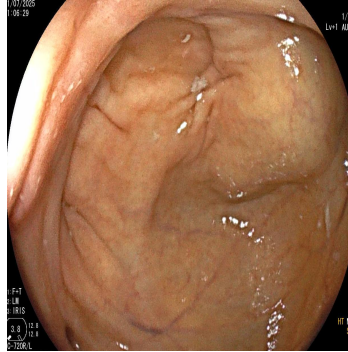

[1]Cecum



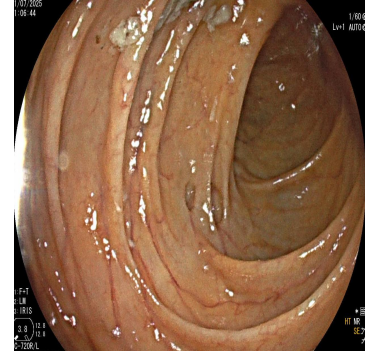

[2]Ascending Colon



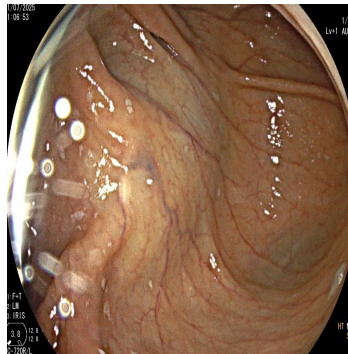

[3]Hepatic flexure



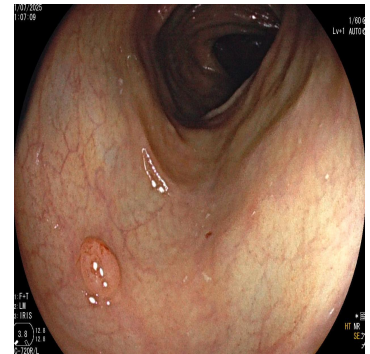

[4]Transverse Colon



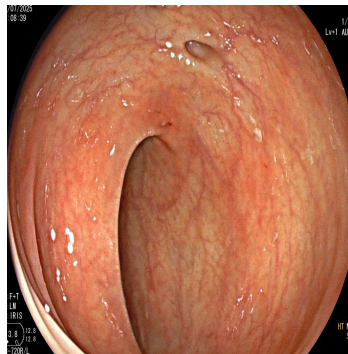

[5]Splenic flexure



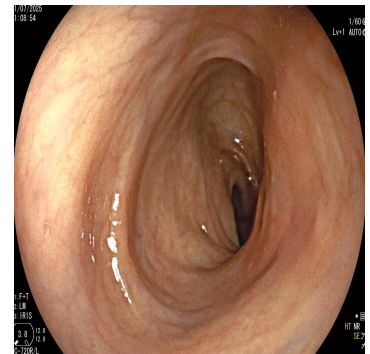

[6]Descending Colon



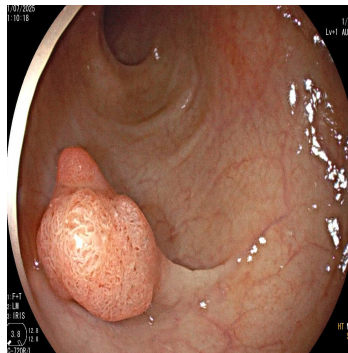

[7]Sigmoid Colon



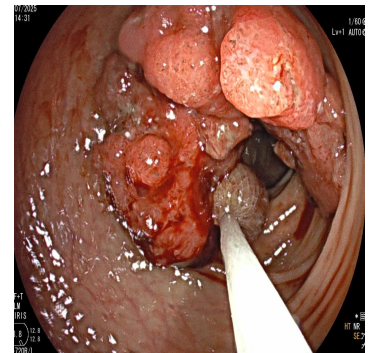

[8]Rectum

Signature

25 มิ.

นพ.บัญชา ปัทธารัตน์

Reported by EndoCAPTURE