



โครงการคัดกรองมะเร็งลำไส้ (Colonoscopy Screening)

Screening Report (Colonoscopy)

ENDOSCOPIST

นพ.บัญชา ปัทธารัตน์

ASSISTANTS

ปัทมา,ธีรพงศ์,พัริดา

ATTENDENT**PATIENT IN:** 15:28:30**OPERATION TIME :** 15:29:15 - 16:00:00 (30 Minutes)**WITHDRAWAL TIME :** 15:36:25 - 16:00:00 (23 Minutes)**INSERTION TIME :** 15:29:15 - 15:36:25 (7 Minutes)**PLACE :****ENDOSCOPE USED :****BRIEF HISTORY :****INDICATION :****ANESTHESIA :** IV sedation

ศุภลักษณ์/ว.สชต

MEDICATION : Propofol**PRE-DIAGNOSTIC :** stool occult blood+**BOWEL PREPARATION :** Good**TECHNIQUE :** None**FINDINGS:****Anal canal:**

N/A

Rectum:

Large sessile polyp 20 mm at 5 cm from AV, plan set Transanal excision

Sigmoid Colon:

predunculate polyp 10 mm at 30 cm from AV, polypectomy was done

Descending Colon:

multiple sessile polyp 5-10 mm, polypectomy was done

Splenic flexure:

Normal

Transverse Colon:

multiple sessile polyp 5-10 mm, polypectomy was done

Hepatic flexure:

Normal

Ascending Colon:

multiple sessile polyp 5-8 mm, polypectomy was done

Appendiceal Orifice: Normal**Cecum:**

Normal

Terminal ileum:

N/A

POST-DIAGNOSTIC**C20 CA Rectum****K635 Colonic polyp****Diverticulosis/Diverticulum****PROCEDURE****4523 Colonoscopy****4542 Polypectomy****Hemoclip 3 pcs. 4543 Adrenalin injection****SPECIMEN :** polyp colon Bottle**COMPLICATION :** None Complication**ESTIMATED BLOOD LOSS :** N/A**BLOOD TRANSFUSION :** N/A**PLAN :** N/A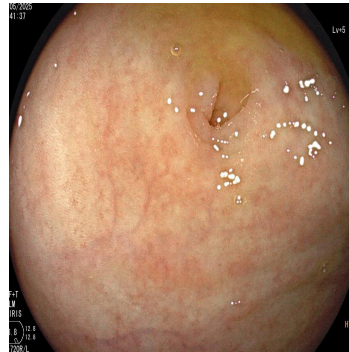 **[1]Cecum**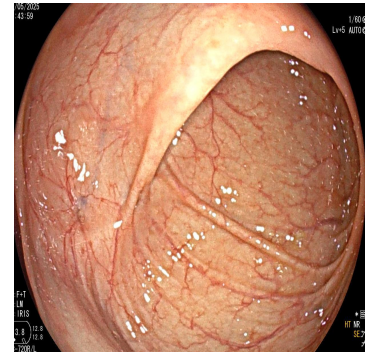 **[2]Ascending Colon**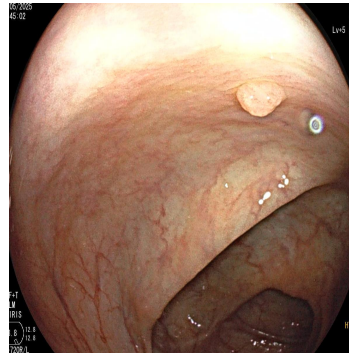 **[3]Ascending Colon**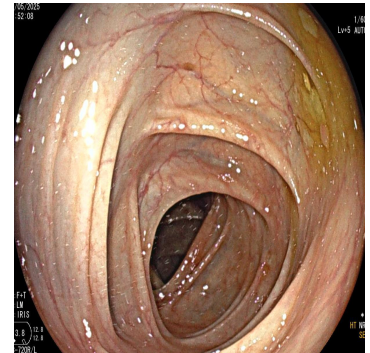 **[4]Transverse Colon**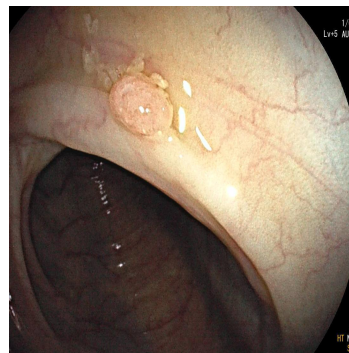 **[5]Transverse Colon**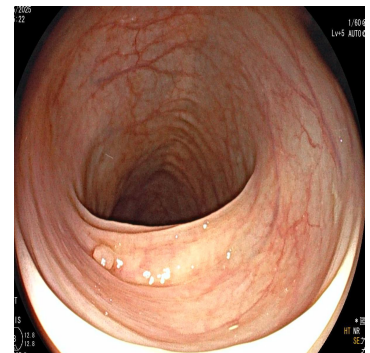 **[6]Descending Colon**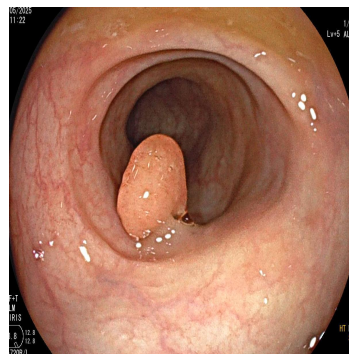 **[7]Descending Colon**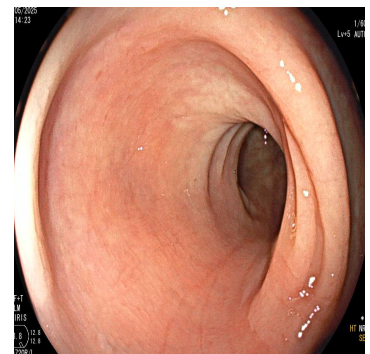 **[8]Sigmoid Colon**

Signature _____ นพ.บัญชา ปัทธารัตน์

Reported by EndoCAPTURE



Medica Healthcare

989/17, แขวงนวลจันทร์ เขตบึงกุ่ม กรุงเทพมหานคร 10230

HN : 5308722

Name : นางทองเหรียญ ศรีโสภา

Gender : หญิง

Age : 76 ปี

Operation Date : 25-05-2568 (15:29:15)

โครงการคัดกรองมะเร็งลำไส้ (Colonoscopy Screening)

Screening Report (Colonoscopy)



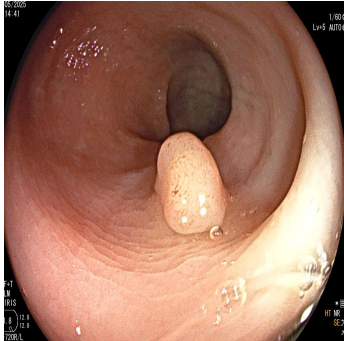

[9] Sigmoid Colon



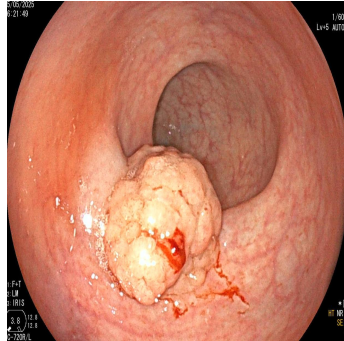

[10] Rectum

Signature _____ นพ.บัญชา ภัตถารัตน์

Reported by EndoCAPTURE