



โครงการคัดกรองมะเร็งลำไส้ (Colonoscopy Screening)

Screening Report (Colonoscopy)

ENDOSCOPIST

พว.บัญชา ปัทถารัตน์

ASSISTANTS

ณนภกฤต,วิภากรณ

ATTENDENT

PATIENT IN: 17:30:

OPERATION TIME : 17:35:00 - 17:48:00 (13 Minutes)

WITHDRAWAL TIME : 17:38: - 17:48:00 (10 Minutes)

INSERTION TIME : 17:35:00 - 17:38:00 (3 Minutes)

PLACE :

ENDOSCOPE USED :

BRIEF HISTORY :

INDICATION : Fit Positive

ANESTHESIA : IV sedation

เสาวนีย์

MEDICATION : N/A

BOWEL PREPARATION : Good

TECHNIQUE : None

FINDINGS:

Anal canal: Normal

Rectum: Normal

Sigmoid Colon: Normal

Descending Colon: Normal

Splenic flexure: Normal

Transverse Colon: sessile polyp 3 mm

Hepatic flexure: Normal

Ascending Colon: Normal

Appendiceal Orifice: Normal

Cecum: Normal

Terminal ileum: N/A

POST-DIAGNOSTIC

K635 Colonic polyp

PROCEDURE

4523 Colonoscopy

4542 Polypectomy

COMPLICATION : None Complication

ESTIMATED BLOOD LOSS : N/A

BLOOD TRANSFUSION : N/A

PLAN : N/A

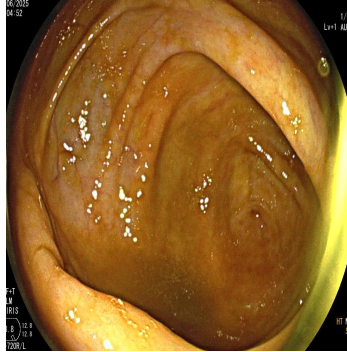

[1]Cecum

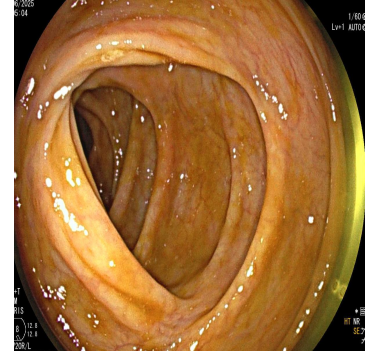

[2]Ascending Colon

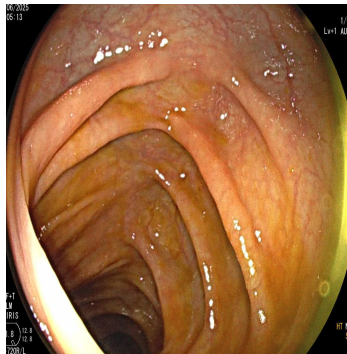

[3]Hepatic flexure

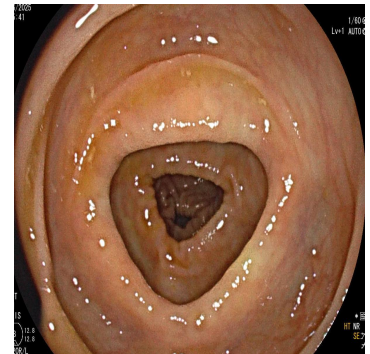

[4]Transverse Colon

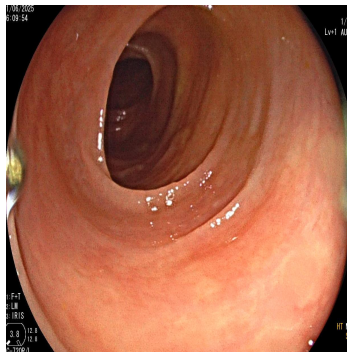

[5]Descending Colon

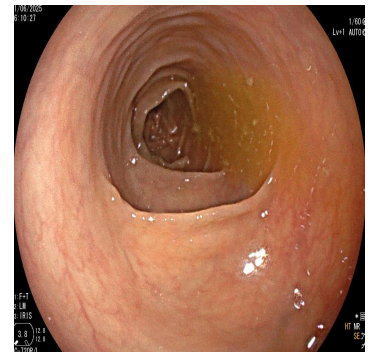

[6]Sigmoid Colon

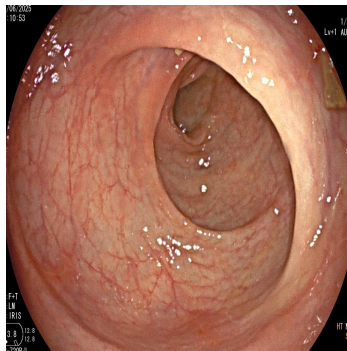

[7]Rectum

Signature _____ พว.บัญชา ปัทถารัตน์

Reported by EndoCAPTURE