



โรงพยาบาลยางตลาด

87 หมู่ที่ 20 ถนน ศรีจันทร์ ตำบล ยางตลาด อำเภอยางตลาด กาฬสินธุ์ 46120

HN : 5409274

Name : คำม่าย ภูนาหา

Gender : หญิง

Age : 63 ปี

Operation Date : 06-04-3111 (10:04:)

โครงการคัดกรองมะเร็งลำไส้ (Colonoscopy Screening)

Screening Report (Colonoscopy)

ENDOSCOPIST

นพ.บัญชา ปัทถารัตน์

ASSISTANTS

N/A

ATTENDENT

PATIENT IN: 10:03:00

OPERATION TIME : 10:04:00 - 10:14:00 (10 Minutes)

WITHDRAWAL TIME : 10:10: - 10:14:00 (4 Minutes)

INSERTION TIME : 10:04:00 - 10:10:00 (6 Minutes)

PLACE :

ENDOSCOPE USED :

BRIEF HISTORY :

INDICATION : Fit Positive

ANESTHESIA : IV sedation

MEDICATION : N/A

BOWEL PREPARATION : Good

TECHNIQUE : None

FINDINGS:

Anal canal:	Normal
Rectum:	Normal
Sigmoid Colon:	Normal
Descending Colon:	Normal
Splenic flexure:	Normal
Transverse Colon:	diverticulosis
Hepatic flexure:	Normal
Ascending Colon:	diverticulosis
Appendiceal Orifice:	Normal
Cecum:	diverticulosis
Terminal ileum:	N/A

POST-DIAGNOSTIC

Diverticulosis/Diverticulum

PROCEDURE

4523 Colonoscopy

COMPLICATION : None Complication

ESTIMATED BLOOD LOSS : N/A

BLOOD TRANSFUSION : N/A

PLAN : N/A



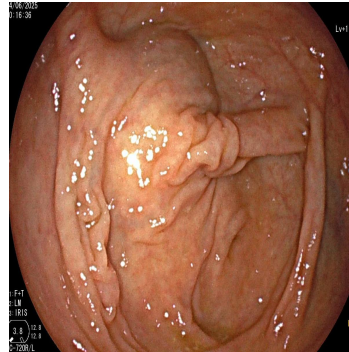

[1]Cecum



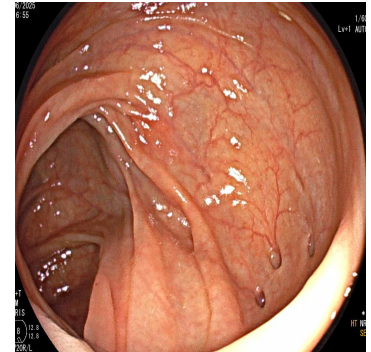

[2]Ascending Colon



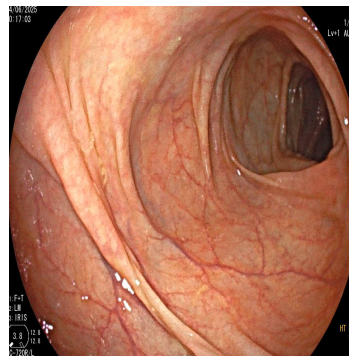

[3]Hepatic flexure



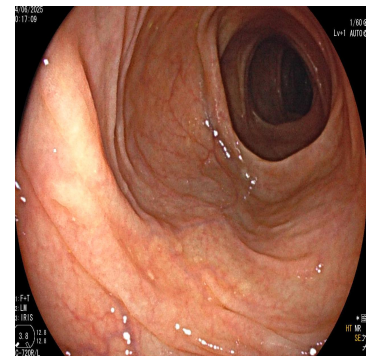

[4]Transverse Colon



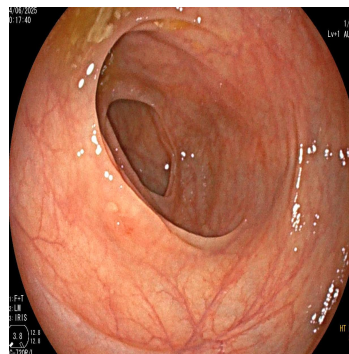

[5]Splenic flexure



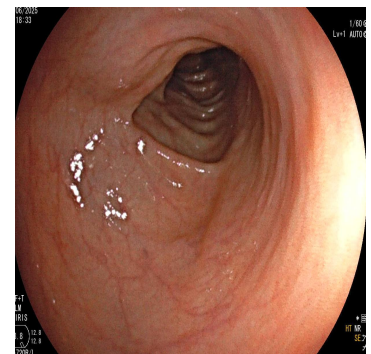

[6]Descending Colon



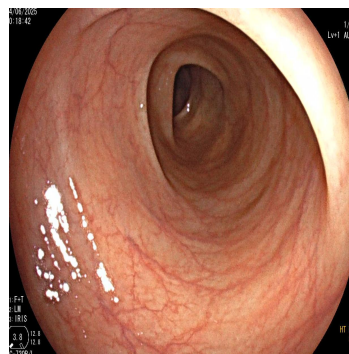

[7]Sigmoid Colon



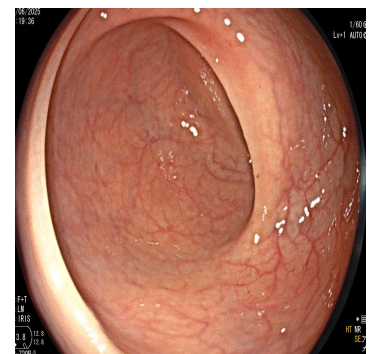

[8]Rectum

Signature

25 มี.

นพ.บัญชา ปัทถารัตน์

Reported by EndoCAPTURE