



โรงพยาบาลยางตลาด

87 หมู่ที่ 20 ถนน ศรีจันทร์ ตำบล ยางตลาด อำเภอยางตลาด กาฬสินธุ์ 46120

HN : 5501602

Name : นายคำไพ อินทะชัย

Gender : ชาย

Age : 63 ปี

Operation Date : 10-06-2568 (11:11:)

โครงการคัดกรองมะเร็งลำไส้ (Colonoscopy Screening)

Screening Report (Colonoscopy)

ENDOSCOPIST

นพ.บัญชา ปัทถารัตน์

ASSISTANTS

ปัทมา/นวรัตน์

ATTENDENT

PATIENT IN: 11:10:

OPERATION TIME : 11:11:00 - 11:15:00 (4 Minutes)

WITHDRAWAL TIME : 11:13:00 - 11:15:00 (2 Minutes)

INSERTION TIME : 11:11:00 - 11:13:00 (2 Minutes)

PLACE :

ENDOSCOPE USED :

BRIEF HISTORY :

INDICATION : Fit Positive

ANESTHESIA : IV sedation

MEDICATION : N/A

BOWEL PREPARATION : Good

TECHNIQUE : None

FINDINGS:

Anal canal:

Normal

Rectum:

Normal

Sigmoid Colon:

diverticulosis

Descending Colon:

diverticulosis

Splenic flexure:

diverticulosis

Transverse Colon:

diverticulosis

Hepatic flexure:

diverticulosis

Ascending Colon:

diverticulosis

Appendiceal Orifice:

Normal

Cecum:

diverticulosis

Terminal ileum:

N/A

POST-DIAGNOSTIC

Diverticulosis/Diverticulum

PROCEDURE

4523 Colonoscopy

COMPLICATION : None Complication

ESTIMATED BLOOD LOSS : N/A

BLOOD TRANSFUSION : N/A

PLAN : N/A



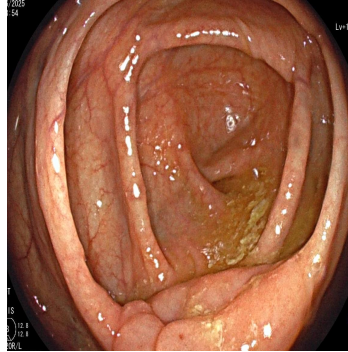

[1]Cecum



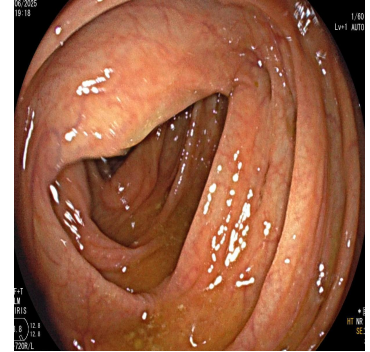

[2]Ascending Colon



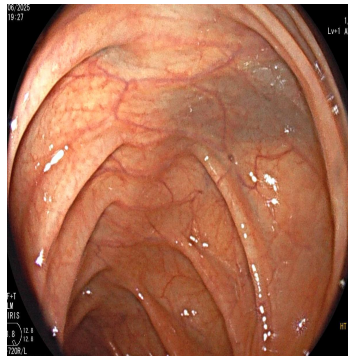

[3]Hepatic flexure



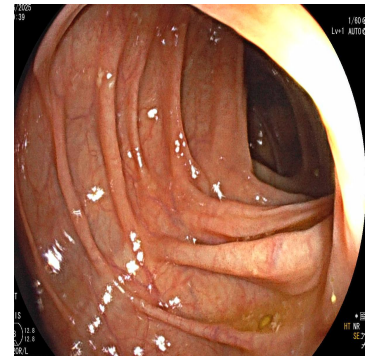

[4]Transverse Colon



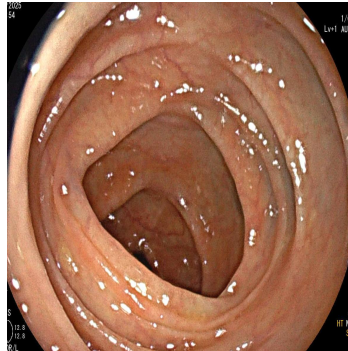

[5]Splenic flexure



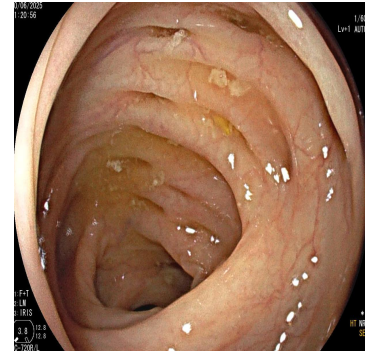

[6]Descending Colon



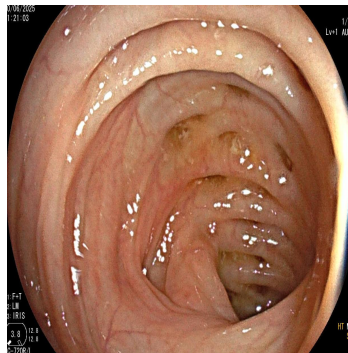

[7]Sigmoid Colon



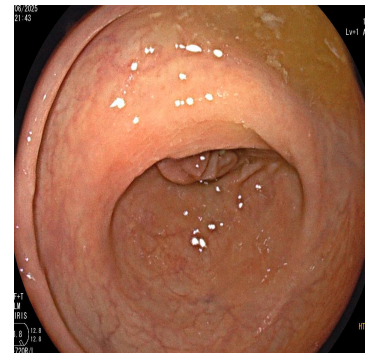

[8]Rectum

Signature

25 มิ.

นพ.บัญชา ปัทถารัตน์

Reported by EndoCAPTURE