

โครงการคัดกรองมะเร็งลำไส้ (Colonoscopy Screening)
Screening Report (EGD)

ENDOSCOPIST

นพ.บัญชา ปัทธารัตน์

ASSISTANTS

ภัทมา, นวรัตน์, ธีรพงษ์

ATTENDENT

OPERATION TIME : 10:09:00 - 10:14:00 (5 Minutes)

PLACE :

ENDOSCOPE USED :

BRIEF HISTORY :

INDICATION : Dyspepsia

ANESTHESIA : Topical

MEDICATION : 10% Xylocain spray

GASTRIC CONTENT : Clear

FINDINGS:

Oropharynx: Normal

Larynx: Normal

Esophagus: lower esophagitis

EG Junction: loose sphincter

Cardia: Normal

Fundus: Normal

Body: Normal

Incisura: Normal

Antrum: Normal

Pylorus: Normal

Duodenal Bulb: Normal

2nd part Duo.: Normal

Duodenum: Normal

Ampulla: Normal

POST-DIAGNOSTIC

K210 GERD with esophagitis

PROCEDURE

4413 EGD

RAPID UREASE TEST : Pending

COMPLICATION : No Immediate Complication

PLAN : N/A



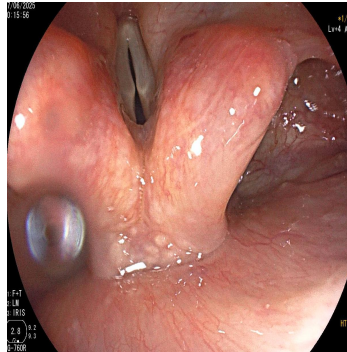

[1]Oropharynx



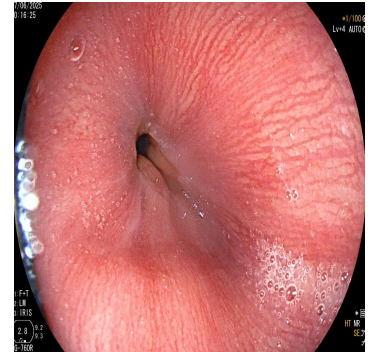

[2]Esophagus



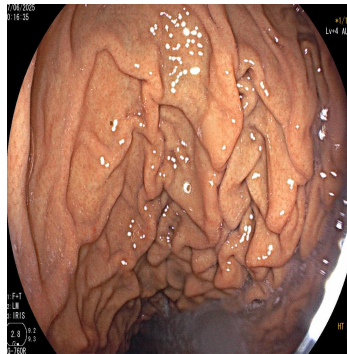

[3]Body



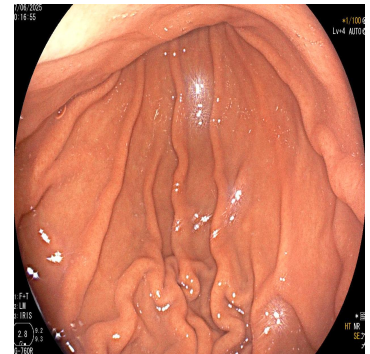

[4]Antrum



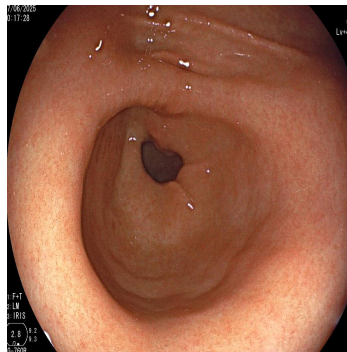

[5]Pylorus



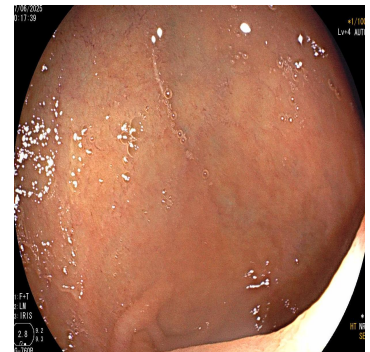

[6]Duodenal Bulb



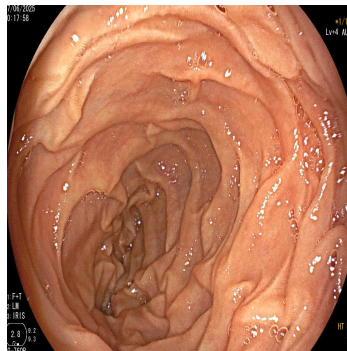

[7]2nd part Duo.



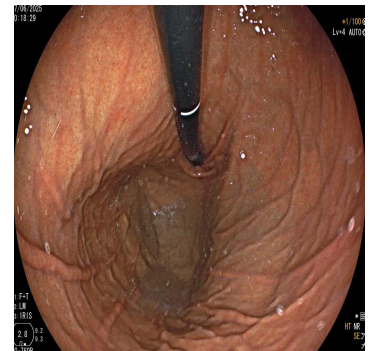

[8]Fundus

Signature

25 Dr.

นพ.บัญชา ปัทธารัตน์

Reported by EndoCAPTURE