

Image not found or type unknown

HN : 5708631

Name : นางคำปุ่น ภูผายาง

Gender : หญิง

Age : 56 ปี

Operation Date : 29-05-2568 (14:40:00)

โครงการคัดกรองมะเร็งลำไส้ (Colonoscopy Screening)
Screening Report (Colonoscopy)

ENDOSCOPIST

นพ.บัญชา ปัทถารัตน์

ASSISTANTS

วิภากรณ, นวรัตน์, ธีรพงศ์

ATTENDENT

PATIENT IN: 14:38:

OPERATION TIME : 14:40:00 - 14:48:00 (8 Minutes)

WITHDRAWAL TIME : 14:43:00 - 14:48: (5 Minutes)

INSERTION TIME : 14:40:00 - 14:43:00 (3 Minutes)

PLACE :

ENDOSCOPE USED :

BRIEF HISTORY :

INDICATION : Fit Positive

ANESTHESIA : IV sedation

ประเทีย

MEDICATION : N/A

BOWEL PREPARATION : Good

TECHNIQUE : None

FINDINGS:

Anal canal:	Normal
Rectum:	Normal
Sigmoid Colon:	Normal
Descending Colon:	Normal
Splenic flexure:	Normal
Transverse Colon:	Normal
Hepatic flexure:	Normal
Ascending Colon:	Normal
Appendiceal Orifice:	Normal
Cecum:	Normal
Terminal ileum:	N/A

POST-DIAGNOSTIC

Normal Colonoscopy

PROCEDURE

4523 Colonoscopy

COMPLICATION : None Complication

ESTIMATED BLOOD LOSS : N/A

BLOOD TRANSFUSION : N/A

PLAN : N/A



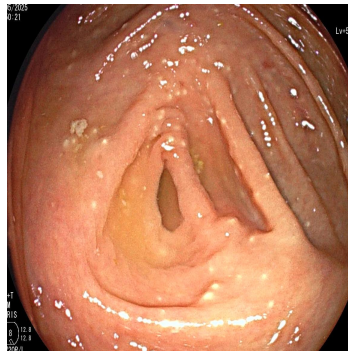

[1]Cecum



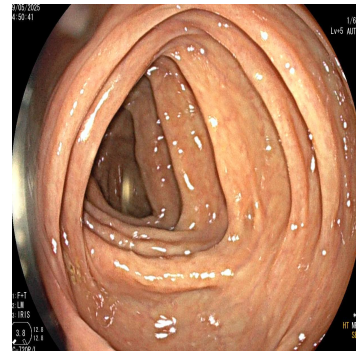

[2]Ascending Colon



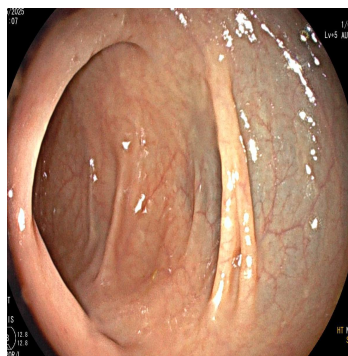

[3]Hepatic flexure



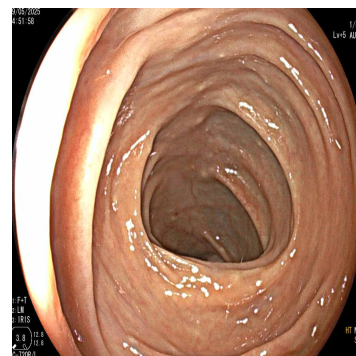

[4]Transverse Colon



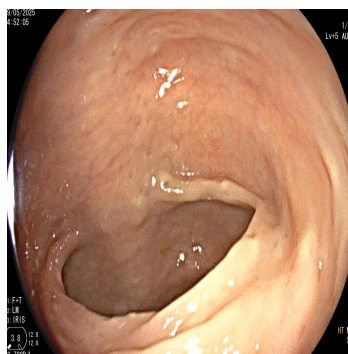

[5]Splenic flexure



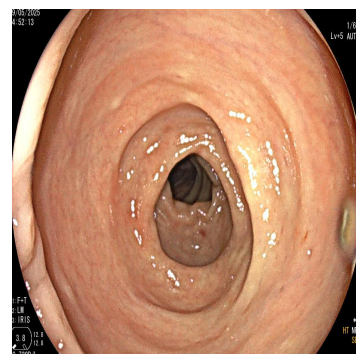

[6]Descending Colon



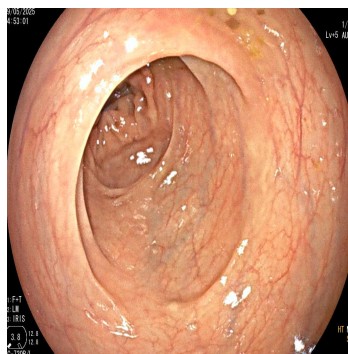

[7]Sigmoid Colon



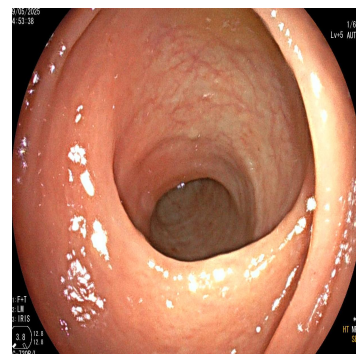

[8]Rectum

Signature _____ นพ.บัญชา ปัทถารัตน์

Reported by EndoCAPTURE