



โรงพยาบาลยางตลาด

87 หมู่ที่ 20 ถนน ศรีจันทร์ ตำบล ยางตลาด อำเภอยางตลาด กาฬสินธุ์ 46120

HN : 6417785

Name : นายจันดา ทีโสดา

Gender : ชาย

Age : 61 ปี

Operation Date : 15-06-3111 (11:36:00)

## โครงการคัดกรองมะเร็งลำไส้ (Colonoscopy Screening)

### Screening Report (Colonoscopy)

#### ENDOSCOPIST

นพ.บัญชา ปัทธารัตน์

#### ASSISTANTS

ปัทมา,สุกฤษฎา,ธีรพงศ์

#### ATTENDENT

PATIENT IN: 11:34:00

OPERATION TIME : 11:36:00 - 11:43:00 ( 7 Minutes )

WITHDRAWAL TIME : 11:37:00 - 11:43:00 ( 6 Minutes )

INSERTION TIME : 11:36:00 - 11:37:00 ( 1 Minutes )

PLACE :

ENDOSCOPE USED :

BRIEF HISTORY :

INDICATION : Fit Positive

ANESTHESIA : IV sedation

ประทีป

MEDICATION : N/A

PRE-DIAGNOSTIC : Fittest positive

Boston Bowel Prep Score : -

BOWEL PREPARATION : Good

TECHNIQUE : None

FINDINGS:

|                      |                    |
|----------------------|--------------------|
| Anal canal:          | Normal             |
| Rectum:              | Normal             |
| Sigmoid Colon:       | Normal             |
| Descending Colon:    | sessile polyp 4 mm |
| Splenic flexure:     | Normal             |
| Transverse Colon:    | Normal             |
| Hepatic flexure:     | Normal             |
| Ascending Colon:     | Normal             |
| Appendiceal Orifice: | Normal             |
| Cecum:               | Normal             |
| Terminal ileum:      | N/A                |

POST-DIAGNOSTIC

K635 Colonic polyp

PROCEDURE

4523 Colonoscopy

4542 Polypectomy

COMPLICATION : None Complication

ESTIMATED BLOOD LOSS : N/A

BLOOD TRANSFUSION : N/A

PLAN : N/A



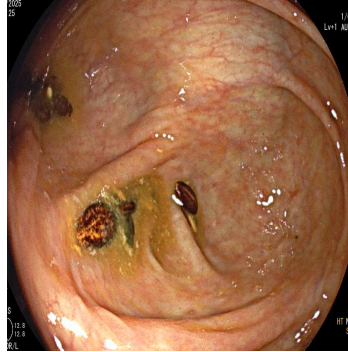

[1]Cecum



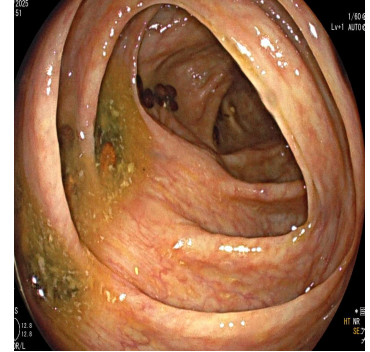

[2]Ascending Colon



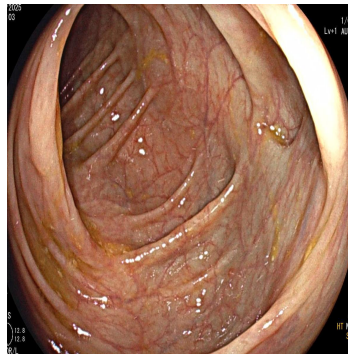

[3]Hepatic flexure



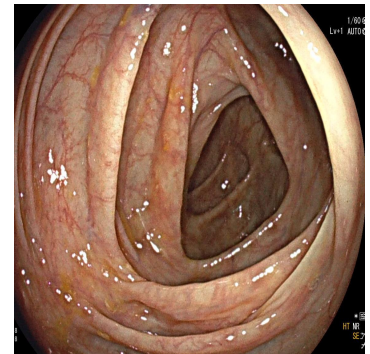

[4]Transverse Colon



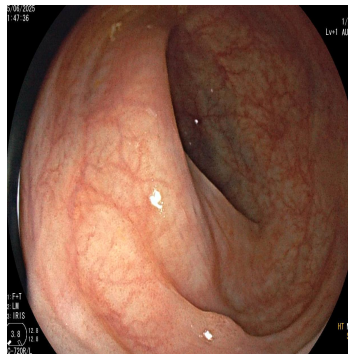

[5]Splenic flexure



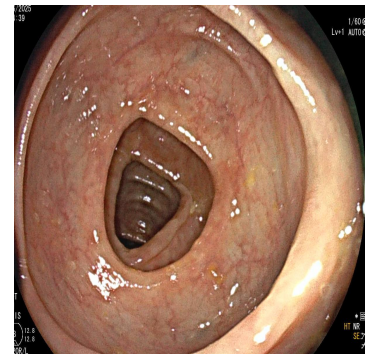

[6]Descending Colon



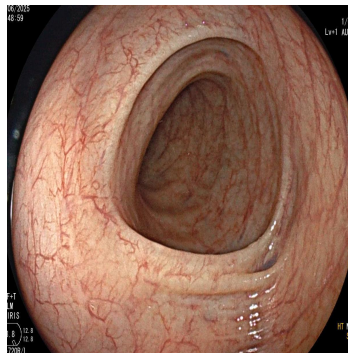

[7]Sigmoid Colon



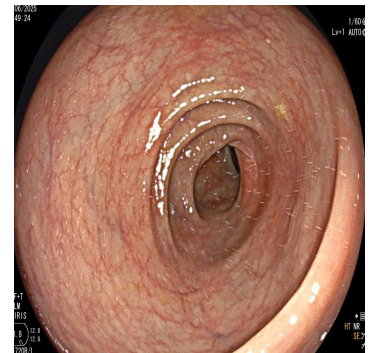

[8]Rectum

Signature \_\_\_\_\_ นพ.บัญชา ปัทธารัตน์

Reported by EndoCAPTURE