



โรงพยาบาลบางตลาด

87 หมู่ที่ 20 ถนน ศรีจันทร์ ตำบล บางตลาด อำเภอยางตลาด กาฬสินธุ์ 46120

HN : 6417908

Name : นางทองม้วน ทิโสตา

Gender : หญิง

Age : 64 ปี

Operation Date : 15-06-2568 (11:50:00)

โครงการคัดกรองมะเร็งลำไส้ (Colonoscopy Screening)

Screening Report (Colonoscopy)

ENDOSCOPIST

นพ.บัญชา ปัทธารัตน์

ASSISTANTS

ปัทมา, สมคิด, สุทธิดา

ATTENDENT

PATIENT IN: 11:49:

OPERATION TIME : 11:50:00 - 11:58:00 (8 Minutes)

WITHDRAWAL TIME : 11:52:00 - 11:58:00 (6 Minutes)

INSERTION TIME : 11:50:00 - 11:52:00 (2 Minutes)

PLACE :

ENDOSCOPE USED :

BRIEF HISTORY :

INDICATION : Fit Positive

ANESTHESIA : IV sedation

ประวัติ

MEDICATION : N/A

PRE-DIAGNOSTIC : Fittest positive

Boston Bowel Prep Score : -

BOWEL PREPARATION : Good

TECHNIQUE : None

FINDINGS:

Anal canal: Normal
Rectum: Normal
Sigmoid Colon: sessile polyp 6 mm at 20 cm from AV

Descending Colon: Normal

Splenic flexure: Normal

Transverse Colon: Normal

Hepatic flexure: Normal

Ascending Colon: Normal

Appendiceal Orifice: Normal

Cecum: Normal

Terminal ileum: N/A

POST-DIAGNOSTIC

K635 Colonic polyp

Diverticulosis/Diverticulum

PROCEDURE

4523 Colonoscopy

4542 Polypectomy

COMPLICATION : None Complication

ESTIMATED BLOOD LOSS : N/A

BLOOD TRANSFUSION : N/A

PLAN : N/A



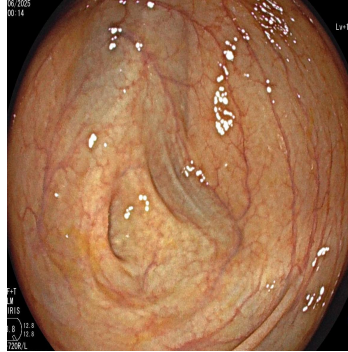

[1]Cecum



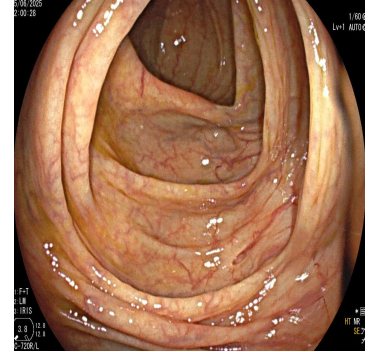

[2]Ascending Colon



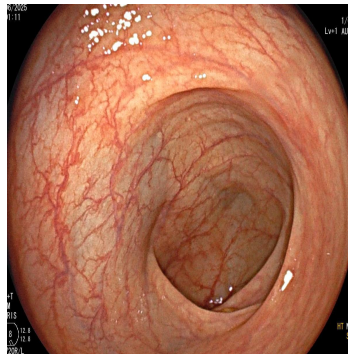

[3]Hepatic flexure



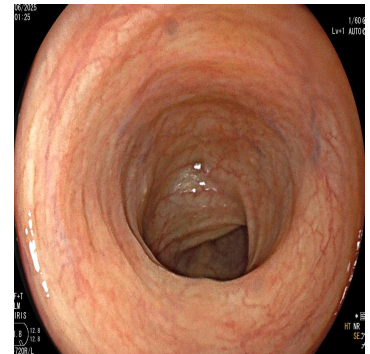

[4]Transverse Colon



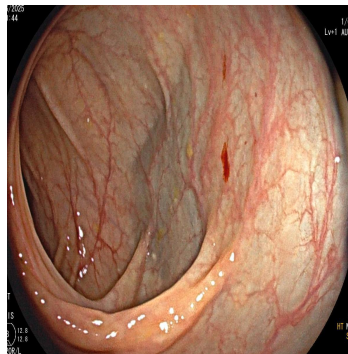

[5]Splenic flexure



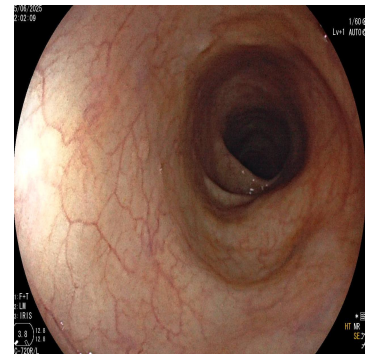

[6]Descending Colon



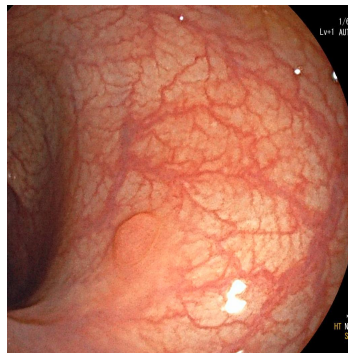

[7]Sigmoid Colon



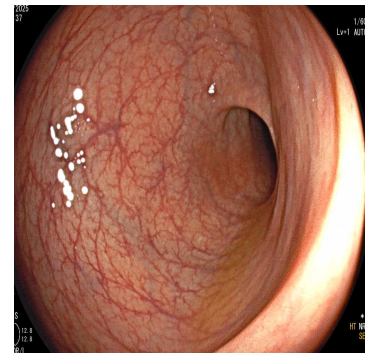

[8]Rectum

Signature

25 28

นพ.บัญชา ปัทธารัตน์

Reported by EndoCAPTURE