



โรงพยาบาลยางตลาด

87 หมู่ที่ 20 ถนน ศรีจันทร์ ตำบล ยางตลาด อำเภอยางตลาด กาฬสินธุ์ 46120

HN : 6417960

Name : นางโสฬส ศรีหนองโคตร

Gender : หญิง

Age : 59 ปี

Operation Date : 17-06-2568 (09:59:00)

## โครงการคัดกรองมะเร็งลำไส้ (Colonoscopy Screening)

### Screening Report (Colonoscopy)

#### ENDOSCOPIST

นพ.บัญชา ปัทถารัตน์

#### ASSISTANTS

ปัทมา สุทธิธา

#### ATTENDENT

PATIENT IN: 09:57:00

OPERATION TIME : 09:59:00 - 10:05:00 ( 6 Minutes )

WITHDRAWAL TIME : 10:02:00 - 10:05:00 ( 3 Minutes )

INSERTION TIME : 09:59:00 - 10:02:00 ( 3 Minutes )

PLACE :

ENDOSCOPE USED :

BRIEF HISTORY :

INDICATION : Fit Positive

ANESTHESIA : IV sedation

ศุภลักษณะ

MEDICATION : N/A

Boston Bowel Prep Score : -

BOWEL PREPARATION : Good

TECHNIQUE : None

FINDINGS:

|                      |                     |
|----------------------|---------------------|
| Anal canal:          | external hemorrhoid |
| Rectum:              | Normal              |
| Sigmoid Colon:       | Normal              |
| Descending Colon:    | Normal              |
| Splenic flexure:     | Normal              |
| Transverse Colon:    | Normal              |
| Hepatic flexure:     | Normal              |
| Ascending Colon:     | diverticulosis      |
| Appendiceal Orifice: | Normal              |
| Cecum:               | diverticulosis      |
| Terminal ileum:      | N/A                 |

#### POST-DIAGNOSTIC

Diverticulosis/Diverticulum

I841 External hemorrhoids without complication

#### PROCEDURE

4523 Colonoscopy

COMPLICATION : None Complication

ESTIMATED BLOOD LOSS : N/A

BLOOD TRANSFUSION : N/A

PLAN : N/A



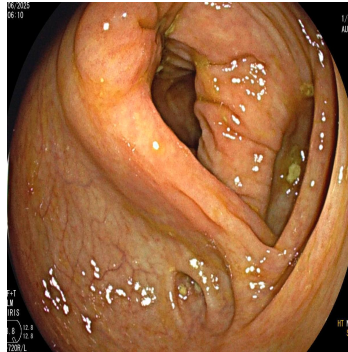

[1]Cecum



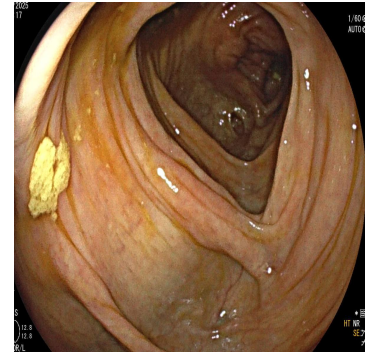

[2]Ascending Colon



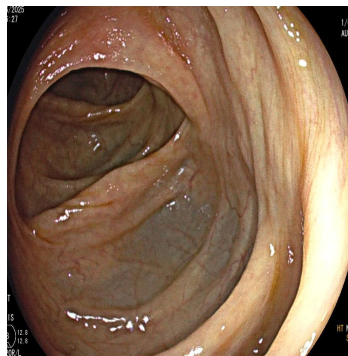

[3]Hepatic flexure



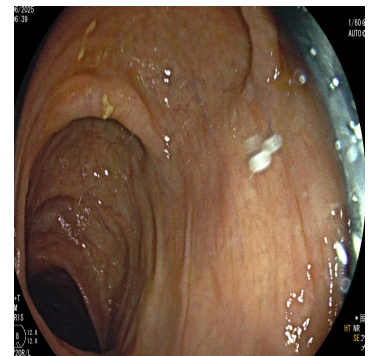

[4]Transverse Colon



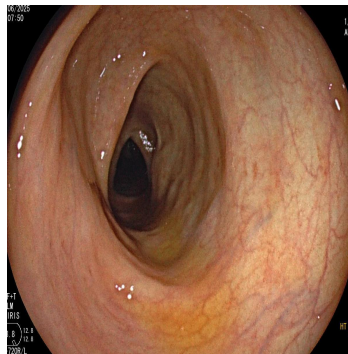

[5]Descending Colon



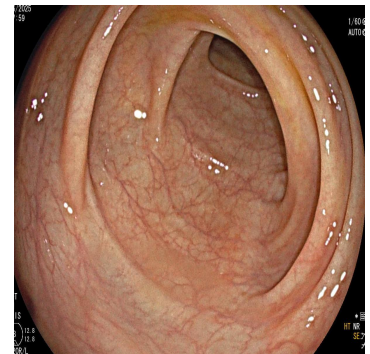

[6]Sigmoid Colon



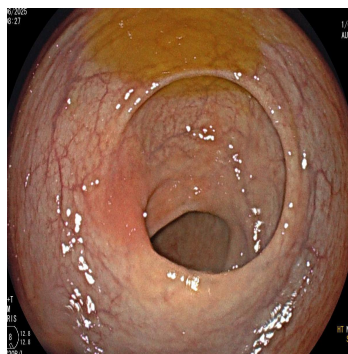

[7]Rectum



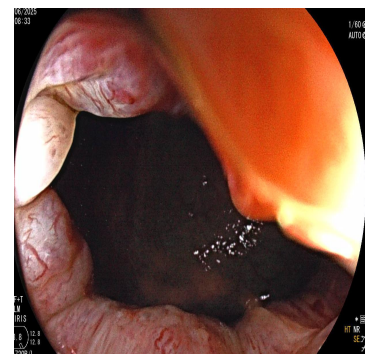

[8]Anal canal

Signature

25 มิ.

นพ.บัญชา ปัทถารัตน์

Reported by EndoCAPTURE