



โรงพยาบาลสุราษฎร์ธานี

168 ม.3 ต.ด่านซ้าย อ.ด่านซ้าย จ.เลย
42120

HN : 6704413

Name : นายคำตัน ไชยสุต
Age : 01-01-1951 (74 ปี)

AN :

Gender: Male
Location : WARD : ศัลยกรรม

โครงการคัดกรองมะเร็งลำไส้
(Colonoscopy Screening)

Operation Date : 23-05-2568 10:45:00
Treatment Coverage :

Screening Report (Colonoscopy)

ENDOSCOPIST

นพ.บัญชา ปัทธรัตน์

ASSISTANTS

วิภากรณ, นวรัตน์ ,ธีรพงศ์

ATTENDENT

PATIENT IN: 10:36:00

OPERATION TIME : 10:45:00 - 10:56:00 (11 Minutes)

WITHDRAWAL TIME : 10:48: - 10:56:00 (8 Minutes)

INSERTION TIME : 10:45:00 - 10:48:00 (3 Minutes)

PLACE :

ENDOSCOPE USED :

BRIEF HISTORY :

INDICATION : Bowel Habit Change

ANESTHESIA : IV sedation

ประทีป

MEDICATION : Propofol
Fentanyl

BOWEL PREPARATION : Excellent

TECHNIQUE : None

FINDINGS:

Anal canal:

Normal

Rectum:

sessile polyp 4 mm at
upper rectum about 15
cm from AV

Sigmoid Colon:

Normal

Descending Colon:

Normal

Splenic flexure:

Normal

Transverse Colon:

Normal

Hepatic flexure:

Normal

Ascending Colon:

Normal

Appendiceal Orifice:

Normal

Cecum:

Normal

Terminal ileum:

N/A

POST-DIAGNOSTIC

K621 Rectal polyp

Diverticulosis/Diverticulum

PROCEDURE

4523 Colonoscopy

4542 Polypectomy

SPECIMEN : rectal polyp Bottle

COMPLICATION : None Complication

ESTIMATED BLOOD LOSS : N/A

BLOOD TRANSFUSION : N/A

PLAN : N/A



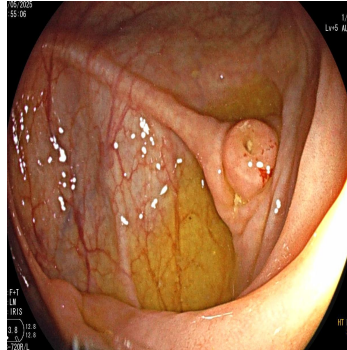

[1]Cecum



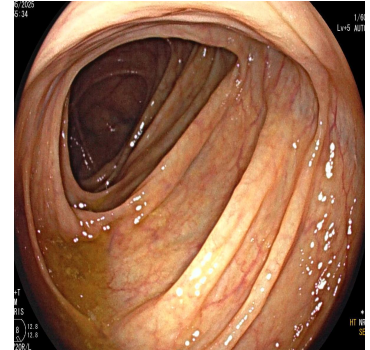

[2]Ascending Colon



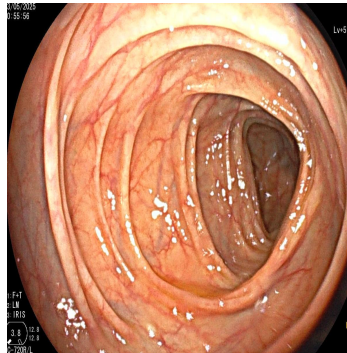

[3]Transverse Colon



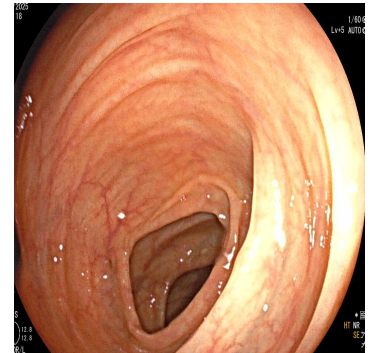

[4]Descending Colon



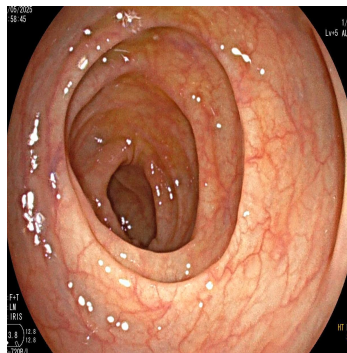

[5]Sigmoid Colon



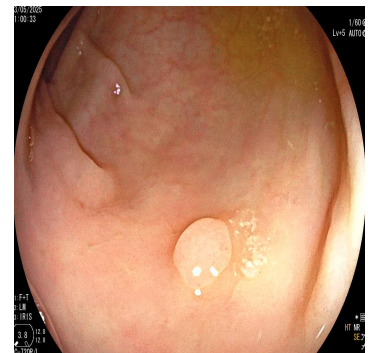

[6]Rectum



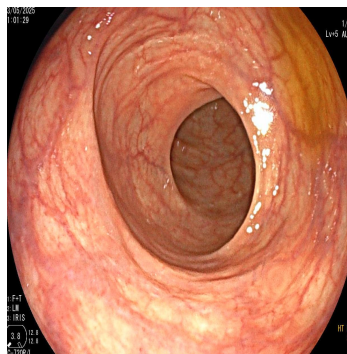

[7]Rectum

Signature

25 25

นพ.บัญชา ปัทธรัตน์

Reported by EndoCAPTURE