



โครงการคัดกรองมะเร็งลำไส้ (Colonoscopy Screening)  
Screening Report (Colonoscopy)

ENDOSCOPIST

นพ.บัญชา ปัทถารัตน์

ASSISTANTS

ปัทมา,สุภริดา,สมคิด

ATTENDENT

PATIENT IN: 10:28:  
OPERATION TIME : -  
WITHDRAWAL TIME :  
INSERTION TIME :  
PLACE :  
ENDOSCOPE USED :  
BRIEF HISTORY :  
INDICATION : Fit Positive  
ANESTHESIA : IV sedation  
ประทีป  
MEDICATION : N/A  
PRE-DIAGNOSTIC : Fittest positive  
Boston Bowel Prep Score : -  
BOWEL PREPARATION : None  
TECHNIQUE : None  
FINDINGS:

Anal canal: Normal  
Rectum: ulcerative lesion  
Sigmoid Colon: Normal  
Descending Colon: Normal  
Splenic flexure: Normal  
Transverse Colon: Normal  
Hepatic flexure: Normal  
Ascending Colon: Normal  
Appendiceal Orifice: Normal  
Cecum: Normal  
Terminal ileum: N/A

POST-DIAGNOSTIC

K626 Rectal ulcer

PROCEDURE

4523 Colonoscopy

4525 Biopsy

COMPLICATION : None Complication

ESTIMATED BLOOD LOSS : N/A

BLOOD TRANSFUSION : N/A

PLAN : N/A

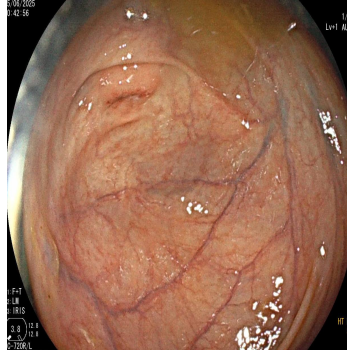

[1]Cecum

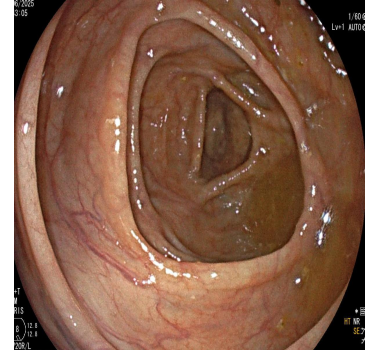

[2]Ascending Colon

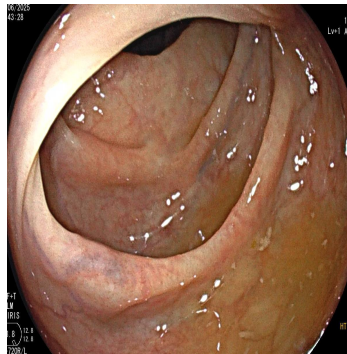

[3]Hepatic flexure

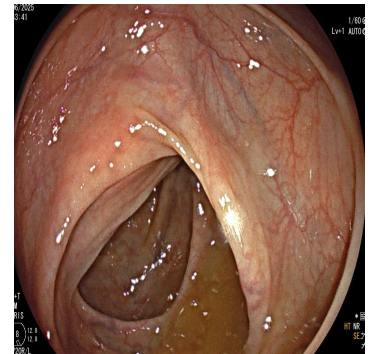

[4]Transverse Colon

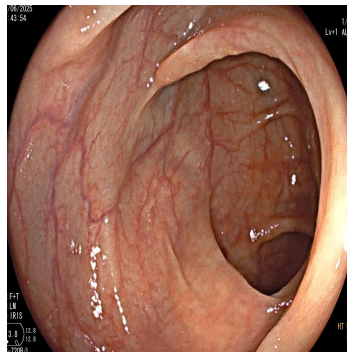

[5]Splenic flexure

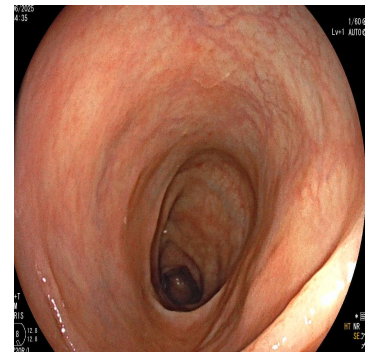

[6]Descending Colon

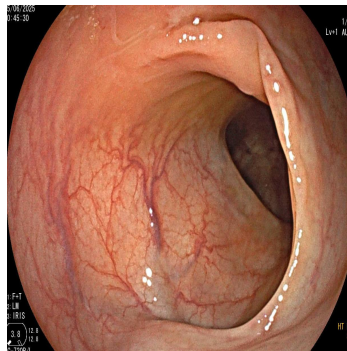

[7]Sigmoid Colon

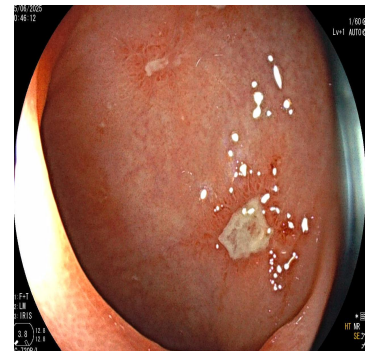

[8]Rectum

Signature \_\_\_\_\_ นพ.บัญชา ปัทถารัตน์

Reported by EndoCAPTURE