



โรงพยาบาลยางตลาด

87 หมู่ที่ 20 ถนน ศรีจันทร์ ตำบล ยางตลาด อำเภอยางตลาด กาฬสินธุ์ 46120

HN : 6801888

Name : นางรัตนา บุรี

Gender : หญิง

Age : 57 ปี

Operation Date : 15-06-3111 (12:18:)

โครงการคัดกรองมะเร็งลำไส้ (Colonoscopy Screening)

Screening Report (Colonoscopy)

ENDOSCOPIST

นพ.บัญชา ปัทถารัตน์

ASSISTANTS

ปัทมา,สุกฤษฎา,ธีรพงษ์

ATTENDENT

PATIENT IN: 12:15:00

OPERATION TIME : 12:18:00 - 12:27:00 (9 Minutes)

WITHDRAWAL TIME : 12:23:00 - 12:27:00 (4 Minutes)

INSERTION TIME : 12:18:00 - 12:23:00 (5 Minutes)

PLACE :

ENDOSCOPE USED :

BRIEF HISTORY :

INDICATION : Fit Positive

ANESTHESIA : IV sedation

ประทีป

MEDICATION : N/A

PRE-DIAGNOSTIC : Fittest positive

Boston Bowel Prep Score : -

BOWEL PREPARATION : Good

TECHNIQUE : None

FINDINGS:

Anal canal:	external hemorrhoid
Rectum:	Normal
Sigmoid Colon:	Normal
Descending Colon:	Normal
Splenic flexure:	Normal
Transverse Colon:	Normal
Hepatic flexure:	Normal
Ascending Colon:	Normal
Appendiceal Orifice:	Normal
Cecum:	Normal
Terminal ileum:	N/A

POST-DIAGNOSTIC

I841 External hemorrhoids without complication

PROCEDURE

4523 Colonoscopy

COMPLICATION : None Complication

ESTIMATED BLOOD LOSS : N/A

BLOOD TRANSFUSION : N/A

PLAN : N/A



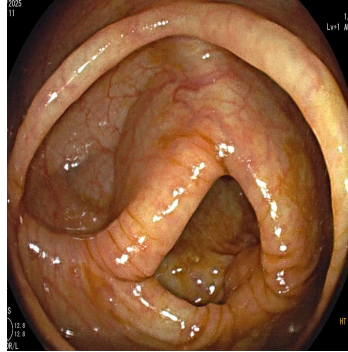

[1]Cecum



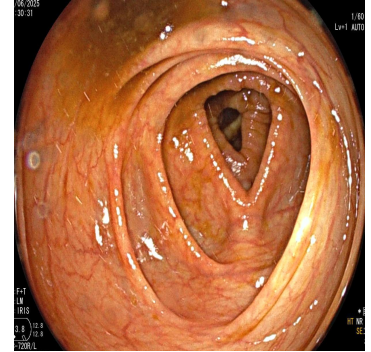

[2]Ascending Colon



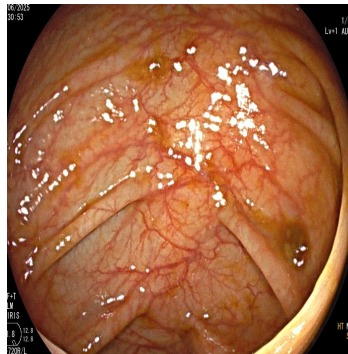

[3]Hepatic flexure



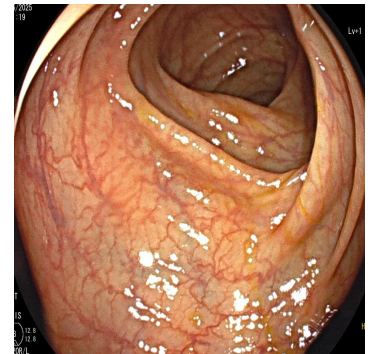

[4]Splenic flexure



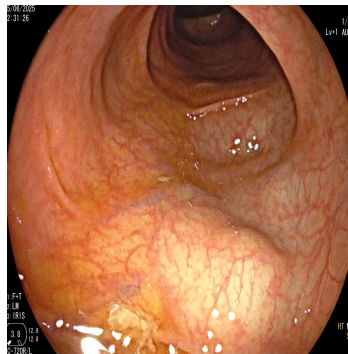

[5]Descending Colon



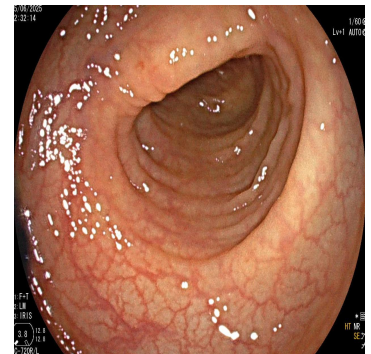

[6]Sigmoid Colon



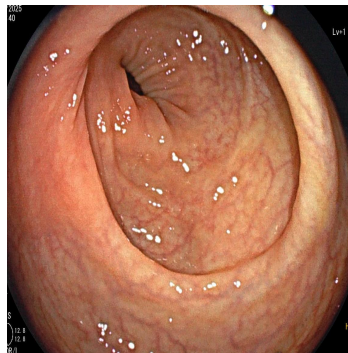

[7]Rectum



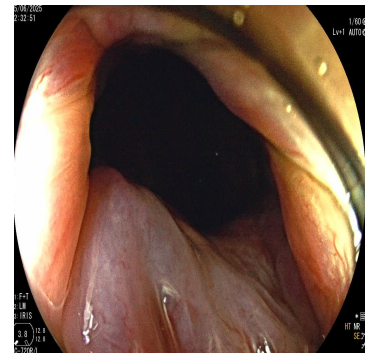

[8]Anal canal

Signature

25 มิ.

นพ.บัญชา ปัทถารัตน์

Reported by EndoCAPTURE