



โรงพยาบาลยางตลาด

87 หมู่ที่ 20 ถนน ศรีจันทร์ ตำบล ยางตลาด อำเภอยางตลาด กาฬสินธุ์ 46120

HN : 6801895

Name : นายบุญธรรม โนนแดง

Gender : ชาย

Age : 65 ปี

Operation Date : 15-06-3111 (13:38:00)

โครงการคัดกรองมะเร็งลำไส้ (Colonoscopy Screening)

Screening Report (Colonoscopy)

ENDOSCOPIST

นพ.บัญชา ปัทธารัตน์

ASSISTANTS

ปัทมา,สุกฤษฎา,ธีรพงศ์

ATTENDENT

PATIENT IN: 13:35:00

OPERATION TIME : 13:38:00 - 13:45:00 (7 Minutes)

WITHDRAWAL TIME : 13:42: - 13:45:00 (3 Minutes)

INSERTION TIME : 13:38:00 - 13:42:00 (4 Minutes)

PLACE :

ENDOSCOPE USED :

BRIEF HISTORY :

INDICATION : Fit Positive

ANESTHESIA : IV sedation

เจ็บก๊อพย์

MEDICATION : N/A

PRE-DIAGNOSTIC : Fittest positive

Boston Bowel Prep Score : -

BOWEL PREPARATION : Good

TECHNIQUE : None

FINDINGS:

Anal canal:	Normal
Rectum:	Normal
Sigmoid Colon:	diverticulosis
Descending Colon:	diverticulosis
Splenic flexure:	Normal
Transverse Colon:	diverticulosis
Hepatic flexure:	Normal
Ascending Colon:	diverticulosis
Appendiceal Orifice:	Normal
Cecum:	Normal
Terminal ileum:	N/A

POST-DIAGNOSTIC

Diverticulosis/Diverticulum

PROCEDURE

4523 Colonoscopy

COMPLICATION : None Complication

ESTIMATED BLOOD LOSS : N/A

BLOOD TRANSFUSION : N/A

PLAN : N/A



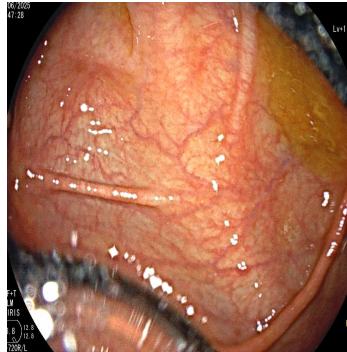

[1]Cecum



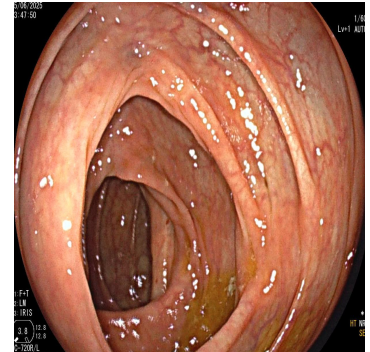

[2]Ascending Colon



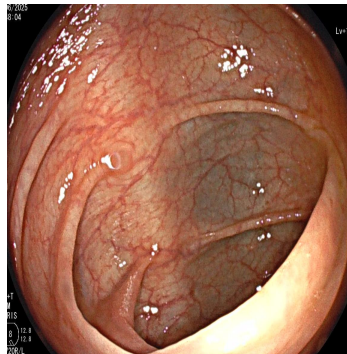

[3]Hepatic flexure



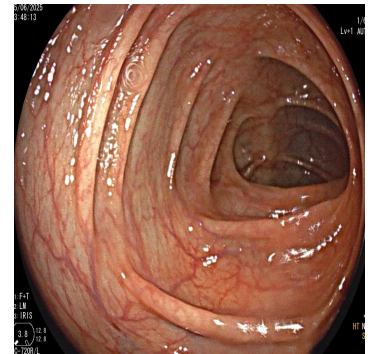

[4]Transverse Colon



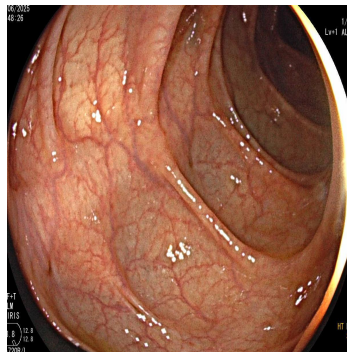

[5]Splenic flexure



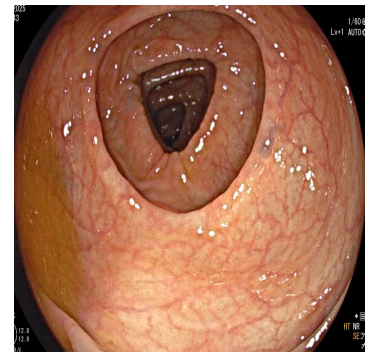

[6]Descending Colon



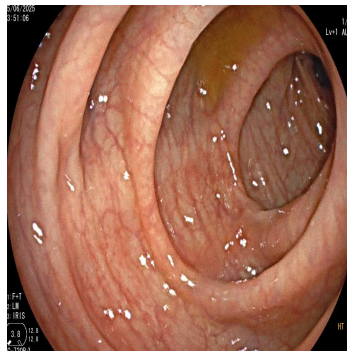

[7]Sigmoid Colon



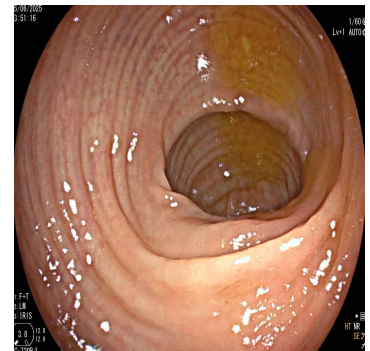

[8]Rectum

Signature _____ นพ.บัญชา ปัทธารัตน์

Reported by EndoCAPTURE