



โรงพยาบาลยางตลาด

87 หมู่ที่ 20 ถนน ศรีจันทร์ ตำบล ยางตลาด อำเภอยางตลาด กาฬสินธุ์ 46120

HN : 6801903

Name : นางพิพวย บุษดี

Gender : หญิง

Age : 60 ปี

Operation Date : 15-06-3111 (14:50:00)

โครงการคัดกรองมะเร็งลำไส้ (Colonoscopy Screening)

Screening Report (Colonoscopy)

ENDOSCOPIST

นพ.บัญชา ปัทถารัตน์

ASSISTANTS

ปัทมา, สมคิด, สุทธิดา

ATTENDENT

PATIENT IN: 14:48:00

OPERATION TIME : 14:50:00 - 14:59:00 (9 Minutes)

WITHDRAWAL TIME : 14:53:00 - 14:59:00 (6 Minutes)

INSERTION TIME : 14:50:00 - 14:53:00 (3 Minutes)

PLACE :

ENDOSCOPE USED :

BRIEF HISTORY :

INDICATION : Fit Positive

ANESTHESIA : IV sedation

เจ็บเล็กน้อย

MEDICATION : N/A

PRE-DIAGNOSTIC : Fittest positive

Boston Bowel Prep Score : -

BOWEL PREPARATION : Good

TECHNIQUE : None

FINDINGS:

Anal canal:	Normal
Rectum:	Normal
Sigmoid Colon:	Normal
Descending Colon:	Normal
Splenic flexure:	Normal
Transverse Colon:	Normal
Hepatic flexure:	Normal
Ascending Colon:	pedunculate polyp 9 mm
Appendiceal Orifice:	Normal
Cecum:	Normal
Terminal ileum:	N/A

POST-DIAGNOSTIC

K635 Colonic polyp

PROCEDURE

4523 Colonoscopy

4542 Polypectomy

Hemoclip 1 pcs.

COMPLICATION : None Complication

ESTIMATED BLOOD LOSS : N/A

BLOOD TRANSFUSION : N/A

PLAN : N/A



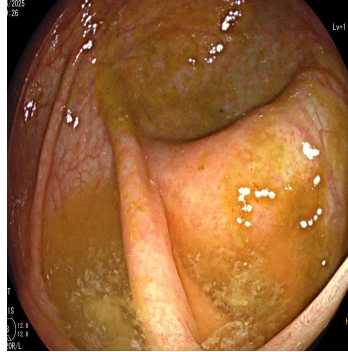

[1]Cecum



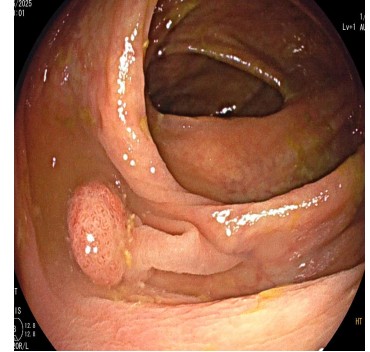

[2]Ascending Colon



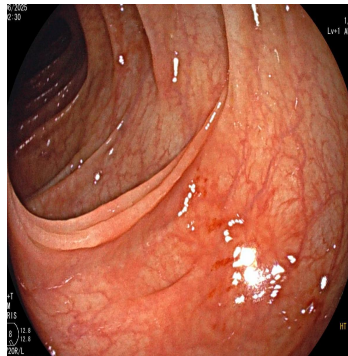

[3]Hepatic flexure



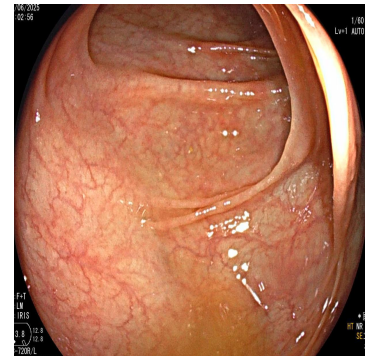

[4]Transverse Colon



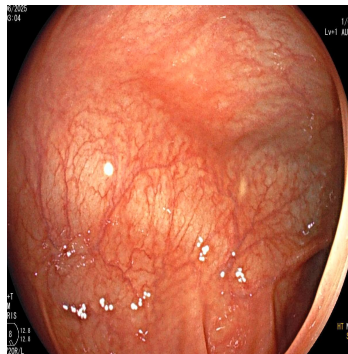

[5]Splenic flexure



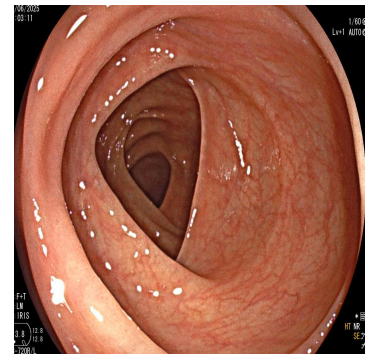

[6]Descending Colon



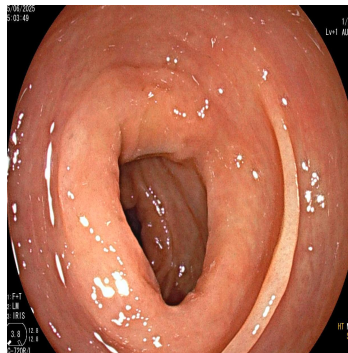

[7]Sigmoid Colon



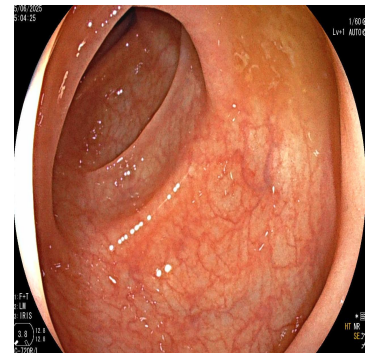

[8]Rectum

Signature _____ นพ.บัญชา ปัทถารัตน์

Reported by EndoCAPTURE