



โรงพยาบาลยางตลาด

87 หมู่ที่ 20 ถนน ศรีจันทร์ ตำบล ยางตลาด อำเภอยางตลาด กาฬสินธุ์ 46120

HN : 6801903

Name : นางพิพวย บุษดี

Gender : หญิง

Age : 60 ปี

Operation Date : 15-06-3111 (14:50:00)

## โครงการคัดกรองมะเร็งลำไส้ (Colonoscopy Screening)

### Screening Report (Colonoscopy)

#### ENDOSCOPIST

นพ.บัญชา ปัทธารัตน์

#### ASSISTANTS

ปัทมา, สมคิด, สุทธิดา

#### ATTENDENT

PATIENT IN: 14:48:00

OPERATION TIME : 14:50:00 - 14:59:00 ( 9 Minutes )

WITHDRAWAL TIME : 14:53:00 - 14:59:00 ( 6 Minutes )

INSERTION TIME : 14:50:00 - 14:53:00 ( 3 Minutes )

PLACE :

ENDOSCOPE USED :

BRIEF HISTORY :

INDICATION : Fit Positive

ANESTHESIA : IV sedation

เจ็บกึ่งพวย

MEDICATION : N/A

PRE-DIAGNOSTIC : Fittest positive

Boston Bowel Prep Score : -

BOWEL PREPARATION : Good

TECHNIQUE : None

FINDINGS:

|                      |                        |
|----------------------|------------------------|
| Anal canal:          | Normal                 |
| Rectum:              | Normal                 |
| Sigmoid Colon:       | Normal                 |
| Descending Colon:    | Normal                 |
| Splenic flexure:     | Normal                 |
| Transverse Colon:    | Normal                 |
| Hepatic flexure:     | Normal                 |
| Ascending Colon:     | pedunculate polyp 9 mm |
| Appendiceal Orifice: | Normal                 |
| Cecum:               | Normal                 |
| Terminal ileum:      | N/A                    |

POST-DIAGNOSTIC

K635 Colonic polyp

PROCEDURE

4523 Colonoscopy

4542 Polypectomy

Hemoclip 1 pcs.

COMPLICATION : None Complication

ESTIMATED BLOOD LOSS : N/A

BLOOD TRANSFUSION : N/A

PLAN : N/A



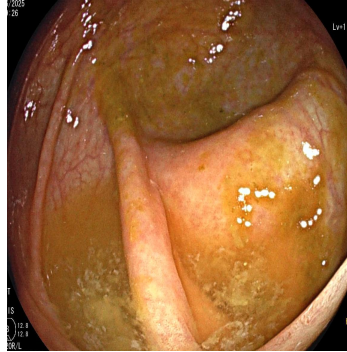

[1]Cecum



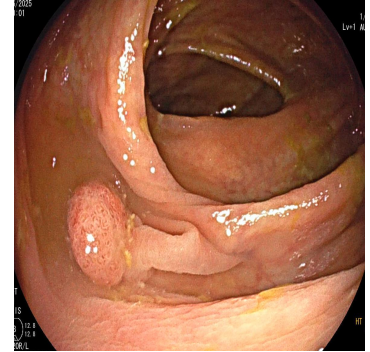

[2]Ascending Colon



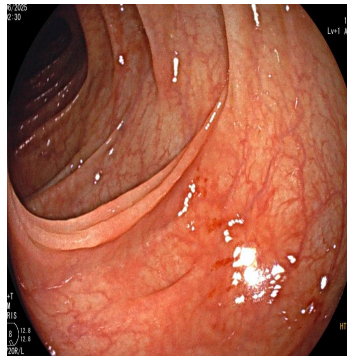

[3]Hepatic flexure



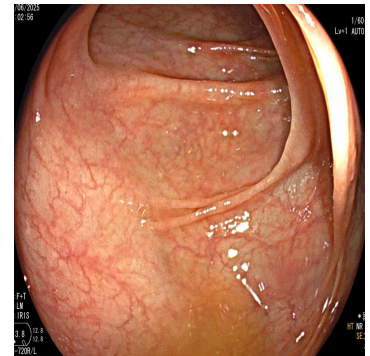

[4]Transverse Colon



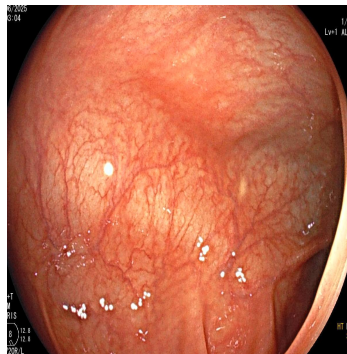

[5]Splenic flexure



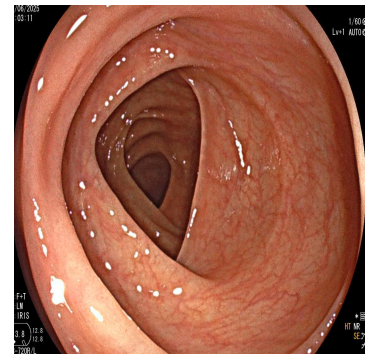

[6]Descending Colon



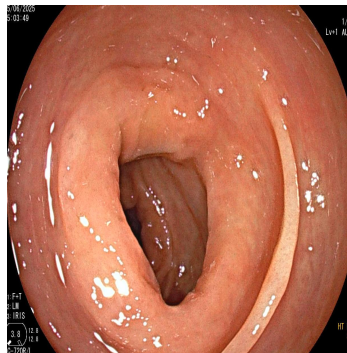

[7]Sigmoid Colon



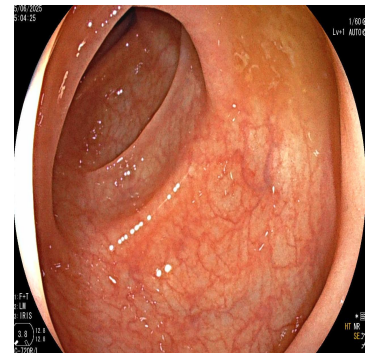

[8]Rectum

Signature

25 มิ.

นพ.บัญชา ปัทธารัตน์

Reported by EndoCAPTURE