



โรงพยาบาลยางตลาด

87 หมู่ที่ 20 ถนน ศรีจันทร์ ตำบล ยางตลาด อำเภอยางตลาด กาฬสินธุ์ 46120

HN : 6801907

Name : นายทิมณะกร สีโนเรศ

Gender : ชาย

Age : 61 ปี

Operation Date : 17-06-2568 (16:28:)

โครงการคัดกรองมะเร็งลำไส้ (Colonoscopy Screening)

Screening Report (Colonoscopy)

ENDOSCOPIST

นพ.บัญชา ปัทถารัตน์

ASSISTANTS

ธีรพงศ์ สุขานันท์

ATTENDENT

PATIENT IN: 16:20:

OPERATION TIME : 16:28:00 - 16:58:00 (30 Minutes)

WITHDRAWAL TIME : 16:38:00 - 16:58:00 (20 Minutes)

INSERTION TIME : 16:28:00 - 16:38:00 (10 Minutes)

PLACE :

ENDOSCOPE USED :

BRIEF HISTORY :

INDICATION : Fit Positive

ANESTHESIA : IV sedation

ศุภลักษณ์

MEDICATION : N/A

Boston Bowel Prep Score : -

BOWEL PREPARATION : Good

TECHNIQUE : None

FINDINGS:

Anal canal:	Normal
Rectum:	Normal
Sigmoid Colon:	Normal
Descending Colon:	Normal
Splenic flexure:	Normal
Transverse Colon:	Normal
Hepatic flexure:	Normal
Ascending Colon:	Normal
Appendiceal Orifice:	Normal
Cecum:	Normal
Terminal ileum:	N/A

POST-DIAGNOSTIC

Normal Colonoscopy

PROCEDURE

4523 Colonoscopy

COMPLICATION : None Complication

ESTIMATED BLOOD LOSS : N/A

BLOOD TRANSFUSION : N/A

PLAN : N/A



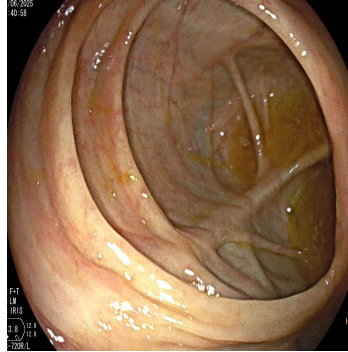

[1]Cecum



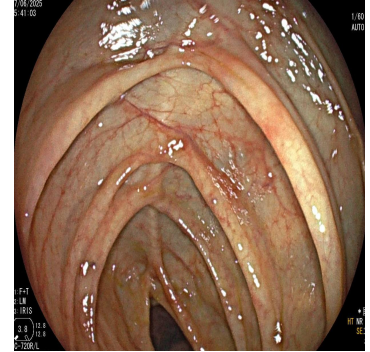

[2]Ascending Colon



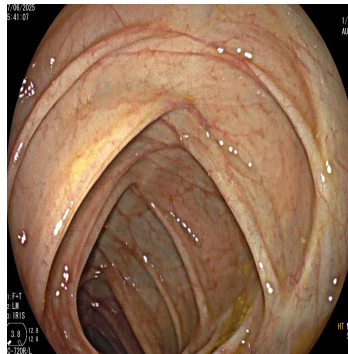

[3]Hepatic flexure



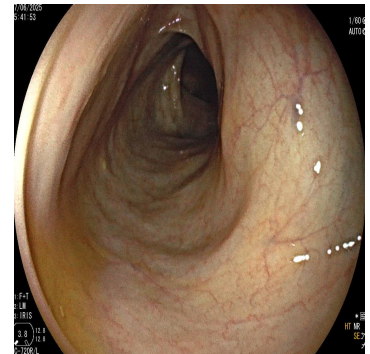

[4]Descending Colon



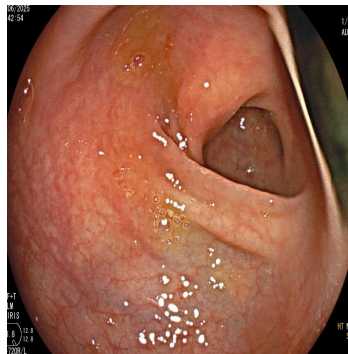

[5]Splenic flexure



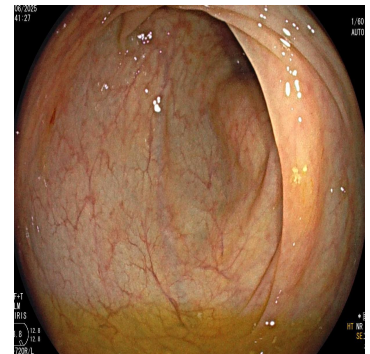

[6]Sigmoid Colon



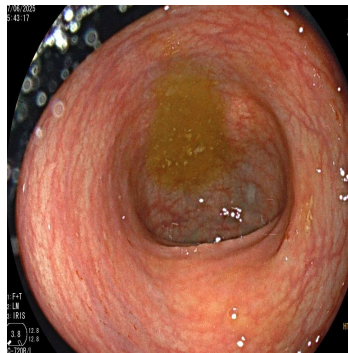

[7]Rectum



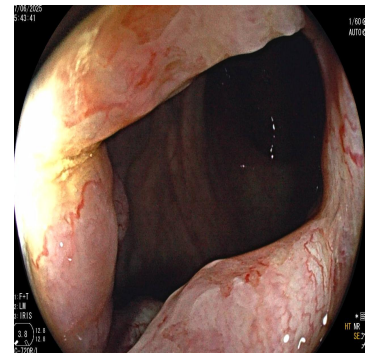

[8]Anal canal

Signature _____ นพ.บัญชา ปัทถารัตน์

Reported by EndoCAPTURE