



โรงพยาบาลยางตลาด

87 หมู่ที่ 20 ถนน ศรีจันทร์ ตำบล ยางตลาด อำเภอยางตลาด กาฬสินธุ์ 46120

HN : 6801910

Name : นางทองใบ นามโคตร

Gender : ชาย

Age : 71 ปี

Operation Date : 11-06-2568 (11:43:00)

โครงการคัดกรองมะเร็งลำไส้ (Colonoscopy Screening)

Screening Report (Colonoscopy)

ENDOSCOPIST

พว.บัญชา ปัทถารัตน์

ASSISTANTS

นวรัตน์,สุทธิดา

ATTENDENT

PATIENT IN: 11:40:00

OPERATION TIME : 11:43:00 - 12:02:00 (19 Minutes)

WITHDRAWAL TIME : 11:50:00 - 12:02:00 (12 Minutes)

INSERTION TIME : 11:43:00 - 11:50:00 (7 Minutes)

PLACE :

ENDOSCOPE USED :

BRIEF HISTORY :

INDICATION : Fit Positive

ANESTHESIA : IV sedation
เสานี้

MEDICATION : N/A

BOWEL PREPARATION : Good

TECHNIQUE : None

FINDINGS:

Anal canal:	Normal
Rectum:	Normal
Sigmoid Colon:	pedunculate polyp 9 mm
Descending Colon:	Normal
Splenic flexure:	Normal
Transverse Colon:	sessile polyp 3 mm
Hepatic flexure:	Normal
Ascending Colon:	Normal
Appendiceal Orifice:	Normal
Cecum:	Normal
Terminal ileum:	Normal

POST-DIAGNOSTIC

K635 Colonic polyp

PROCEDURE

4523 Colonoscopy

4542 Polypectomy

COMPLICATION : None Complication

ESTIMATED BLOOD LOSS : N/A

BLOOD TRANSFUSION : N/A

PLAN : N/A



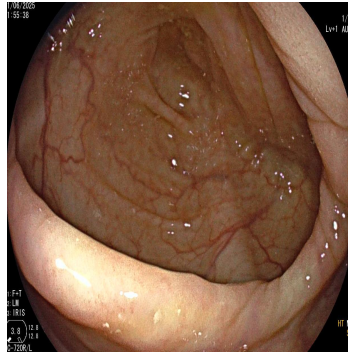

[1]Cecum



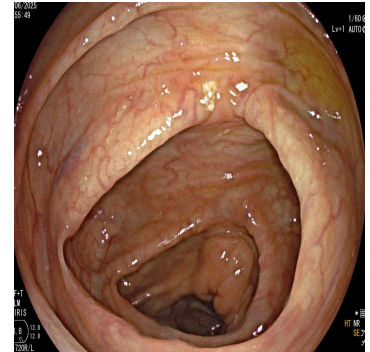

[2]Ascending Colon



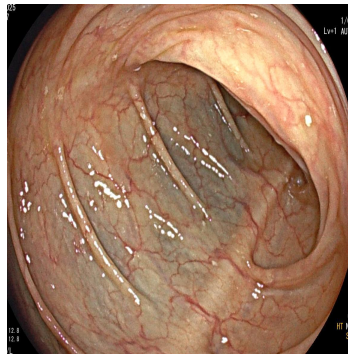

[3]Hepatic flexure



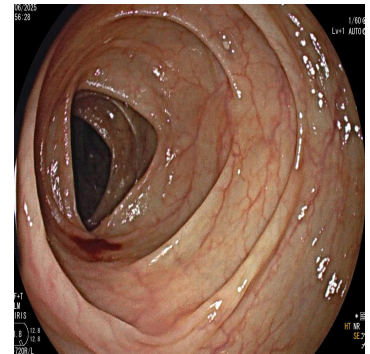

[4]Transverse Colon



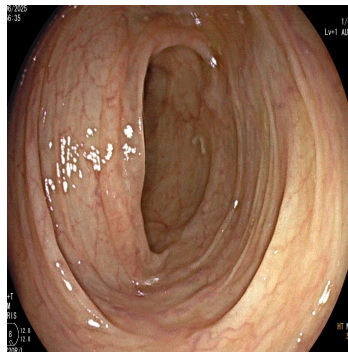

[5]Splenic flexure



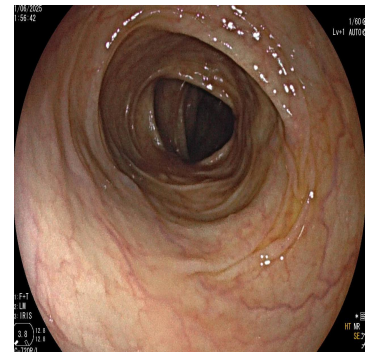

[6]Descending Colon



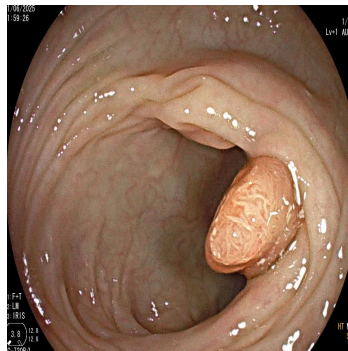

[7]Sigmoid Colon



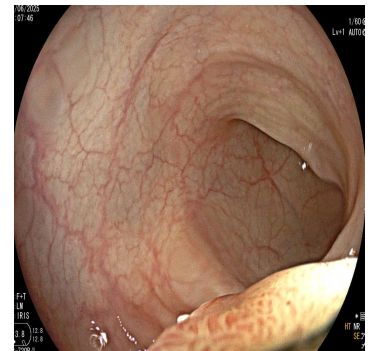

[8]Rectum

Signature

25 มิ.

พว.บัญชา ปัทถารัตน์

Reported by EndoCAPTURE