



โรงพยาบาลยางตลาด

87 หมู่ที่ 20 ถนน ศรีจันทร์ ตำบล ยางตลาด อำเภอยางตลาด กาฬสินธุ์ 46120

HN : 6801913

Name : นางหอมหวล ศรีสุพัฒน์

Gender : หญิง

Age : 63 ปี

Operation Date : 15-06-3111 (12:04:00)

โครงการคัดกรองมะเร็งลำไส้ (Colonoscopy Screening)

Screening Report (Colonoscopy)

ENDOSCOPIST

นพ.บัญชา ปัทธารัตน์

ASSISTANTS

ปัทมา, สุทธิดา, ธีรพงศ์

ATTENDENT

PATIENT IN: 12:00:00

OPERATION TIME : 12:04:00 - 12:10:00 (6 Minutes)

WITHDRAWAL TIME : 12:07:00 - 12:10:00 (3 Minutes)

INSERTION TIME : 12:04:00 - 12:07:00 (3 Minutes)

PLACE :

ENDOSCOPE USED :

BRIEF HISTORY :

INDICATION : Fit Positive

ANESTHESIA : IV sedation

ประวัติ

MEDICATION : N/A

PRE-DIAGNOSTIC : Fittest positive

Boston Bowel Prep Score : -

BOWEL PREPARATION : Good

TECHNIQUE : None

FINDINGS:

Anal canal:

Normal

Rectum:

Normal

Sigmoid Colon:

diverticulosis

Descending Colon:

diverticulosis

Splenic flexure:

Normal

Transverse Colon:

diverticulosis

Hepatic flexure:

Normal

Ascending Colon:

Normal

Appendiceal Orifice:

Normal

Cecum:

Normal

Terminal ileum:

N/A

POST-DIAGNOSTIC

Diverticulosis/Diverticulum

PROCEDURE

4523 Colonoscopy

COMPLICATION : None Complication

ESTIMATED BLOOD LOSS : N/A

BLOOD TRANSFUSION : N/A

PLAN : N/A



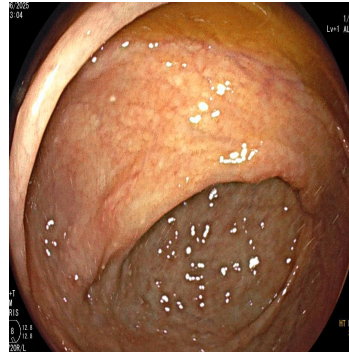

[1]Cecum



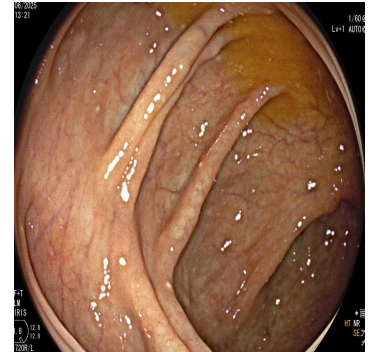

[2]Ascending Colon



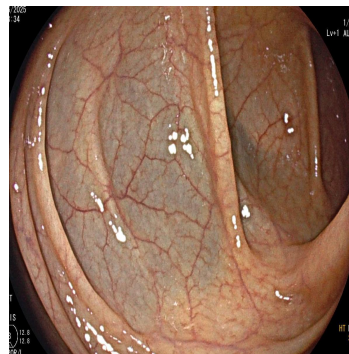

[3]Hepatic flexure



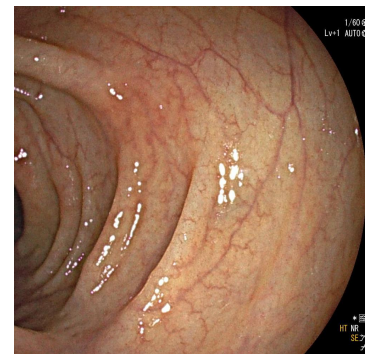

[4]Transverse Colon



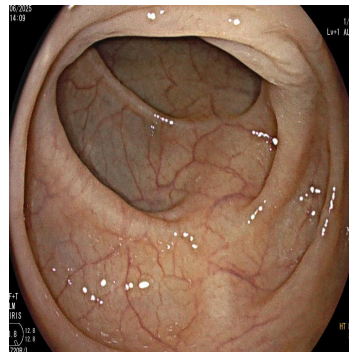

[5]Splenic flexure



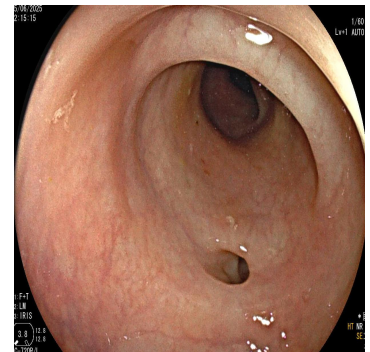

[6]Descending Colon



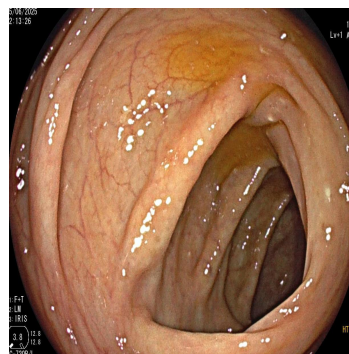

[7]Sigmoid Colon



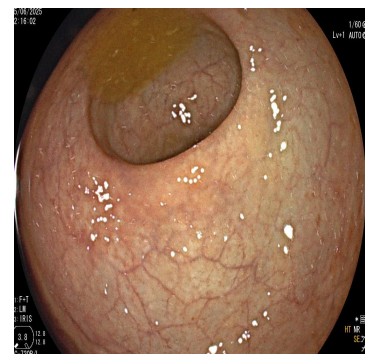

[8]Rectum

Signature _____ นพ.บัญชา ปัทธารัตน์

Reported by EndoCAPTURE