



โครงการคัดกรองมะเร็งลำไส้ (Colonoscopy Screening)

Screening Report (Colonoscopy)

ENDOSCOPIST

นพ.บัญชา ปัทธารัตน์

ASSISTANTS

ภัทมา,ธีรพงศ์,พัริดา

ATTENDENT

PATIENT IN: 11:11:00

OPERATION TIME : 11:12:10 - 11:35:00 (22 Minutes)

WITHDRAWAL TIME : 11:21:23 - 11:35: (13 Minutes)

INSERTION TIME : 11:12:10 - 11:21:23 (9 Minutes)

PLACE :

ENDOSCOPE USED :

BRIEF HISTORY :

INDICATION :

ANESTHESIA : IV sedation

MEDICATION : Propofol

PRE-DIAGNOSTIC : stool occult blood +

BOWEL PREPARATION : Good

TECHNIQUE : None

FINDINGS:

Anal canal:

Normal

Rectum:

Normal

Sigmoid Colon:

Sub pedunculate polyp 10 mm

Descending Colon:

sessile polyp 9 mm

Splenic flexure:

Normal

Transverse Colon:

Normal

Hepatic flexure:

Normal

Ascending Colon:

sessile polyp 5 mm

Appendiceal Orifice:

Normal

Cecum:

Normal

Terminal ileum:

N/A

POST-DIAGNOSTIC

K635 Colonic polyp

Diverticulosis/Diverticulum

PROCEDURE

4523 Colonoscopy

4542 Polypectomy

Hemoclip 2 pcs.

SPECIMEN : polyp colon Bottle

COMPLICATION : None Complication

ESTIMATED BLOOD LOSS : N/A

BLOOD TRANSFUSION : N/A

PLAN : N/A



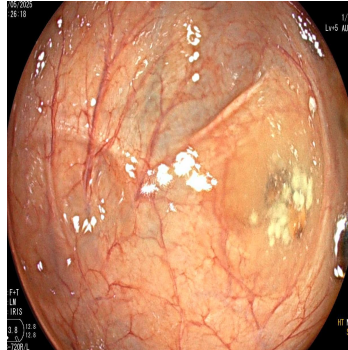

[1]Cecum



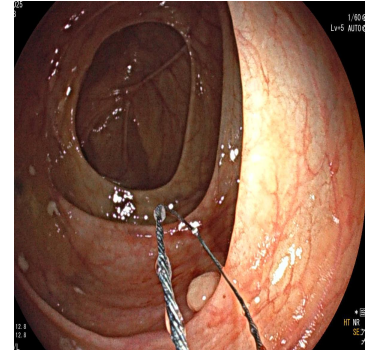

[2]Ascending Colon



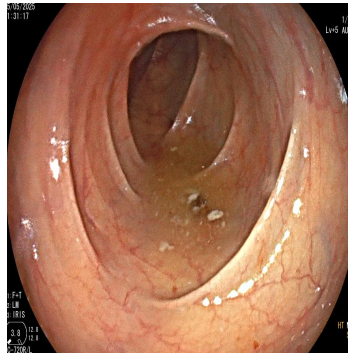

[3]Transverse Colon



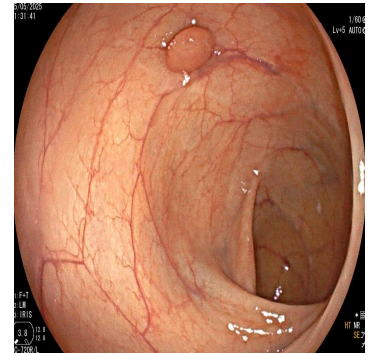

[4]Descending Colon



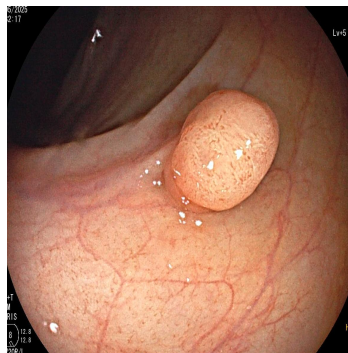

[5]Descending Colon



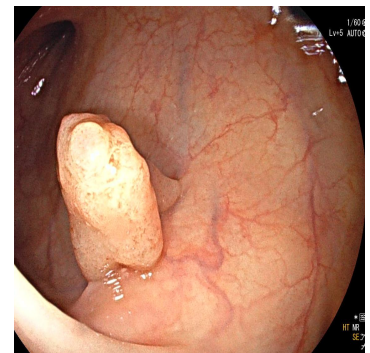

[6]Sigmoid Colon



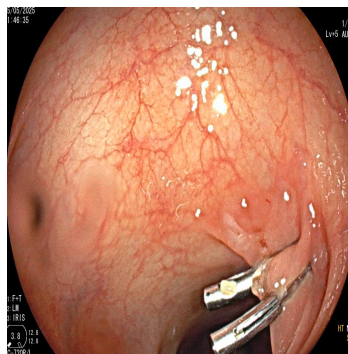

[7]Sigmoid Colon



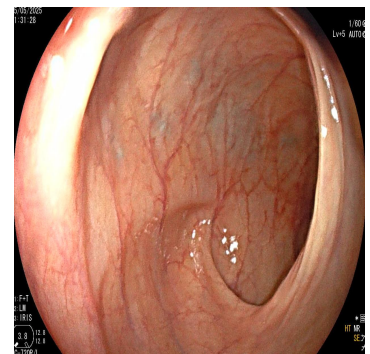

[8]Sigmoid Colon

Signature

25 มิ.

นพ.บัญชา ปัทธารัตน์

Reported by EndoCAPTURE



Medica Healthcare

989/17, แขวงนวลจันทร์ เขตบึงกุ่ม กรุงเทพมหานคร 10230

HN : 6801939

Name : นางจันทร์เพ็ญ ราชชาติ

Gender : หญิง

Age : 67 ปี

Operation Date : 25-05-2568 (11:12:10)

โครงการคัดกรองมะเร็งลำไส้ (Colonoscopy Screening)
Screening Report (Colonoscopy)



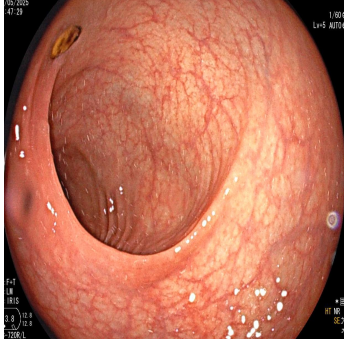

[9] Rectum

Signature

25 มี.

พ.ญ. วิชา ปัทการ์ณ

Reported by EndoCAPTURE