

โครงการคัดกรองมะเร็งลำไส้ (Colonoscopy Screening)
Screening Report (EGD)

ENDOSCOPIST

พ.ญ.บิษยา ปัทมารัตน์

ASSISTANTS

สมคิด, สุชานันท์, ปัทมา

ATTENDENT

OPERATION TIME : 17:20:00 - 17:30:00 (10 Minutes)

PLACE :

ENDOSCOPE USED :

BRIEF HISTORY : Dysphagia

INDICATION : Dysphagia

ANESTHESIA : Topical

MEDICATION : N/A

PRE-DIAGNOSTIC : Dysphagia

GASTRIC CONTENT : Clear

FINDINGS:

Oropharynx: Normal
Larynx: Normal
Esophagus: Normal
EG Junction: loose sphincter
Cardia: Normal
Fundus: Normal
Body: erythematous mucosa
Incisura: Normal
Antrum: Normal
Pylorus: Normal
Duodenal Bulb: Normal
2nd part Duo.: Normal
Duodenum: Normal
Ampulla: Normal

POST-DIAGNOSTIC

K210 GERD with esophagitis

K295 Chronic gastritis

PROCEDURE

4413 EGD

Biopsy clo test

RAPID UREASE TEST : Pending

COMPLICATION :

PLAN : N/A



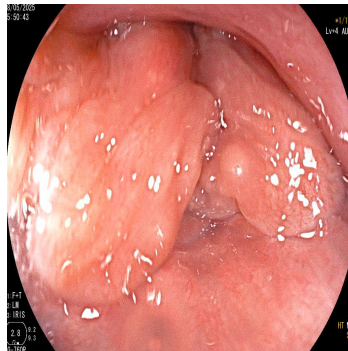

[1]Oropharynx



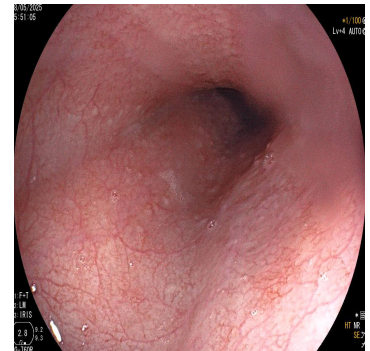

[2]Esophagus



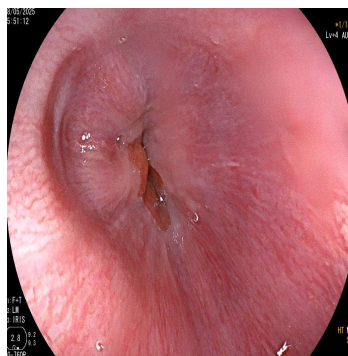

[3]EG Junction



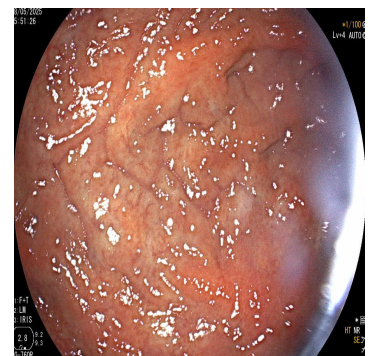

[4]Body



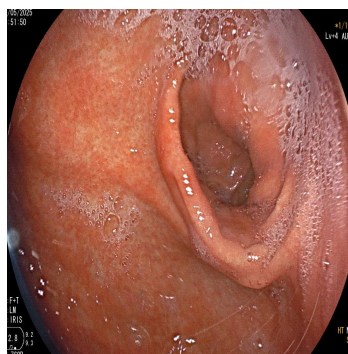

[5]Antrum



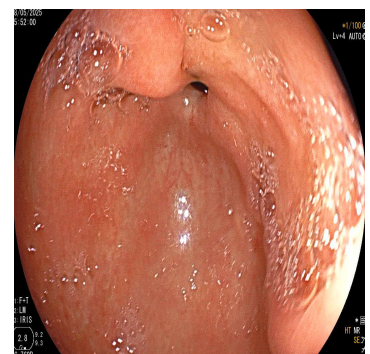

[6]Pylorus



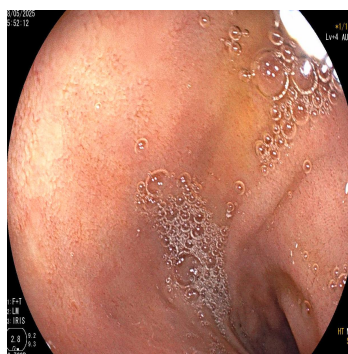

[7]Duodenal Bulb



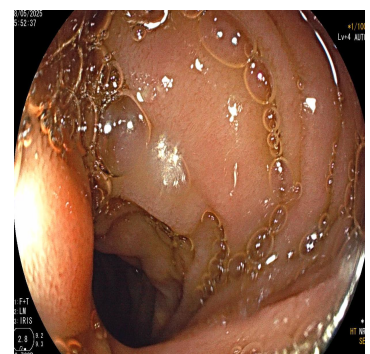

[8]2nd part Duo.

Signature

25 28

พ.ญ.บิษยา ปัทมารัตน์

Reported by EndoCAPTURE



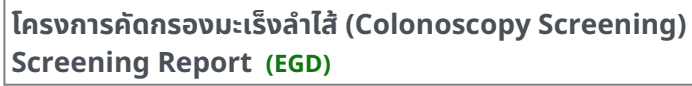

Operation Date : 28-05-2568 (17:20:00)

