



โรงพยาบาลยางตลาด

87 หมู่ที่ 20 ถนน ศรีจันทร์ ตำบล ยางตลาด อำเภอยางตลาด กาฬสินธุ์ 46120

HN : 6802096

Name : กุเกียรติ วิทยเวทย์

Gender : ชาย

Age : 62 ปี

Operation Date : 22-06-2568 (10:27:00)

โครงการคัดกรองมะเร็งลำไส้ (Colonoscopy Screening)

Screening Report (Colonoscopy)

ENDOSCOPIST

ASSISTANTS

ATTENDENT

นายแพทย์จักรกริช เลื่อนคำแสน N/A

PATIENT IN: 10:26:00

OPERATION TIME : 10:27:00 - 10:42:00 (15 Minutes)

WITHDRAWAL TIME : 10:29:00 - 10:42: (13 Minutes)

INSERTION TIME : 10:27:00 - 10:29:00 (2 Minutes)

PLACE :

ENDOSCOPE USED :

BRIEF HISTORY :

INDICATION : Fit Positive

ANESTHESIA : IV sedation

MEDICATION : N/A

Boston Bowel Prep Score : -

BOWEL PREPARATION : Good

TECHNIQUE : None

FINDINGS:

Anal canal:

Normal

Rectum:

Normal

Sigmoid Colon:

Pedunculated polyp size 20 mm, NICE II at 18 cm from AV

Descending Colon:

Normal

Splenic flexure:

Normal

Transverse Colon:

Normal

Hepatic flexure:

Normal

Ascending Colon:

Normal

Appendiceal Orifice:

Normal

Cecum:

submucosal mass 2 cm at cecum

Terminal ileum:

N/A

POST-DIAGNOSTIC

K635 Colonic polyp

Submucosal mass at cecum

PROCEDURE

4542 Polypectomy

4523 Colonoscopy

Hemoclip 3 pcs.

COMPLICATION : None Complication

ESTIMATED BLOOD LOSS : N/A

BLOOD TRANSFUSION : N/A

PLAN : N/A



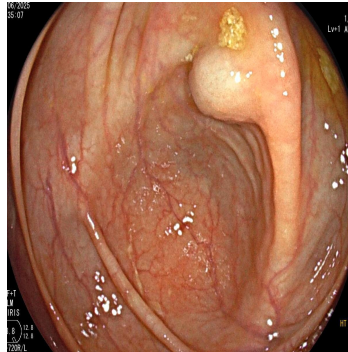

[1]Cecum



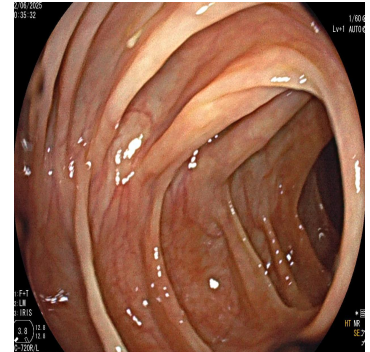

[2]Ascending Colon



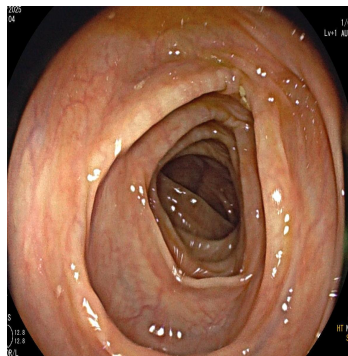

[3]Transverse Colon



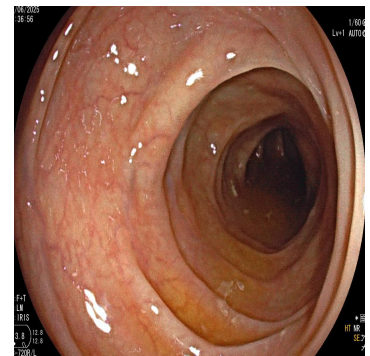

[4]Descending Colon



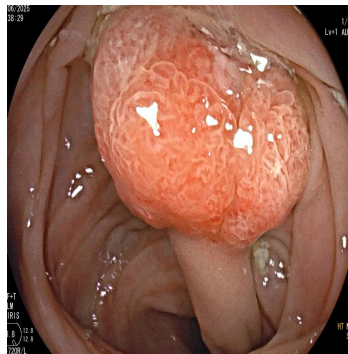

[5]Sigmoid Colon RSJ at 18 cm



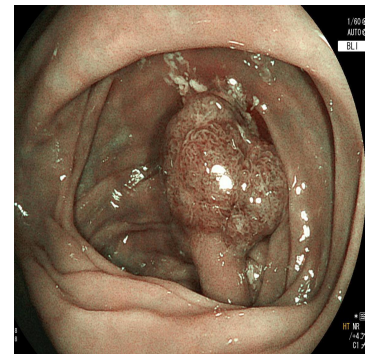

[6]Sigmoid Colon RSJ at 18 cm



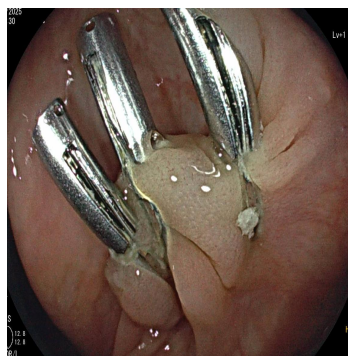

[7]Sigmoid Colon RSJ at 18 cm



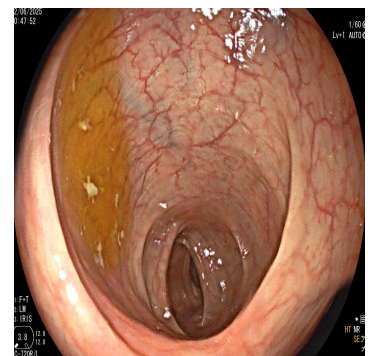

[8]Rectum

Signature _____ นายแพทย์จักรกริช เลื่อนคำแสน

Reported by EndoCAPTURE