



โรงพยาบาลยางตลาด

87 หมู่ที่ 20 ถนน ศรีจันทร์ ตำบล ยางตลาด อำเภอยางตลาด กาฬสินธุ์ 46120

HN : 6802368

Name : จุมพร ฝัวยุ

Gender : ชาย

Age : 66 ปี

Operation Date : 18-06-2568 (17:30:00)

โครงการคัดกรองมะเร็งลำไส้ (Colonoscopy Screening)

Screening Report (Colonoscopy)

ENDOSCOPIST

นพ.บัญชา ปัทธรัตน์

ASSISTANTS

ปัทมา/นวรัตน์

ATTENDENT

PATIENT IN: 17:28:00

OPERATION TIME : 17:30:00 - 17:47:00 (17 Minutes)

WITHDRAWAL TIME : 17:40:00 - 17:47:00 (7 Minutes)

INSERTION TIME : 17:30:00 - 17:40:00 (10 Minutes)

PLACE :

ENDOSCOPE USED :

BRIEF HISTORY :

INDICATION : Fit Positive

ANESTHESIA : IV sedation
ประคบ

MEDICATION : N/A

Boston Bowel Prep Score : -

BOWEL PREPARATION : Good

TECHNIQUE : None

FINDINGS:

Anal canal:

Normal

Rectum:

sessile polyp 4 mm at 15 cm from AV

Sigmoid Colon:

sessile polyp 5-6 mm at 30 cm from AV

Descending Colon:

Normal

Splenic flexure:

Normal

Transverse Colon:

Normal

Hepatic flexure:

Normal

Ascending Colon:

Normal

Appendiceal Orifice:

Normal

Cecum:

Normal

Terminal ileum:

N/A

POST-DIAGNOSTIC

K635 Colonic polyp

K621 Rectal polyp

PROCEDURE

4523 Colonoscopy

4542 Polypectomy

COMPLICATION : None Complication

ESTIMATED BLOOD LOSS : N/A

BLOOD TRANSFUSION : N/A

PLAN : N/A



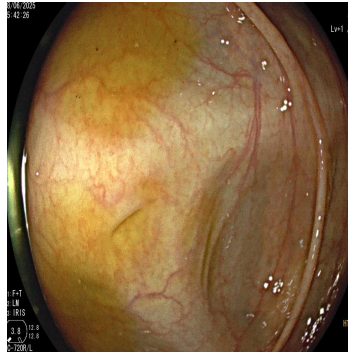

[1]Cecum



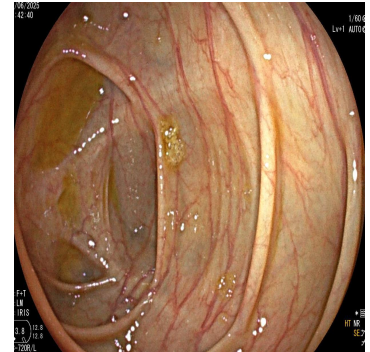

[2]Ascending Colon



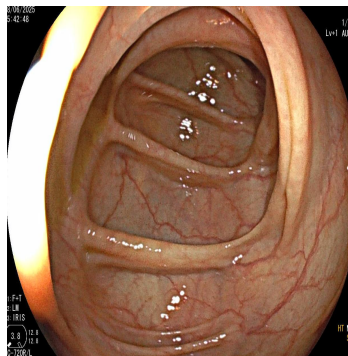

[3]Hepatic flexure



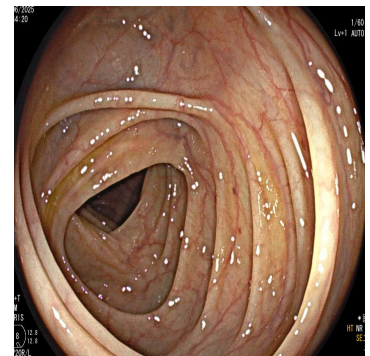

[4]Transverse Colon



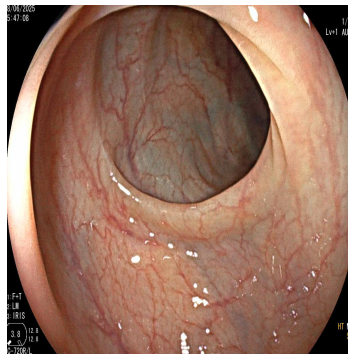

[5]Splenic flexure



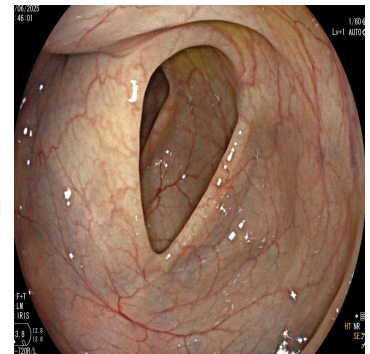

[6]Descending Colon



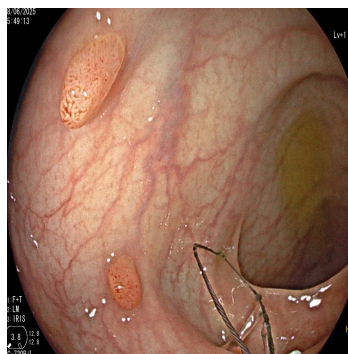

[7]Sigmoid Colon



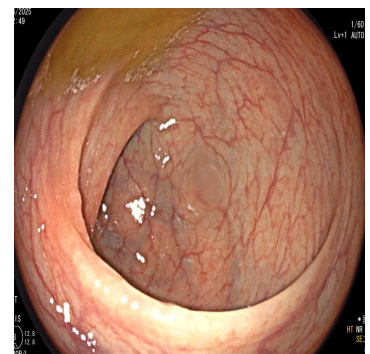

[8]Rectum

Signature

25 28

นพ.บัญชา ปัทธรัตน์

Reported by EndoCAPTURE