โรงพยาบาลตาคลี

ถ.หัสนัย บ้านตาคลีใหญ่ หมู่ 14 ตำบล ตาคลี อำเภอ ตาคลี จังหวัด นครสวรรค์ 60140

HN : 010940

Name : นางจำปา ปาเวียง

Gender : หญิง

Age : 62 ปี

Operation Date : 14-06-2568 (11:08:20)

โครงการคัดกรองมะเร็งลำไส้ (Colonoscopy Screening)

Screening Report (Colonoscopy)

ENDOSCOPIST
นพ.นที ฟักนาค

ASSISTANTS
N/A

ATTENDENT

PATIENT IN: 11:08:20
OPERATION TIME : 11:08:20 - 11:23:56 (15 Minutes)
WITHDRAWAL TIME :
INSERTION TIME :
PLACE :
ENDOSCOPE USED : medica SN 00000 [medica]
BRIEF HISTORY :
INDICATION : CRC screening
ANESTHESIA : IV sedation
MEDICATION : N/A
Boston Bowel Prep Score : D (**FAILURE**)
BOWEL PREPARATION : Poor
TECHNIQUE : None
FINDINGS:

Anal canal:	Normal
Rectum:	Normal
Sigmoid Colon:	A 1.2 cm pedunculated polyp, polypectomy was done by hot snare and hemoclip was applied for prevent bleeding
Descending Colon:	Normal
Splenic flexure:	Normal
Transverse Colon:	Normal
Hepatic flexure:	Normal
Ascending Colon:	Normal
Appendiceal Orifice:	Normal
Cecum:	Normal
Terminal ileum:	Normal

POST-DIAGNOSTIC
K635 Colonic polyp
PROCEDURE
Polypectomy with Hot snare 4523 Colonoscopy
COMPLICATION : None Complication
ESTIMATED BLOOD LOSS : N/A
BLOOD TRANSFUSION : N/A
PLAN : N/A

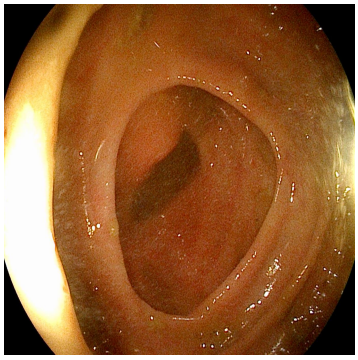
[1]

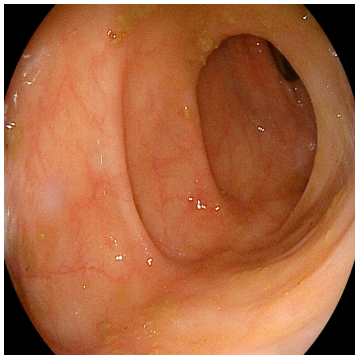
[2]

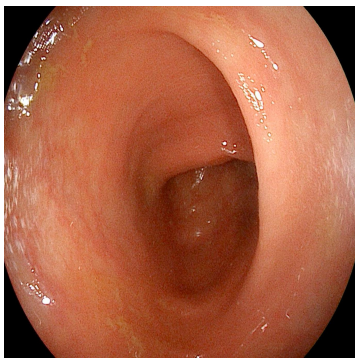
[3]

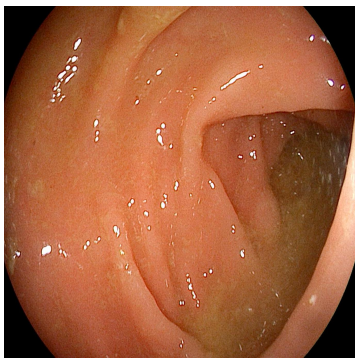
[4]

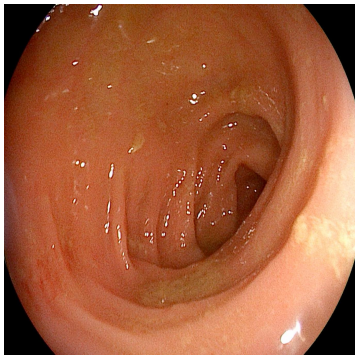
[5]

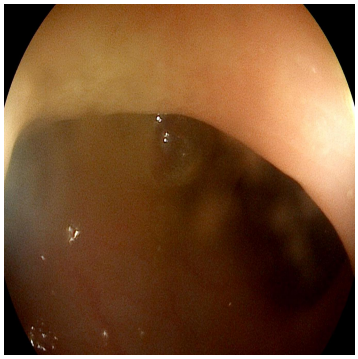
[6]

Signature นพ.นที ฟักนาค **Reported by EndoCAPTURE**