



โรงพยาบาลตาดลิ

ถ.หัตถ์นัย บ้านตาดลิใหญ่ หมู่ 14 ตำบล ตาดลิ อำเภอ ตาดลิ จังหวัด นครสวรรค์ 60140

HN : 017169

Name : นางอรุณฯ ปานพรม

Gender : หญิง

Age : 51 ปี

Operation Date : 14-06-2568 (17:34:36)

## โครงการคัดกรองมะเร็งลำไส้ (Colonoscopy Screening)

### Screening Report (Colonoscopy)

#### ENDOSCOPIST

พญ.อนรรฆวี จง

#### ASSISTANTS

N/A

#### ATTENDENT

PATIENT IN: 17:34:36

OPERATION TIME : 17:34:36 - 18:09:16 ( 34 Minutes )

WITHDRAWAL TIME :

INSERTION TIME :

PLACE :

ENDOSCOPE USED : medica SN 00000 [medica]

BRIEF HISTORY : Fit Positive

INDICATION :

ANESTHESIA : IV sedation

MEDICATION : Propofol 180 mg.

Dormicum 3 mg.  
Fentanyl 50 mcg.

PRE-DIAGNOSTIC : Fit Positive

Boston Bowel Prep Score : A (SUCCESS)

BOWEL PREPARATION : Good PEG

TECHNIQUE : CO2 Sufflation

#### FINDINGS:

Anal canal:

Normal

Rectum:

Normal

Sigmoid Colon:

Sigmoid colon polyp NICE  
I --polypectomy

Descending Colon:

Normal

Splenic flexure:

Normal

Transverse Colon:

Normal

Hepatic flexure:

Normal

Ascending Colon:

Normal

Appendiceal Orifice:

Normal

Cecum:

Normal

Terminal ileum:

Normal

#### POST-DIAGNOSTIC

K635 Colonic polyp

#### PROCEDURE

4523 Colonoscopy

4542 Polypectomy

COMPLICATION : No Immediate Complication

ESTIMATED BLOOD LOSS : N/A

BLOOD TRANSFUSION : N/A

PLAN : N/A



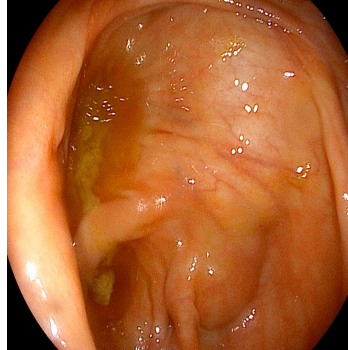

[1]Cecum



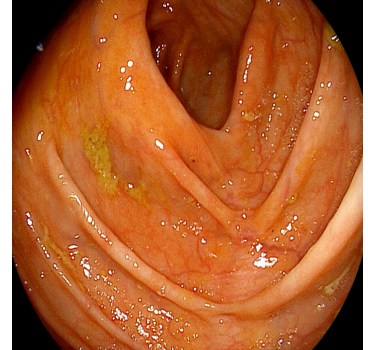

[2]Ascending Colon



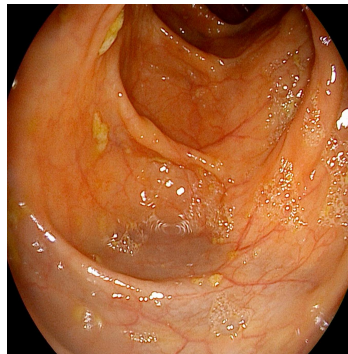

[3]Transverse Colon



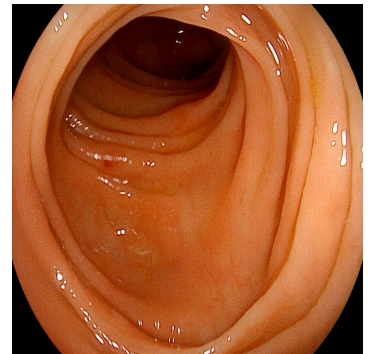

[4]Descending Colon



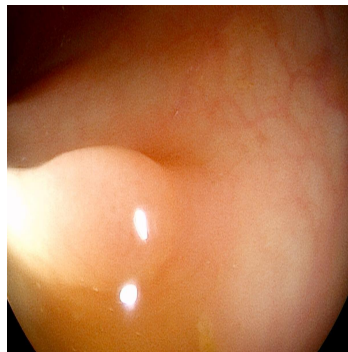

[5]Sigmoid Colon



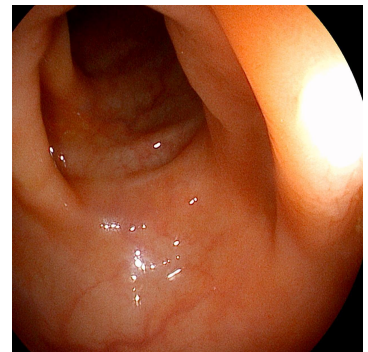

[6]Sigmoid Colon



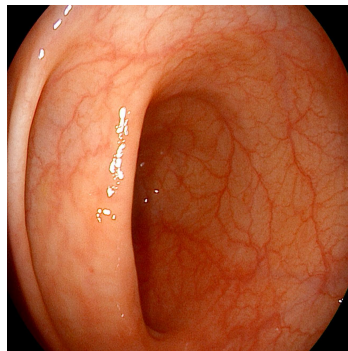

[7]Rectum



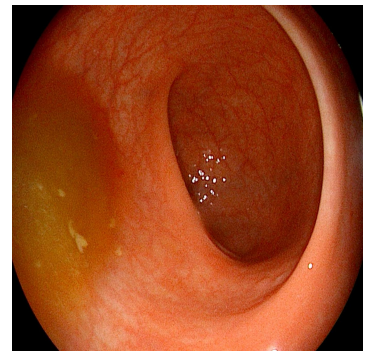

[8]Rectum

Signature

พญ.อนรรฆวี จง

Reported by EndoCAPTURE