



โรงพยาบาลตาดลิ

ถ.หัตถ์นัย บ้านตาดลิใหญ่ หมู่ 14 ตำบล ตาดลิ อำเภอ ตาดลิ จังหวัด นครสวรรค์ 60140

HN : 033202

Name : นายวิวัฒนา ท้วกลาง

Gender : ชาย

Age : 60 ปี

Operation Date : 14-06-2568 (15:24:45)

โครงการคัดกรองมะเร็งลำไส้ (Colonoscopy Screening)

Screening Report (Colonoscopy)

ENDOSCOPIST

พญ.อนรรฆวี จง

ASSISTANTS

N/A

ATTENDENT

PATIENT IN: 15:24:45

OPERATION TIME : 15:24:45 - 15:52:10 (27 Minutes)

WITHDRAWAL TIME :

INSERTION TIME :

PLACE :

ENDOSCOPE USED : medica SN 00000 [medica]

BRIEF HISTORY : Fit Positive

INDICATION : Fit Positive

ANESTHESIA : IV sedation

MEDICATION : N/A

PRE-DIAGNOSTIC : Fit Positive

Boston Bowel Prep Score : A (SUCCESS)

BOWEL PREPARATION : Good PEG

TECHNIQUE : CO2 Sufflation

FINDINGS:

Anal canal:	Normal
Rectum:	Melanosis Coli
Sigmoid Colon:	Melanosis Coli
Descending Colon:	Melanosis Coli
Splenic flexure:	Melanosis Coli
Transverse Colon:	Melanosis Coli
Hepatic flexure:	Melanosis Coli
Ascending Colon:	Melanosis Coli
Appendiceal Orifice:	Melanosis Coli
Cecum:	Melanosis Coli
Terminal ileum:	Normal

POST-DIAGNOSTIC

Normal Colonoscopy

Melanosis coli

Melanosis coli

PROCEDURE

4523 Colonoscopy

COMPLICATION : No Immediate Complication

ESTIMATED BLOOD LOSS : N/A

BLOOD TRANSFUSION : N/A

PLAN : N/A



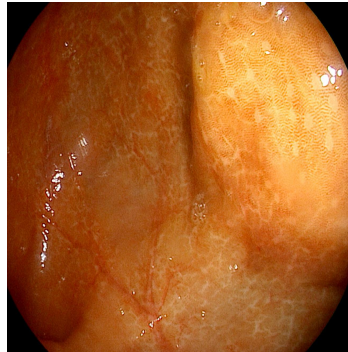

[1]Terminal ileum



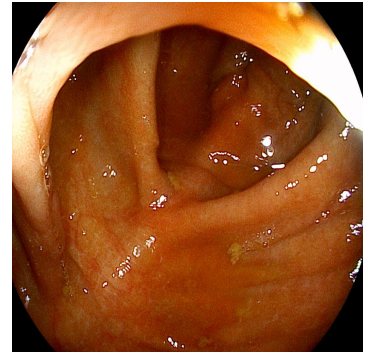

[2]Cecum



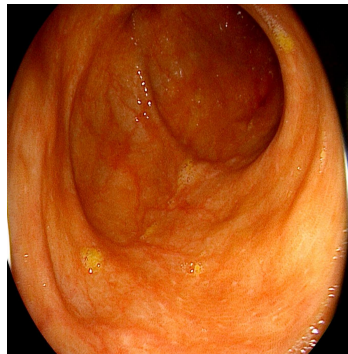

[3]Ascending Colon



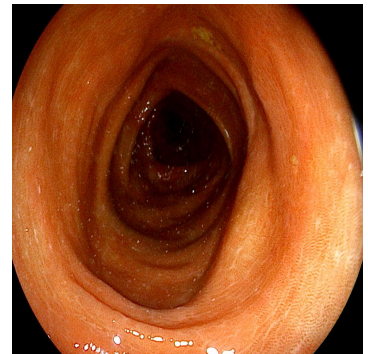

[4]Transverse Colon



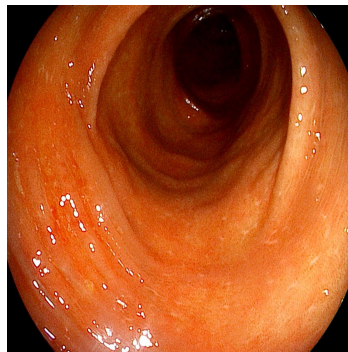

[5]Descending Colon



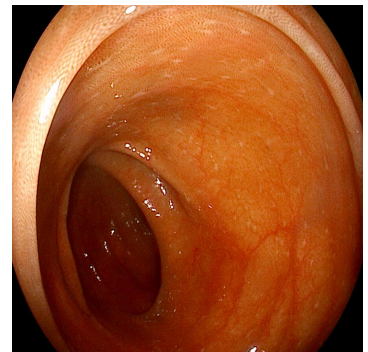

[6]Sigmoid Colon



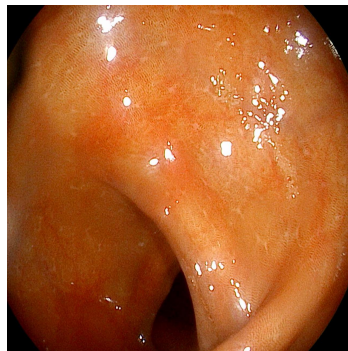

[7]Sigmoid Colon



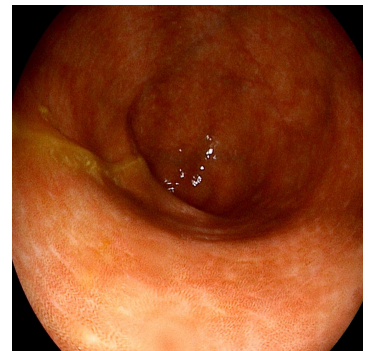

[8]Rectum

Signature _____ พญ.อนรรฆวี จง

Reported by EndoCAPTURE