



โรงพยาบาลตาคี

ถ.หัตถ์นัย บ้านตาคีใหญ่ หมู่ 14 ตำบล ตาคี อำเภอ ตาคี จังหวัด นครสวรรค์ 60140

HN : 040578

Name : น.ส.ชฎิลล วรรณทศพรชัย

Gender : หญิง

Age : 64 ปี

Operation Date : 14-06-2568 (16:44:17)

โครงการคัดกรองมะเร็งลำไส้ (Colonoscopy Screening)

Screening Report (Colonoscopy)

ENDOSCOPIST

นพ.ประทีป จันทรสิงห์

ASSISTANTS

N/A

ATTENDENT

PATIENT IN: 16:44:17

OPERATION TIME : 16:44:17 - 17:07:06 (22 Minutes)

WITHDRAWAL TIME :

INSERTION TIME :

PLACE :

ENDOSCOPE USED : medica SN 00000 [medica]

BRIEF HISTORY :

INDICATION :

ANESTHESIA : N/A

MEDICATION : Propofol 100 mg.
Dormicum 2 mg.
Fentanyl 50 mcg.

Boston Bowel Prep Score : -

BOWEL PREPARATION : None

TECHNIQUE : None

FINDINGS:

Anal canal:

Normal

Rectum:

Normal

Sigmoid Colon:

diverticulum

Descending Colon:

diverticulum

Splenic flexure:

diverticulum

Transverse Colon:

diverticulum

Hepatic flexure:

diverticulum

Ascending Colon:

diverticulum

Appendiceal Orifice:

Normal

Cecum:

Normal

Terminal ileum:

Normal

POST-DIAGNOSTIC

K573 Diverticulitis/Diverticulosis/Diverticulum
PROCEDURE

COMPLICATION : None Complication

ESTIMATED BLOOD LOSS : N/A

BLOOD TRANSFUSION : N/A

PLAN : N/A



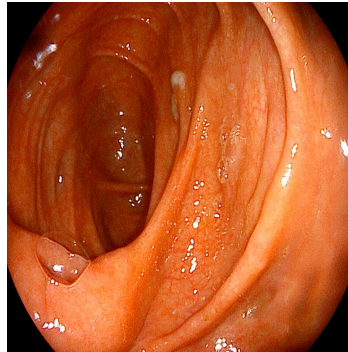

[1]



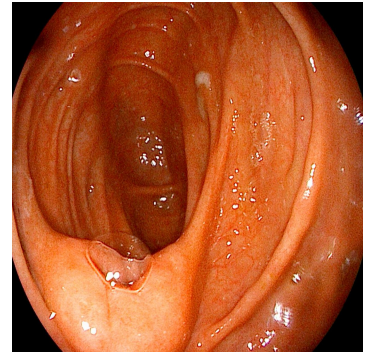

[2]



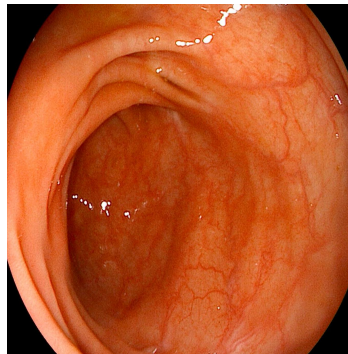

[3]



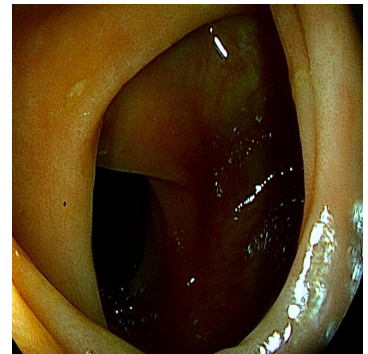

[4]



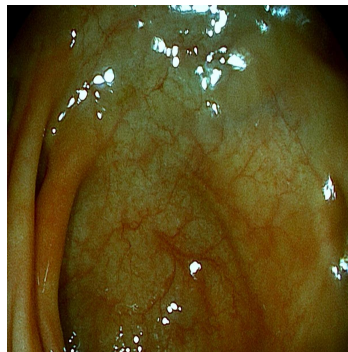

[5]



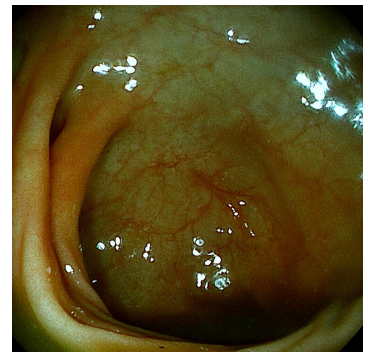

[6]



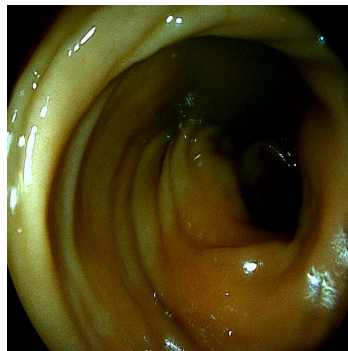

[7]



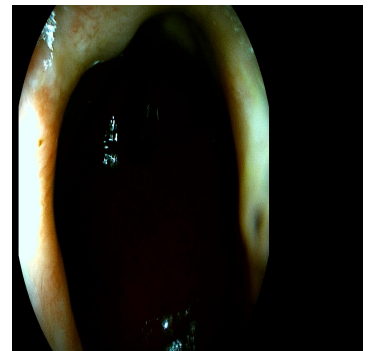

[8]

Signature

Sh Sh

นพ.ประทีป จันทรสิงห์

Reported by EndoCAPTURE