โรงพยาบาลตาคลี

ถ.หัสนัย บ้านตาคลีใหญ่ หมู่ 14 ตำบล ตาคลี อำเภอ ตาคลี จังหวัด นครสวรรค์ 60140

HN : 040578

Name : น.ส.ชฎิลธร ฉลองทศพรชัย

Gender : หญิง

Age : 64 ปี

Operation Date : 14-06-2568 (16:44:17)

โครงการคัดกรองมะเร็งลำไส้ (Colonoscopy Screening)

Screening Report (Colonoscopy)

ENDOSCOPIST
นพ.ประทีป จันทร์สิงห์

ASSISTANTS
N/A

ATTENDENT

PATIENT IN: 16:44:17
OPERATION TIME : 16:44:17 - 17:07:06 (22 Minutes)
WITHDRAWAL TIME :
INSERTION TIME :
PLACE :
ENDOSCOPE USED : medica SN 00000 [medica]
BRIEF HISTORY :
INDICATION :
ANESTHESIA : N/A
MEDICATION : Propofol 100 mg.
Dormicum 2 mg.
Fentanyl 50 mcg.
Boston Bowel Prep Score : -
BOWEL PREPARATION : None
TECHNIQUE : None
FINDINGS:

Anal canal:	Normal
Rectum:	Normal
Sigmoid Colon:	diverticulum
Descending Colon:	diverticulum
Splenic flexure:	diverticulum
Transverse Colon:	diverticulum
Hepatic flexure:	diverticulum
Ascending Colon:	diverticulum
Appendiceal Orifice:	Normal
Cecum:	Normal
Terminal ileum:	Normal

POST-DIAGNOSTIC
K573 Diverticulitis/Diverticulosis/Diverticulum
PROCEDURE
COMPLICATION : None Complication
ESTIMATED BLOOD LOSS : N/A
BLOOD TRANSFUSION : N/A
PLAN : N/A

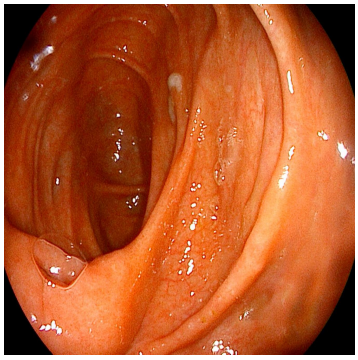
[1]

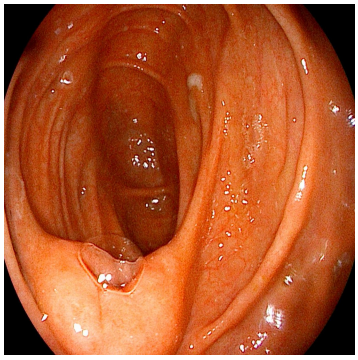
[2]

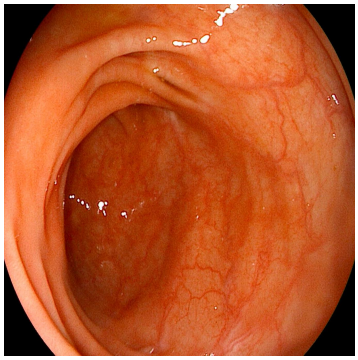
[3]

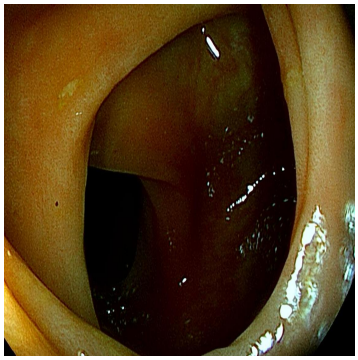
[4]

[5]

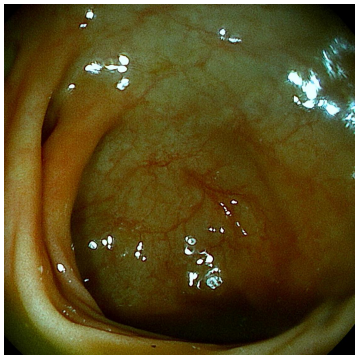
[6]

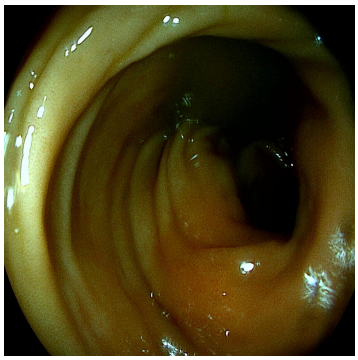
[7]

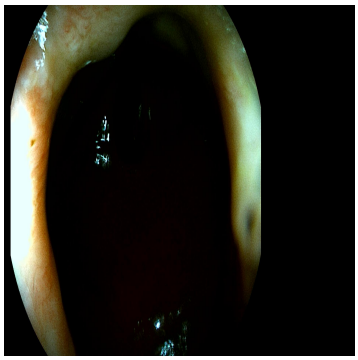
[8]

Signature นพ.ประทีป จันทร์สิงห์ **Reported by EndoCAPTURE**