



โรงพยาบาลตากลิ

ก.หสนัย บ้านตากลิใหญ่ หมู่ 14 ตำบล ตากลิ อำเภอ ตากลิ จังหวัด นครสวรรค์ 60140

HN : 044538

Name : นางบุญเหลือ อนุวาลย์

Gender : หญิง

Age : 65 ปี

Operation Date : 14-06-2568 (10:55:06)

โครงการคัดกรองมะเร็งลำไส้ (Colonoscopy Screening)

Screening Report (Colonoscopy)

ENDOSCOPIST

พญ.อิชฎาพร พานเทียน

ASSISTANTS

N/A

ATTENDENT

PATIENT IN: 10:55:06

OPERATION TIME : 10:55:06 - 11:14:18 (19 Minutes)

WITHDRAWAL TIME :

INSERTION TIME :

PLACE :

ENDOSCOPE USED : medica SN 00000 [medica]

BRIEF HISTORY : fit +

INDICATION : CRC screening

Fit Positive

ANESTHESIA : IV sedation

MEDICATION : Propofol 100 mg.

Dormicum 2 mg.

Fentanyl 50 mcg.

Pethidine

PRE-DIAGNOSTIC : fit +

Boston Bowel Prep Score : A (SUCCESS)

BOWEL PREPARATION : Good PEG

TECHNIQUE : CO2 Sufflation

FINDINGS:

Anal canal: Normal
Rectum: Normal
Sigmoid Colon: Polyp 0.5 cm > hot snare polypectomy
Descending Colon: Normal
Splenic flexure: Normal
Transverse Colon: Polyp 0.6 cm > EMR hot snare polypectomy
Hepatic flexure: Normal
Ascending Colon: Normal
Appendiceal Orifice: Normal
Cecum: Normal
Terminal ileum: Normal

POST-DIAGNOSTIC

K635 Colonic polyp

PROCEDURE

4523 Colonoscopy

4542 Polypectomy

4836 EMR

SPECIMEN : transvers polyp , sigmoid polyp
Bottle

COMPLICATION : No Immediate Complication

ESTIMATED BLOOD LOSS : N/A

BLOOD TRANSFUSION : N/A

PLAN : N/A



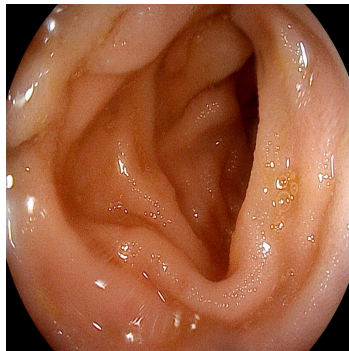

[1]Terminal ileum



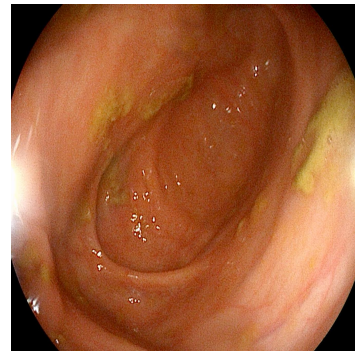

[2]Cecum



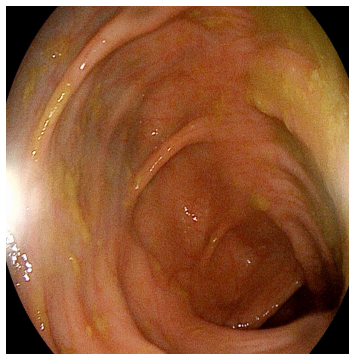

[3]Ascending Colon



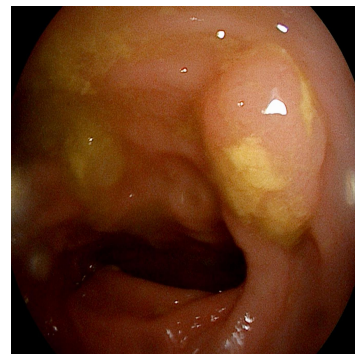

[4]Transverse Colon



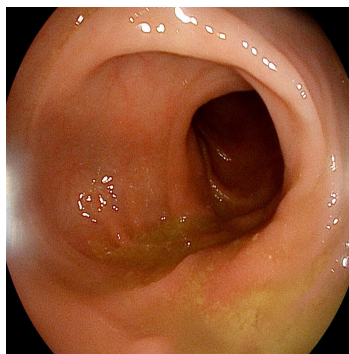

[5]Descending Colon



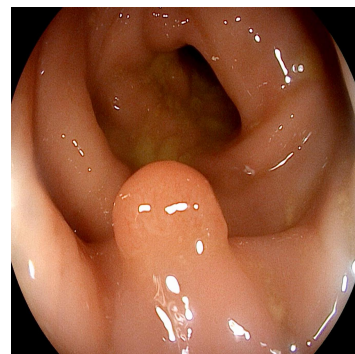

[6]Sigmoid Colon



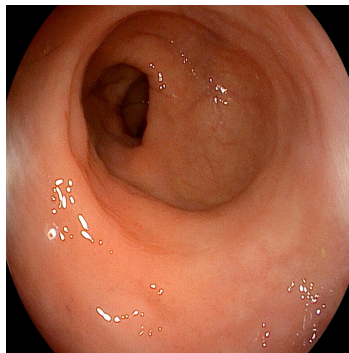

[7]Rectum



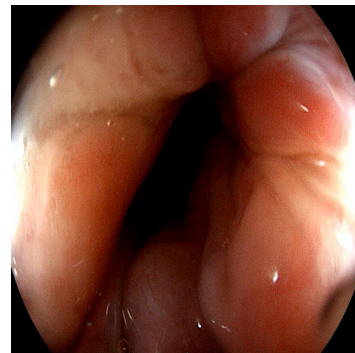

[8]Anal canal

Signature

พญ.อิชฎาพร พานเทียน

Reported by EndoCAPTURE