



โรงพยาบาลตาดลิ

ถ.หัตถ์นัย บ้านตาดลิใหญ่ หมู่ 14 ตำบล ตาดลิ อำเภอ ตาดลิ จังหวัด นครสวรรค์ 60140

HN : 094300

Name : นางราตรี ศิริจันโท

Gender : หญิง

Age : 56 ปี

Operation Date : 14-06-2568 (11:42:54)

โครงการคัดกรองมะเร็งลำไส้ (Colonoscopy Screening)
Screening Report (Colonoscopy)

ENDOSCOPIST

พญ.อิชฎาพร พานเทียน

ASSISTANTS

N/A

ATTENDENT

PATIENT IN: 11:42:54

OPERATION TIME : 11:42:54 - 11:53:05 (10 Minutes)

WITHDRAWAL TIME :

INSERTION TIME :

PLACE :

ENDOSCOPE USED : medica SN 00000 [medica]

BRIEF HISTORY : FIT test +

INDICATION : CRC screening
Fit Positive

ANESTHESIA : IV sedation

MEDICATION : N/A

PRE-DIAGNOSTIC : FIT test +

Boston Bowel Prep Score : A (SUCCESS)

BOWEL PREPARATION : Good PEG

TECHNIQUE : CO2 Sufflation

FINDINGS:

Anal canal: Normal
Rectum: Normal
Sigmoid Colon: sigmoid polyp> hot snare polypectomy
Descending Colon: Normal
Splenic flexure: Normal
Transverse Colon: Normal
Hepatic flexure: Normal
Ascending Colon: Normal
Appendiceal Orifice: Normal
Cecum: Normal
Terminal ileum: Normal

POST-DIAGNOSTIC

Normal Colonoscopy

PROCEDURE

4542 Polypectomy

4523 Colonoscopy

COMPLICATION : No Immediate Complication

ESTIMATED BLOOD LOSS : N/A

BLOOD TRANSFUSION : N/A

PLAN : N/A



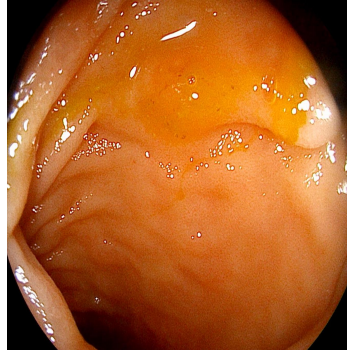

[1]Terminal ileum



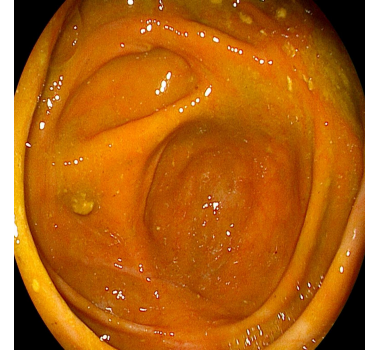

[2]Cecum



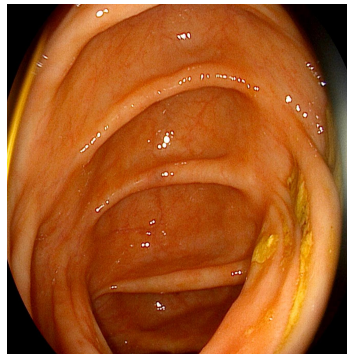

[3]Hepatic flexure



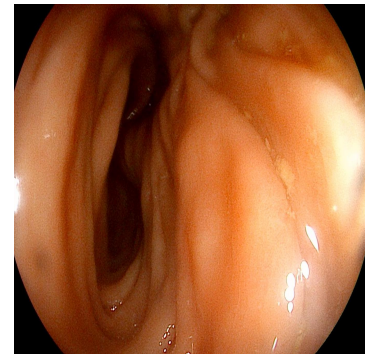

[4]Transverse Colon



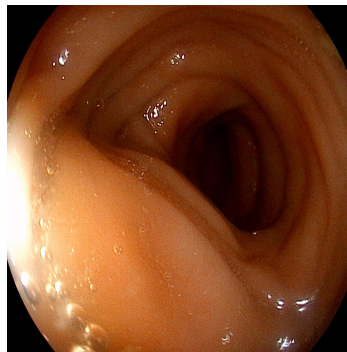

[5]Descending Colon



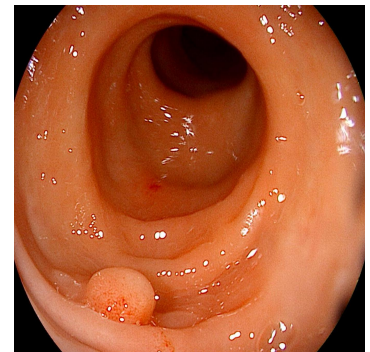

[6]Sigmoid Colon



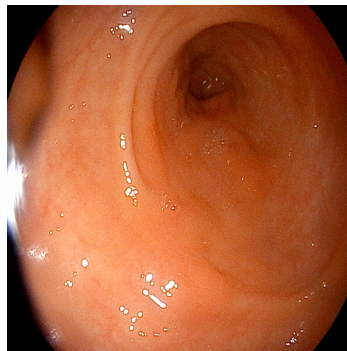

[7]Rectum



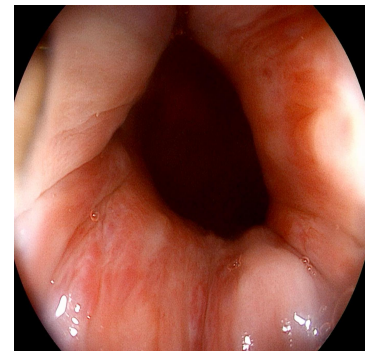

[8]Anal canal

Signature _____ พญ.อิชฎาพร พานเทียน

Reported by EndoCAPTURE