



โรงพยาบาลตาดลิ

ถ.หัตถ์นัย บ้านตาดลิใหญ่ หมู่ 14 ตำบล ตาดลิ อำเภอ ตาดลิ จังหวัด นครสวรรค์ 60140

HN : 094300

Name : นางราตรี ศิริจันโท

Gender : หญิง

Age : 56 ปี

Operation Date : 14-06-2568 (11:42:54)

## โครงการคัดกรองมะเร็งลำไส้ (Colonoscopy Screening)

### Screening Report (Colonoscopy)

#### ENDOSCOPIST

พญ.อิชฎาพร พานเทียน

#### ASSISTANTS

N/A

#### ATTENDENT

PATIENT IN: 11:42:54

OPERATION TIME : 11:42:54 - 11:53:05 ( 10 Minutes )

WITHDRAWAL TIME :

INSERTION TIME :

PLACE :

ENDOSCOPE USED : medica SN 00000 [medica]

BRIEF HISTORY : FIT test +

INDICATION : CRC screening  
Fit Positive

ANESTHESIA : IV sedation

MEDICATION : N/A

PRE-DIAGNOSTIC : FIT test +

Boston Bowel Prep Score : A (SUCCESS)

BOWEL PREPARATION : Good PEG

TECHNIQUE : CO2 Sufflation

#### FINDINGS:

Anal canal: Normal  
Rectum: Normal  
Sigmoid Colon: sigmoid polyp> hot snare polypectomy  
Descending Colon: Normal  
Splenic flexure: Normal  
Transverse Colon: Normal  
Hepatic flexure: Normal  
Ascending Colon: Normal  
Appendiceal Orifice: Normal  
Cecum: Normal  
Terminal ileum: Normal

#### POST-DIAGNOSTIC

Normal Colonoscopy

#### PROCEDURE

4542 Polypectomy

4523 Colonoscopy

SPECIMEN : sigmoid polyp Bottle

COMPLICATION : No Immediate Complication

ESTIMATED BLOOD LOSS : N/A

BLOOD TRANSFUSION : N/A

PLAN : N/A



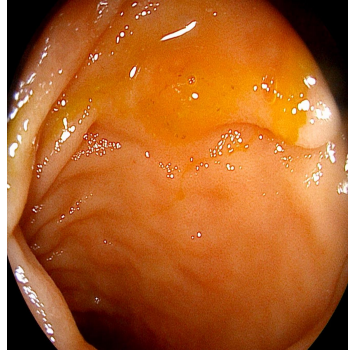

[1]Terminal ileum



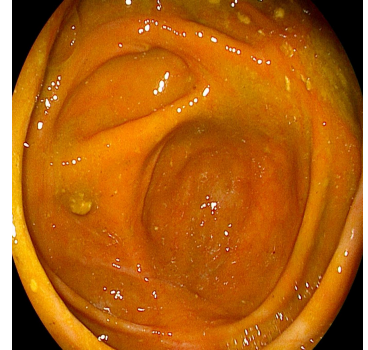

[2]Cecum



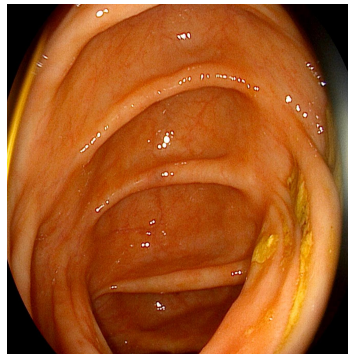

[3]Hepatic flexure



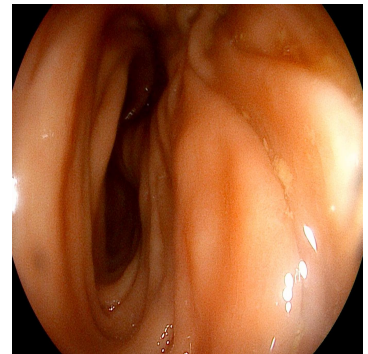

[4]Transverse Colon



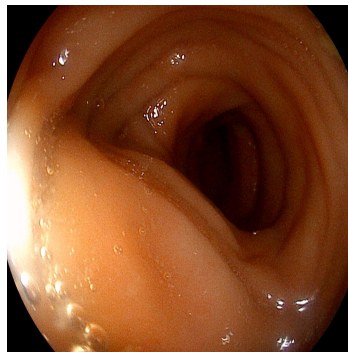

[5]Descending Colon



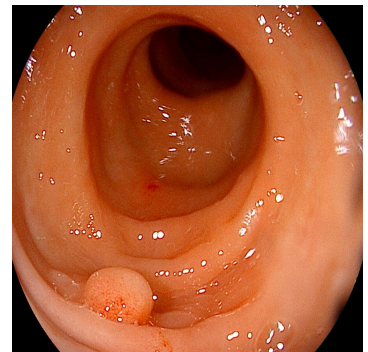

[6]Sigmoid Colon



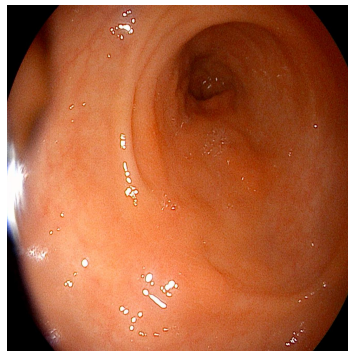

[7]Rectum



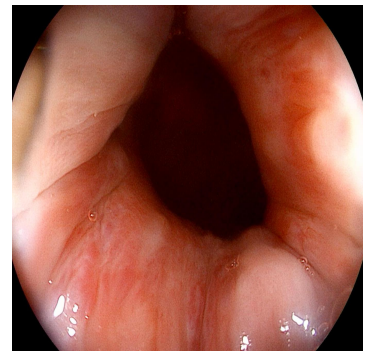

[8]Anal canal

Signature \_\_\_\_\_ พญ.อิชฎาพร พานเทียน

Reported by EndoCAPTURE