



โรงพยาบาลตาดลิ

ถ.หัตถ์นัย บ้านตาดลิใหญ่ หมู่ 14 ตำบล ตาดลิ อำเภอ ตาดลิ จังหวัด นครสวรรค์ 60140

HN : 133171

Name : นายจตุรย์ อรชร

Gender : ชาย

Age : 0 ปี

Operation Date : 15-06-2568 (11:55:46)

โครงการคัดกรองมะเร็งลำไส้ (Colonoscopy Screening)

Screening Report (Colonoscopy)

ENDOSCOPIST

นพ.ปวีร์ ทองอาจรณ์

ASSISTANTS

N/A

ATTENDENT

PATIENT IN: 11:55:46

OPERATION TIME : 11:55:46 - 12:30:50 (35 Minutes)

WITHDRAWAL TIME :

INSERTION TIME :

PLACE :

ENDOSCOPE USED : medica SN 00000 [medica]

BRIEF HISTORY : CRC screening

INDICATION : CRC screening

ANESTHESIA : IV sedation

MEDICATION : Propofol 200 mg.

Dormicum 1.5 mg.

Fentanyl 25 mcg.

PRE-DIAGNOSTIC : CRC screening

Boston Bowel Prep Score : -

BOWEL PREPARATION : Excellent

TECHNIQUE : None

FINDINGS:

Anal canal:

Normal

Rectum:

2 polyp NICE II --> hot snair polypectomy was done + hemoclip

Sigmoid Colon:

2 cm polyp NICE II at recto-sigmoid colon --> hot snair polypectomy was done

Descending Colon:

3 polyp NICE II --> hot snair polypectomy was done

Splenic flexure:

Normal

Transverse Colon:

Normal

Hepatic flexure:

Normal

Ascending Colon:

Normal

Appendiceal Orifice:

Normal

Cecum:

3 mm pedunculated polyp NICE II --> hot snair polypectomy was done

Terminal ileum:

Normal

POST-DIAGNOSTIC

K635 Colonic polyp

PROCEDURE

4523 Colonoscopy

4542 Polypectomy

Hemoclip 1 pcs.

COMPLICATION : None Complication

ESTIMATED BLOOD LOSS : N/A

BLOOD TRANSFUSION : N/A

PLAN : N/A



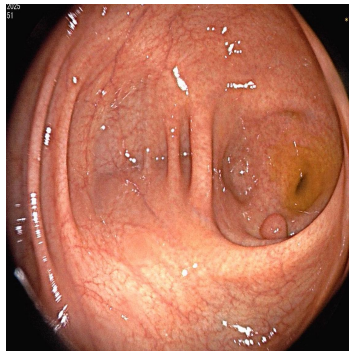

[1]



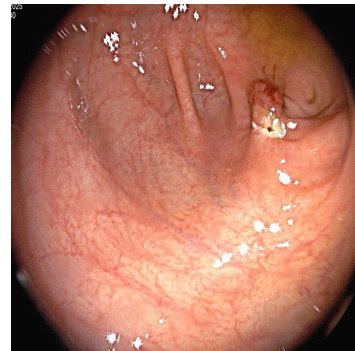

[2]



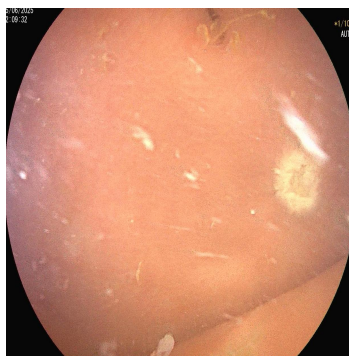

[3]



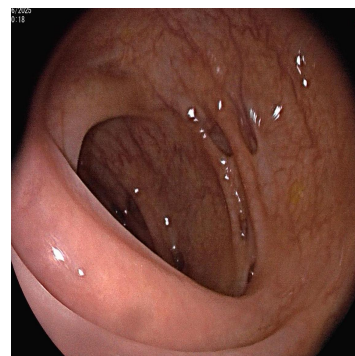

[4]



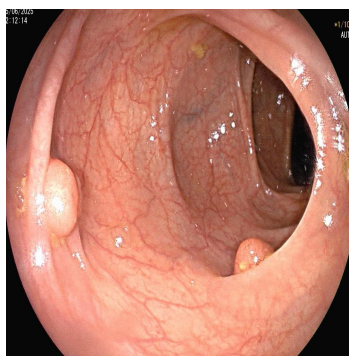

[5]



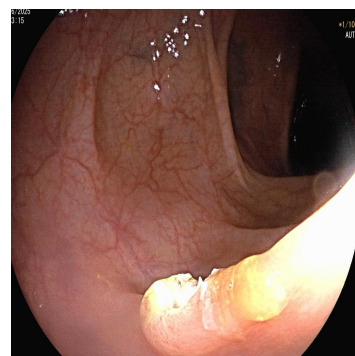

[6]



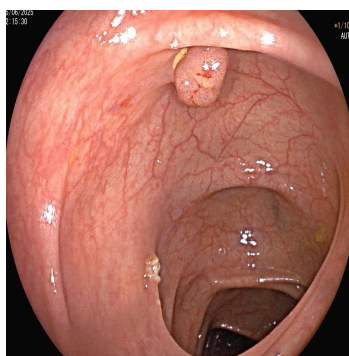

[7]



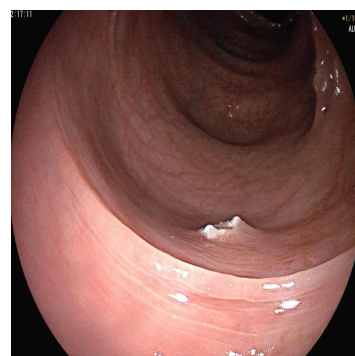

[8]

Signature _____ นพ.ปวีร์ ทองอาจรณ์

Reported by EndoCAPTURE



โรงพยาบาลตากลิ

ถ.หัตถ์นัย บ้านตากลิใหญ่ หมู่ 14 ตำบล ตากลิ อำเภอ ตากลิ จังหวัด นครสวรรค์ 60140

HN : 133171

Name : นายจตุรณ อรชร

Gender : ชาย

Age : 0 ปี

Operation Date : 15-06-2568 (11:55:46)

โครงการคัดกรองมะเร็งลำไส้ (Colonoscopy Screening)

Screening Report (Colonoscopy)



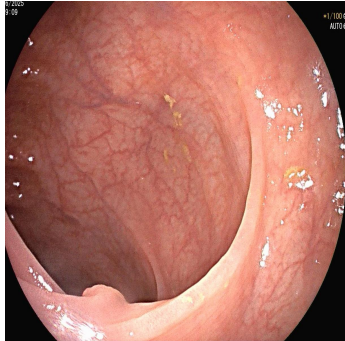

[9]



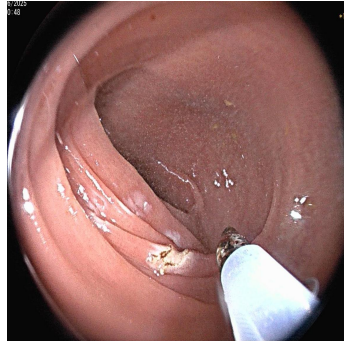

[10]



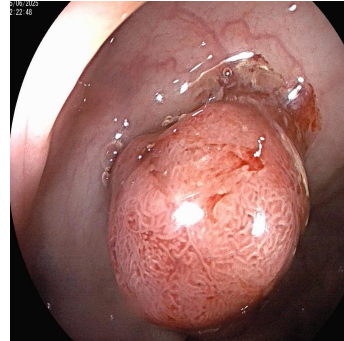

[11]



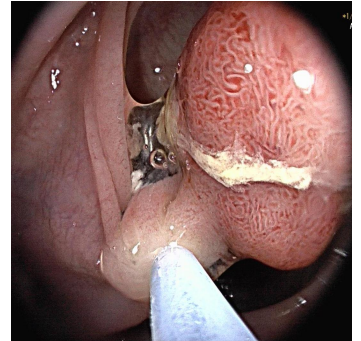

[12]



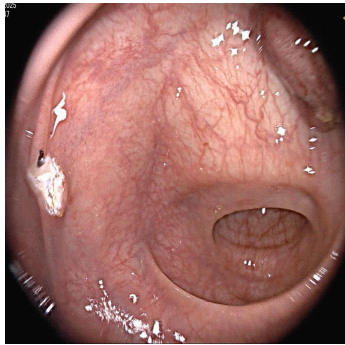

[13]



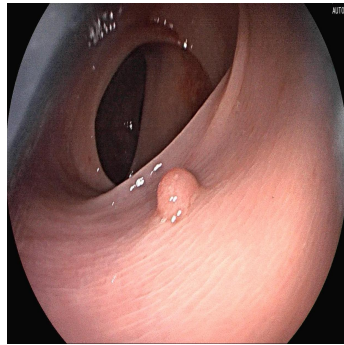

[14]



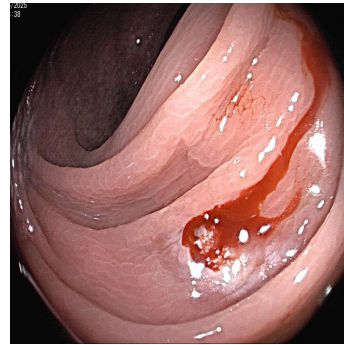

[15]



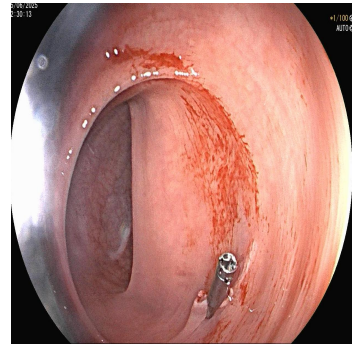

[16]



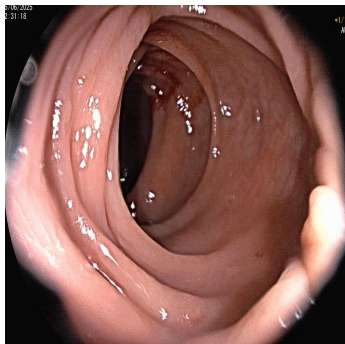

[17]



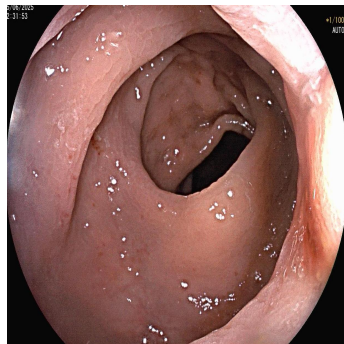

[18]

Signature _____ นพ.ปวีร์ ทองธารณ์

Reported by EndoCAPTURE