



โรงพยาบาลตาคี

ถ.หัตถ์ บ้านตาคีใหญ่ หมู่ 14 ตำบล ตาคี อำเภอ ตาคี จังหวัด นครสวรรค์ 60140

HN : 133562

Name : นางสมปอง ช้วยสุด

Gender : หญิง

Age : 60 ปี

Operation Date : 15-06-2568 (09:06:31)

โครงการคัดกรองมะเร็งลำไส้ (Colonoscopy Screening)

Screening Report (Colonoscopy)

ENDOSCOPIST

นพ.นที พักนา

ASSISTANTS

N/A

ATTENDENT

PATIENT IN: 09:06:31

OPERATION TIME : 09:06:31 - 09:54:05 (47 Minutes)

WITHDRAWAL TIME :

INSERTION TIME :

PLACE :

ENDOSCOPE USED : medica SN 00000 [medica]

BRIEF HISTORY :

INDICATION : CRC screening

ANESTHESIA : IV sedation

MEDICATION : N/A

Boston Bowel Prep Score : C (FAILURE)

BOWEL PREPARATION : Fair

TECHNIQUE : None

FINDINGS:

Anal canal:

Normal

Rectum:

Normal

Sigmoid Colon:

two 0.05 cm sessile polyp polypectomy was done by cold snare at 30 cm A 1.2 cm pedunculated polyp polypectomy was done by hot snare and hemoclip was applied for prevent bleeding at 20 cm

Descending Colon:

A 0.7 cm sessile polyp polypectomy was done by cold snare at 40 cm

Splenic flexure:

Normal

Transverse Colon:

Normal

Hepatic flexure:

Normal

Ascending Colon:

Normal

Appendiceal Orifice:

Normal

Cecum:

poor bowel prep

Terminal ileum:

Normal

POST-DIAGNOSTIC

K635 Colonic polyp

PROCEDURE

4523 Colonoscopy

Polypectomy with Hot snare

COMPLICATION : None Complication

ESTIMATED BLOOD LOSS : N/A

BLOOD TRANSFUSION : N/A

PLAN : N/A



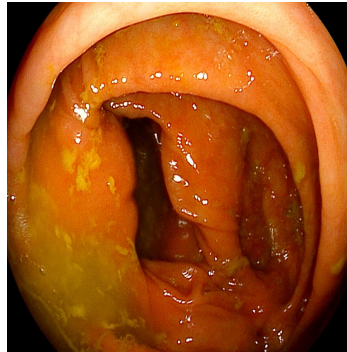

[1]



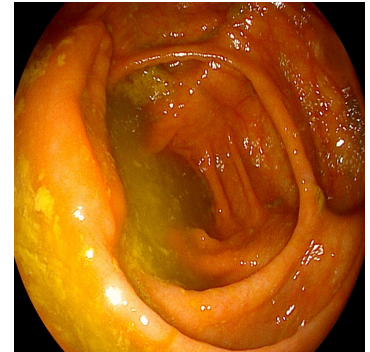

[2]



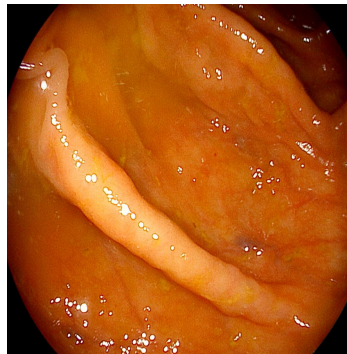

[3]



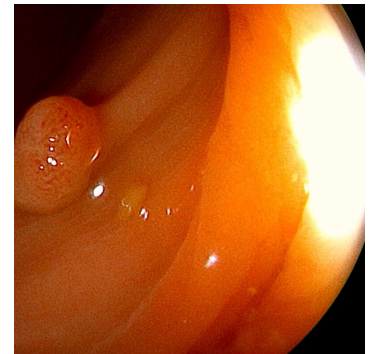

[4]



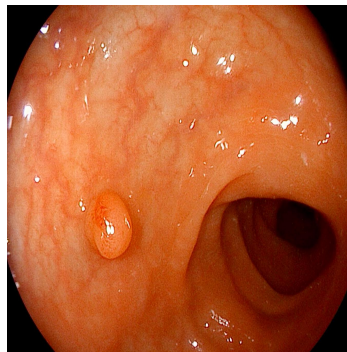

[5]



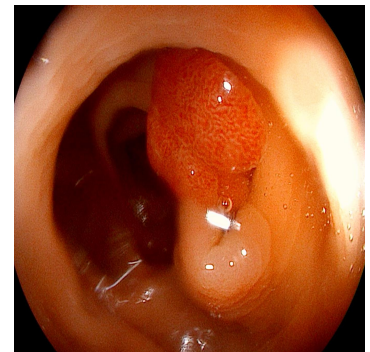

[6]



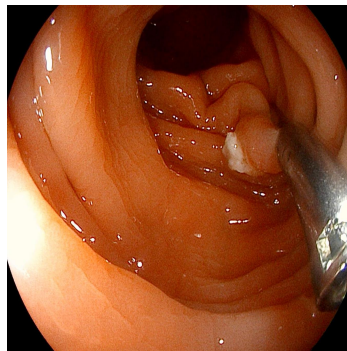

[7]

Signature _____ นพ.นที พักนา

Reported by EndoCAPTURE