



โรงพยาบาลตาดลิ

ถ.หัตถ์นัย บ้านตาดลิใหญ่ หมู่ 14 ตำบล ตาดลิ อำเภอ ตาดลิ จังหวัด นครสวรรค์ 60140

HN : 141079

Name : นายสุทัศน์ ทาห้วยแก้ว

Gender : ชาย

Age : 63 ปี

Operation Date : 14-06-2568 (11:55:32)

โครงการคัดกรองมะเร็งลำไส้ (Colonoscopy Screening)

Screening Report (Colonoscopy)

ENDOSCOPIST

พญ.อนรรฆวี จง

ASSISTANTS

N/A

ATTENDENT

PATIENT IN: 11:55:32

OPERATION TIME : 11:55:32 - 12:42:14 (46 Minutes)

WITHDRAWAL TIME :

INSERTION TIME :

PLACE :

ENDOSCOPE USED : medica SN 00000 [medica]

BRIEF HISTORY : Fit Positive

INDICATION : Fit Positive

ANESTHESIA : IV sedation

MEDICATION : N/A

PRE-DIAGNOSTIC : Fit Positive

Boston Bowel Prep Score : B (SUCCESS)

BOWEL PREPARATION : Good PEG

TECHNIQUE : CO2 Sufflation

FINDINGS:

Anal canal:

Normal

Rectum:

Seen rectal colon polyp
NICEII 7cm from AV --EMR

Sigmoid Colon:

Normal

Descending Colon:

Seen descending colon
polyp NICEII --EMR

Splenic flexure:

Normal

Transverse Colon:

Seen transverse colon
polyp NICEII --EMR

Hepatic flexure:

Normal

Ascending Colon:

Normal

Appendiceal Orifice:

Normal

Cecum:

Seen cecal polyp NICEII --
EMR

Terminal ileum:

Normal

POST-DIAGNOSTIC

K635 Colonic polyp

PROCEDURE

4523 Colonoscopy

Polypectomy with Hot snare *4 polyps

SPECIMEN : 4 specimens Bottle

COMPLICATION : None Complication

ESTIMATED BLOOD LOSS : N/A

BLOOD TRANSFUSION : N/A

PLAN : N/A



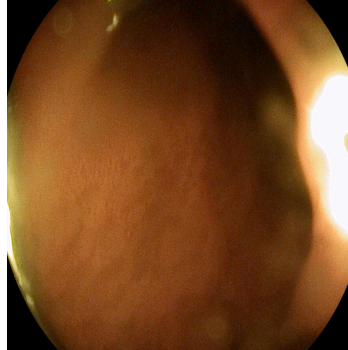

[1]Terminal ileum



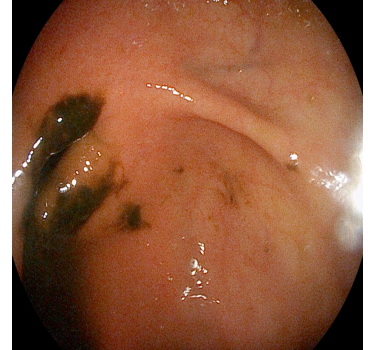

[2]Cecum



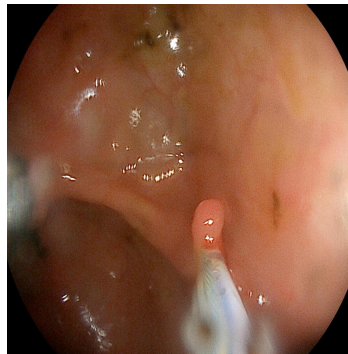

[3]Cecum
Cecal polyp NICEII



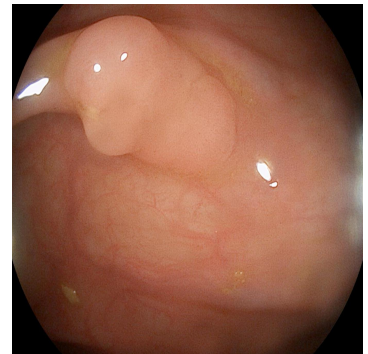

[4]Transverse Colon
TV polyp NICEII



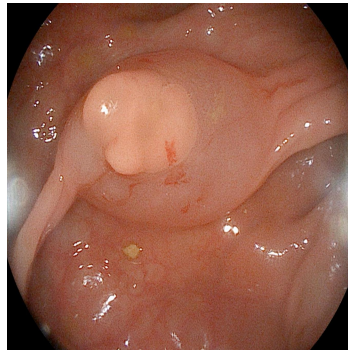

[5]Transverse Colon
TV polyp NICEII



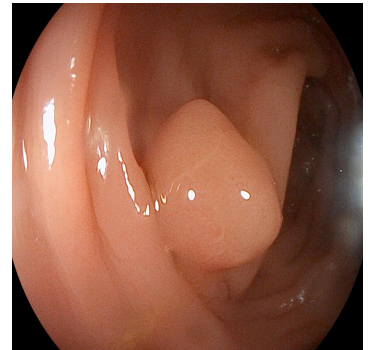

[6]Descending Colon
Descending colon NICEII



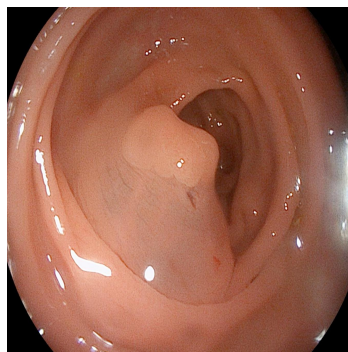

[7]Rectum
Rectal NICEII



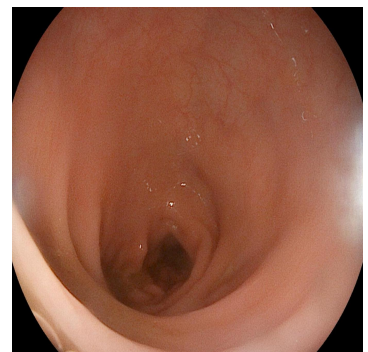

[8]Rectum

Signature

พญ.อนรรฆวี จง

Reported by EndoCAPTURE