



โรงพยาบาลตาดลิ

ถ.หัตถ์นัย บ้านตาดลิใหญ่ หมู่ 14 ตำบล ตาดลิ อำเภอ ตาดลิ จังหวัด นครสวรรค์ 60140

HN : 148283

Name : น.ส.สุภรณี อนันตนิริทธิ์

Gender : หญิง

Age : 61 ปี

Operation Date : 14-06-2568 (13:30:01)

โครงการคัดกรองมะเร็งลำไส้ (Colonoscopy Screening)

Screening Report (Colonoscopy)

ENDOSCOPIST

พญ.อิชฎาพร พานเทียน

ASSISTANTS

N/A

ATTENDENT

PATIENT IN: 13:30:01

OPERATION TIME : 13:30:01 - 13:55:48 (25 Minutes)

WITHDRAWAL TIME :

INSERTION TIME :

PLACE :

ENDOSCOPE USED : medica SN 00000 [medica]

BRIEF HISTORY : FIT test +

INDICATION : CRC screening
Fit Positive

ANESTHESIA : IV sedation

MEDICATION : Propofol 130 mg.

Dormicum 2 mg.

Fentanyl 50 mcg.

PRE-DIAGNOSTIC : FIT test +

Boston Bowel Prep Score : B (SUCCESS)

BOWEL PREPARATION : Good PEG

TECHNIQUE : CO2 Sufflation

FINDINGS:

Anal canal:	Normal
Rectum:	Normal
Sigmoid Colon:	Normal
Descending Colon:	Normal
Splenic flexure:	Normal
Transverse Colon:	Normal
Hepatic flexure:	Multiple diverticulosis
Ascending Colon:	Multiple diverticulosis
Appendiceal Orifice:	Normal
Cecum:	Multiple diverticulosis with mucosal erythematous
Terminal ileum:	Normal

POST-DIAGNOSTIC

Rt side diverticulosis

K573 Diverticulitis/Diverticulosis/Diverticulum

PROCEDURE

4523 Colonoscopy

COMPLICATION : None Complication

ESTIMATED BLOOD LOSS : N/A

BLOOD TRANSFUSION : N/A

PLAN : N/A



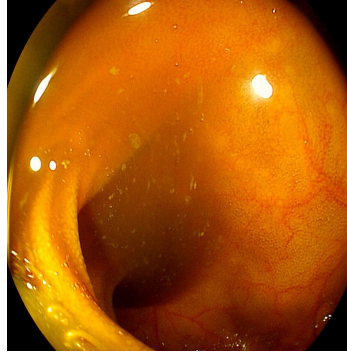

[1]Terminal ileum



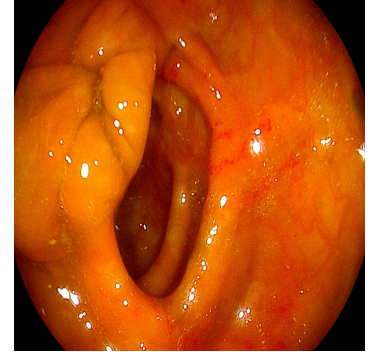

[2]Cecum



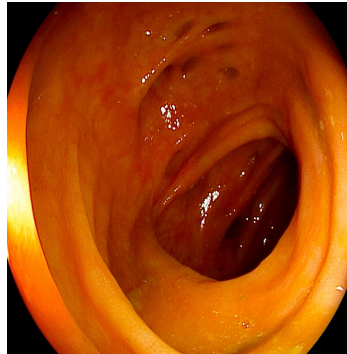

[3]Hepatic flexure



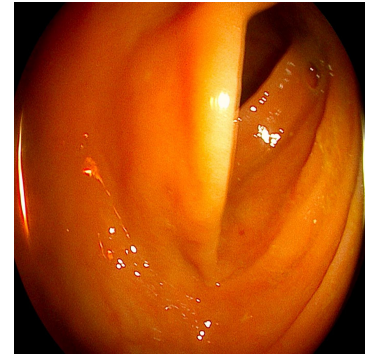

[4]Transverse Colon



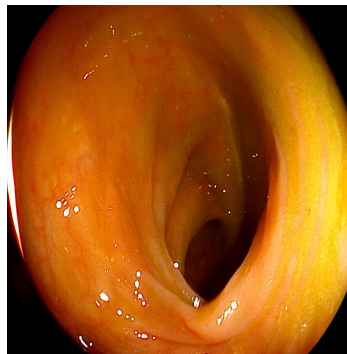

[5]Descending Colon



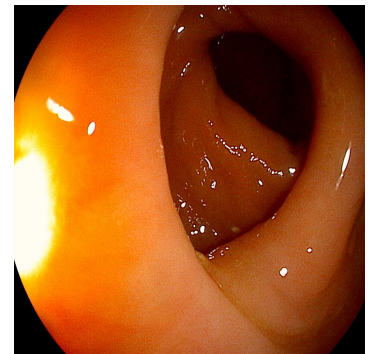

[6]Sigmoid Colon



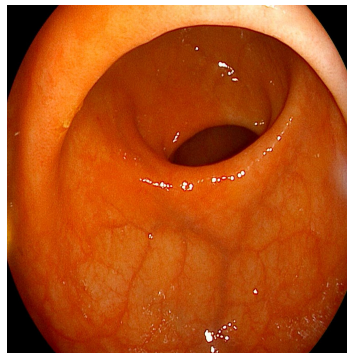

[7]Rectum



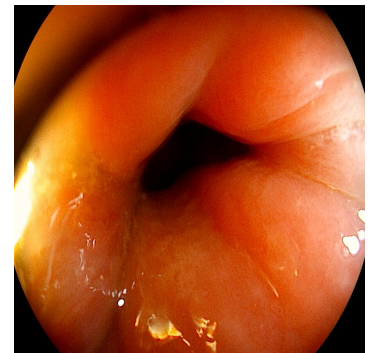

[8]Anal canal

Signature _____ พญ.อิชฎาพร พานเทียน

Reported by EndoCAPTURE