โรงพยาบาลตาคลี

ถ.หัสนัย บ้านตาคลีใหญ่ หมู่ 14 ตำบล ตาคลี อำเภอ ตาคลี จังหวัด นครสวรรค์ 60140

HN : 154321

Name : นางสมรวม บุญเจริญ

Gender : หญิง

Age : 62 ปี

Operation Date : 14-06-2568 (14:05:15)

โครงการคัดกรองมะเร็งลำไส้ (Colonoscopy Screening)

Screening Report (Colonoscopy)

ENDOSCOPIST
พญ.อนรรฆวี ฉง

ASSISTANTS
N/A

ATTENDENT

PATIENT IN: 14:05:15
OPERATION TIME : 14:05:15 - 14:40:42 (35 Minutes)
WITHDRAWAL TIME :
INSERTION TIME :
PLACE :
ENDOSCOPE USED : medica SN 00000 [medica]
BRIEF HISTORY : Fit Positive
INDICATION : Fit Positive
ANESTHESIA : IV sedation
MEDICATION : N/A
PRE-DIAGNOSTIC : Fit Positive
Boston Bowel Prep Score : A (**SUCCESS**)
BOWEL PREPARATION : Excellent PEG
TECHNIQUE : CO2 Sufflation
FINDINGS:

Anal canal:	**Normal**
Rectum:	**Normal**
Sigmoid Colon:	**Normal**
Descending Colon:	**Normal**
Splenic flexure:	**Normal**
Transverse Colon:	**Normal**
Hepatic flexure:	**Normal**
Ascending Colon:	**Normal**
Appendiceal Orifice:	**Multiple diverticulosis**
Cecum:	**Normal**
Terminal ileum:	**Normal**

POST-DIAGNOSTIC
Ascending diverticulosis
PROCEDURE
4523 Colonoscopy

COMPLICATION : No Immediate Complication
ESTIMATED BLOOD LOSS : N/A
BLOOD TRANSFUSION : N/A
PLAN : N/A

[1]Terminal ileum

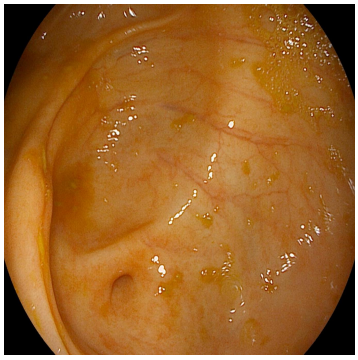
[2]Cecum

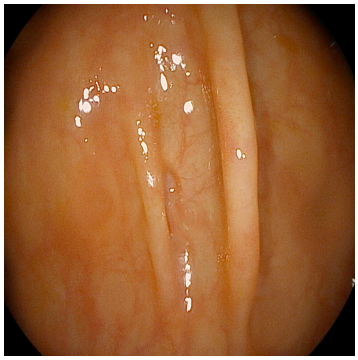
[3]Ascending Colon Diverticulum

[4]Ascending Colon Diverticulum

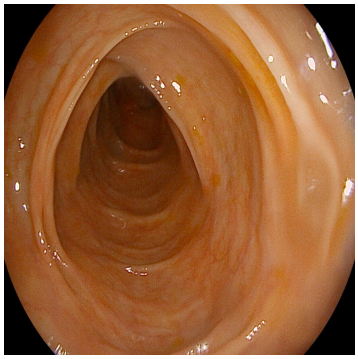
[5]Transverse Colon

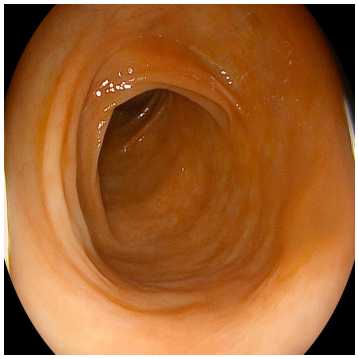
[6]Descending Colon

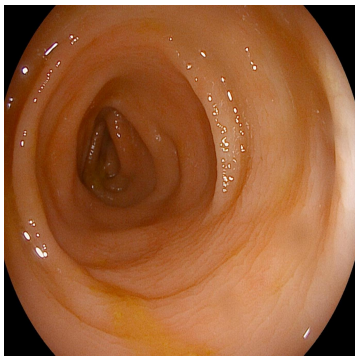
[7]Sigmoid Colon

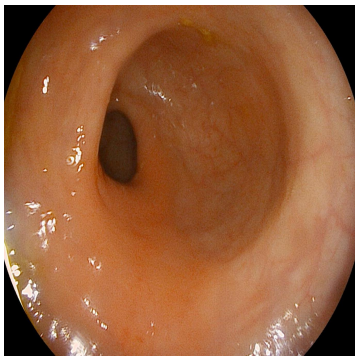
[8]Rectum

Signature พญ.อนรรฆวี ฉง **Reported by EndoCAPTURE**