



โรงพยาบาลตาดลิ

ถ.หัตถ์นัย บ้านตาดลิใหญ่ หมู่ 14 ตำบล ตาดลิ อำเภอ ตาดลิ จังหวัด นครสวรรค์ 60140

HN : 2073

Name : นางสาวจิตกร พิภพทอง

Gender : หญิง

Age : 55 ปี

Operation Date : 14-06-2568 (11:42:17)

โครงการคัดกรองมะเร็งลำไส้ (Colonoscopy Screening)

Screening Report (Colonoscopy)

ENDOSCOPIST

นพ.ปวีร์ ทองธารณ์

ASSISTANTS

N/A

ATTENDENT

PATIENT IN: 11:42:17

OPERATION TIME : 11:42:17 - 12:03:21 (21 Minutes)

WITHDRAWAL TIME :

INSERTION TIME :

PLACE :

ENDOSCOPE USED : medica SN 00000 [medica]

BRIEF HISTORY : CRC screening

INDICATION : CRC screening

ANESTHESIA : IV sedation

MEDICATION : Propofol 150 mg.

Dormicum 1.5 mg.

Fentanyl 25 mcg.

PRE-DIAGNOSTIC : CRC screening

Boston Bowel Prep Score : -

BOWEL PREPARATION : Good

TECHNIQUE : None

FINDINGS:

Anal canal:

Normal

Rectum:

Normal

Sigmoid Colon:

mild erythema with small clean based ulcer at sigmoid colon

Descending Colon:

Normal

Splenic flexure:

Normal

Transverse Colon:

Normal

Hepatic flexure:

Normal

Ascending Colon:

Normal

Appendiceal Orifice:

Normal

Cecum:

Normal

Terminal ileum:

Normal

POST-DIAGNOSTIC

K529 Colitis

PROCEDURE

4523 Colonoscopy

COMPLICATION : None Complication

ESTIMATED BLOOD LOSS : N/A

BLOOD TRANSFUSION : N/A

PLAN : N/A



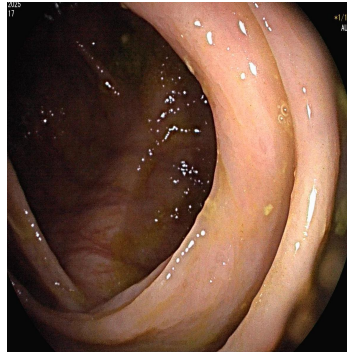

[1]



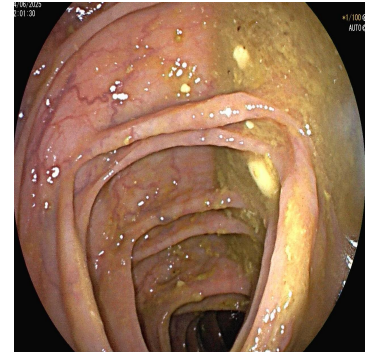

[2]



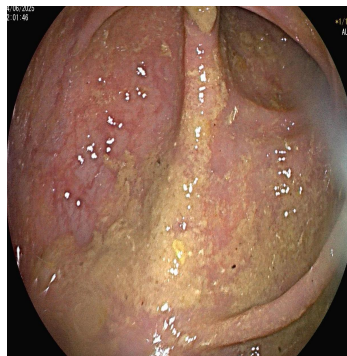

[3]



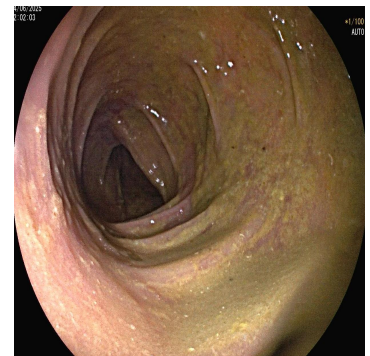

[4]



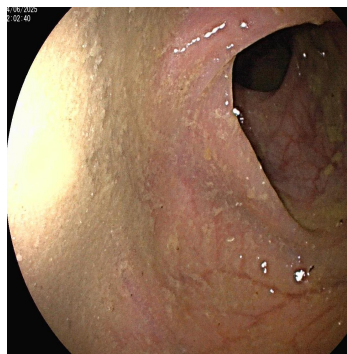

[5]



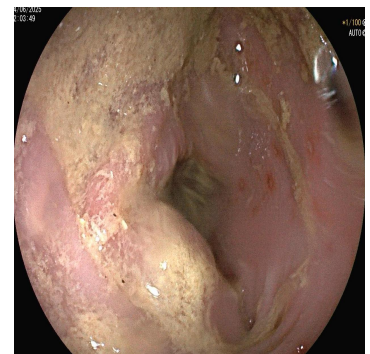

[6]



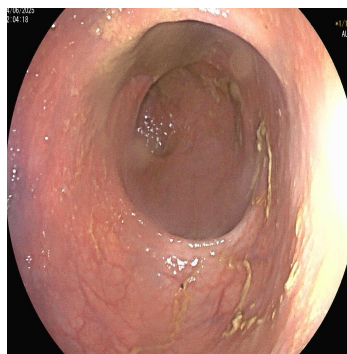

[7]

Signature _____ นพ.ปวีร์ ทองธารณ์

Reported by EndoCAPTURE