



โรงพยาบาลตากลิ

ก.หัตถ์ บำบัดตากลิใหญ่ หมู่ 14 ตำบล ตากลิ อำเภอ ตากลิ จังหวัด นครสวรรค์
60140

HN : 42000

Name : นายประสาร ไพรสันต์

Gender : ชาย

Age : 60 ปี

Operation Date : 14-06-2568 (14:07:14)

โครงการคัดกรองมะเร็งลำไส้ (Colonoscopy Screening)

Screening Report (Colonoscopy)

ENDOSCOPIST

นพ.ภัทรพงศ์ รัตนธาดากุล

ASSISTANTS

N/A

ATTENDENT

PATIENT IN: 14:07:14

OPERATION TIME : 14:07:14 - 14:20:08 (12
Minutes)

WITHDRAWAL TIME :

INSERTION TIME :

PLACE :

ENDOSCOPE USED : medica SN 00000 [medica]

BRIEF HISTORY :

INDICATION : Fit Positive

ANESTHESIA : TIVA

MEDICATION : N/A

PRE-DIAGNOSTIC : Fit Positive

Boston Bowel Prep Score : -

BOWEL PREPARATION : Fair

TECHNIQUE : None

FINDINGS:

Anal canal:

Normal

Rectum:

Sessile polyp NICE2 at
rectum colon 4 mm s/p
polypectomy

Sigmoid Colon:

Normal

Descending Colon:

Normal

Splenic flexure:

Normal

Transverse Colon:

Normal

Hepatic flexure:

Pedunculated polyp
NICE2 at hepatic flexure
colon 8 mm s/p
polypectomy

Ascending Colon:

Normal

Appendiceal Orifice:

Normal

Cecum:

Normal

Terminal ileum:

Normal

POST-DIAGNOSTIC

K635 Colonic polyp

K621 Rectal polyp

PROCEDURE

4523 Colonoscopy

4542 Polypectomy

COMPLICATION : None Complication

ESTIMATED BLOOD LOSS : N/A

BLOOD TRANSFUSION : N/A

PLAN : N/A



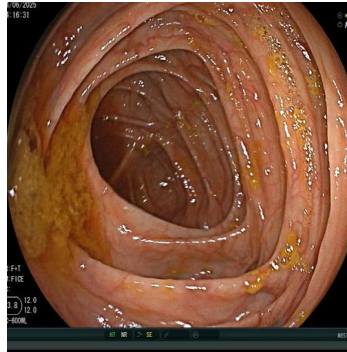

[1]



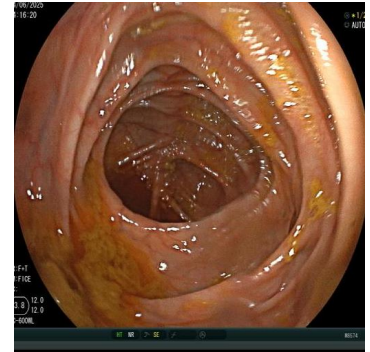

[2]



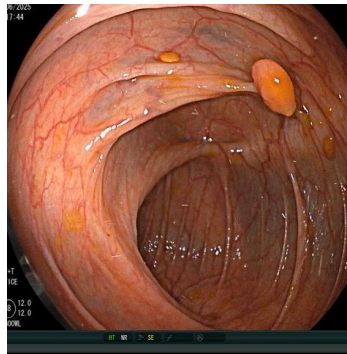

[3]



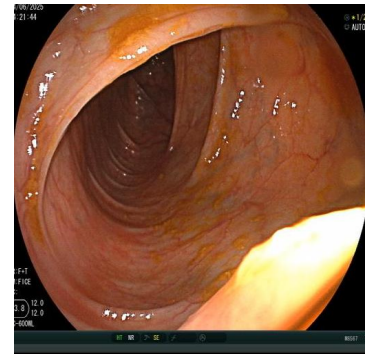

[4]



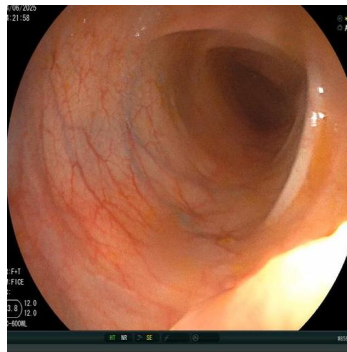

[5]



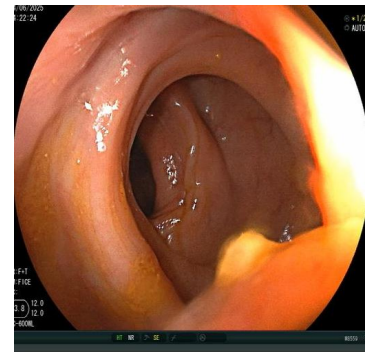

[6]



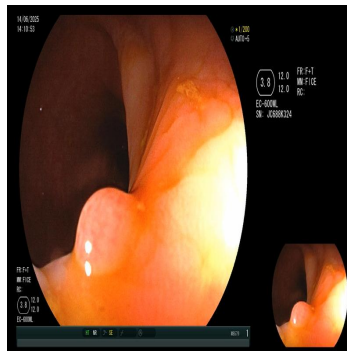

[7]



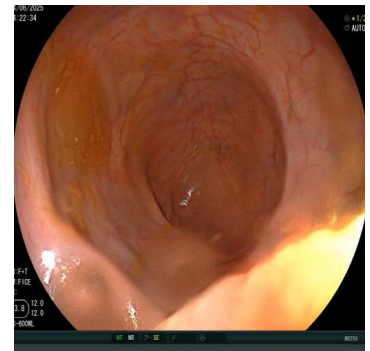

[8]

Signature _____ นพ.ภัทรพงศ์ รัตนธาดากุล

Reported by EndoCAPTURE