โรงพยาบาลตาคลี

ถ.หัสนัย บ้านตาคลีใหญ่ หมู่ 14 ตำบล ตาคลี อำเภอ ตาคลี จังหวัด นครสวรรค์ 60140

HN : 48098

Name : นายสมหวัง เปียนคร

Gender : ชาย

Age : 58 ปี

Operation Date : 14-06-2568 (11:20:55)

โครงการคัดกรองมะเร็งลำไส้ (Colonoscopy Screening)

Screening Report (Colonoscopy)

ENDOSCOPIST
นพ.ปวีร ทองอาภรณ์

ASSISTANTS
N/A

ATTENDENT

PATIENT IN: 11:20:55
OPERATION TIME : 11:20:55 - 11:35:58 (15 Minutes)
WITHDRAWAL TIME :
INSERTION TIME :
PLACE :
ENDOSCOPE USED : medica SN 00000 [medica]
BRIEF HISTORY : CRC screening
INDICATION : CRC screening
ANESTHESIA : IV sedation
MEDICATION : Propofol 130 mg.
Dormicum 1.5 mg.
Fentanyl 50 mcg.
PRE-DIAGNOSTIC : CRC screening
Boston Bowel Prep Score : -
BOWEL PREPARATION : Good
TECHNIQUE : None
FINDINGS:

Anal canal:	**Internal hemorrhoids**
Rectum:	**Normal**
Sigmoid Colon:	**Normal**
Descending Colon:	**Normal**
Splenic flexure:	**Normal**
Transverse Colon:	**Normal**
Hepatic flexure:	**Normal**
Ascending Colon:	**Normal**
Appendiceal Orifice:	**Normal**
Cecum:	**Normal**
Terminal ileum:	**Normal**

POST-DIAGNOSTIC
I842 Internal hemorrhoids without complication
PROCEDURE
4523 Colonoscopy
COMPLICATION : None Complication
ESTIMATED BLOOD LOSS : N/A
BLOOD TRANSFUSION : N/A
PLAN : N/A

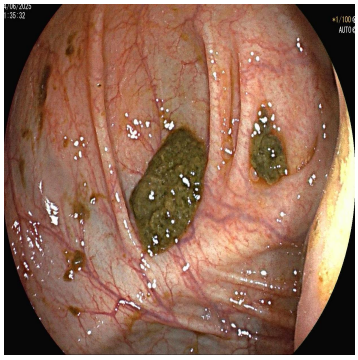
[1]

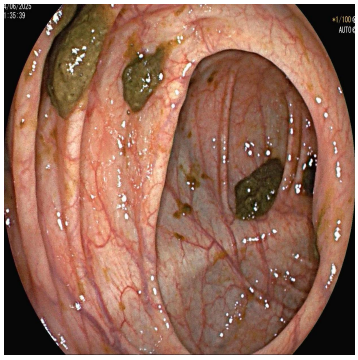
[2]

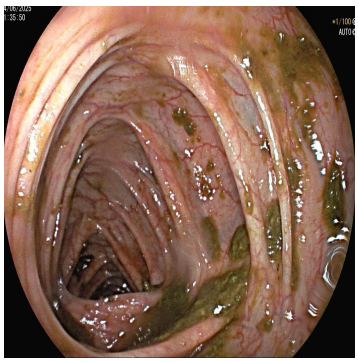
[3]

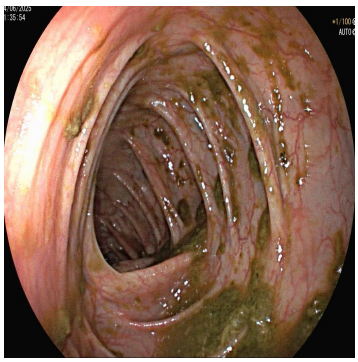
[4]

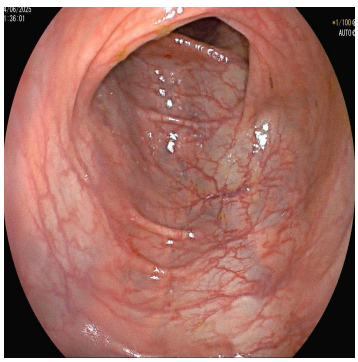
[5]

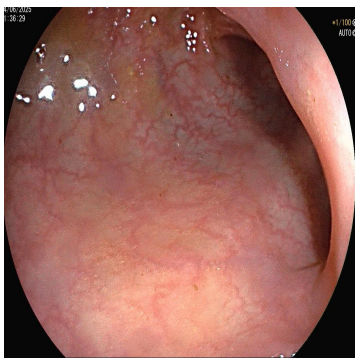
[6]

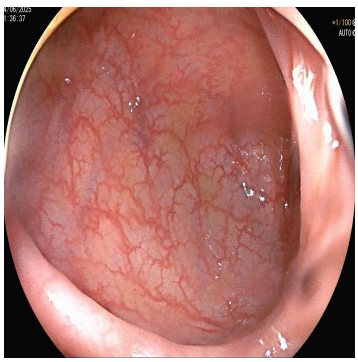
[7]

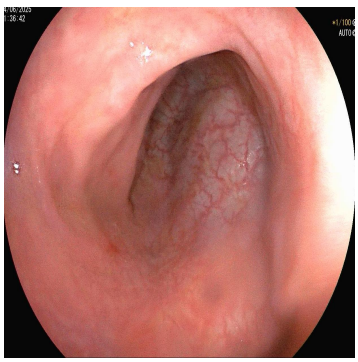
[8]

Signature **นพ.ปวีร ทองอาภรณ์** **Reported by EndoCAPTURE**

โครงการคัดกรองมะเร็งลำไส้ (Colonoscopy Screening)
Screening Report (Colonoscopy)

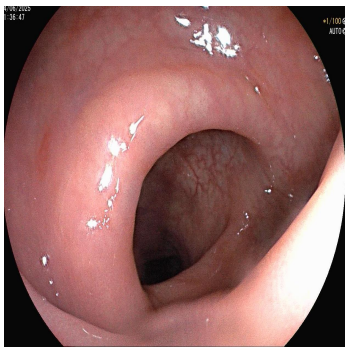

[9]

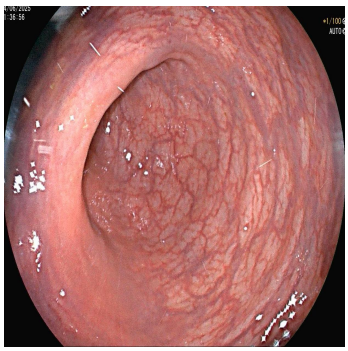

[10]

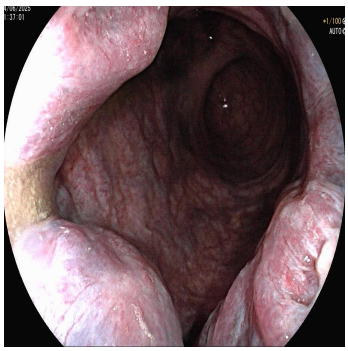

[11]

Signature

นพ.ปวีร ทองอาภรณ์

Reported by EndoCAPTURE