



โรงพยาบาลตาดลิ

ถ.หัตถ์นัย บ้านตาดลิใหญ่ หมู่ 14 ตำบล ตาดลิ อำเภอ ตาดลิ จังหวัด นครสวรรค์ 60140

HN : 5913

Name : นางจุรี แก้วสินชัย

Gender : หญิง

Age : 0 ปี

Operation Date : 15-06-2568 (10:25:46)

โครงการคัดกรองมะเร็งลำไส้ (Colonoscopy Screening)

Screening Report (Colonoscopy)

ENDOSCOPIST

นพ.นที พักนา

ASSISTANTS

N/A

ATTENDENT

PATIENT IN: 10:25:46

OPERATION TIME : 10:25:46 - 10:40:39 (14 Minutes)

WITHDRAWAL TIME :

INSERTION TIME :

PLACE :

ENDOSCOPE USED : medica SN 00000 [medica]

BRIEF HISTORY :

INDICATION : CRC screening

ANESTHESIA : IV sedation

MEDICATION : N/A

Boston Bowel Prep Score : D (FAILURE)

BOWEL PREPARATION : Poor

TECHNIQUE : None

FINDINGS:

Anal canal:

Normal

Rectum:

Normal

Sigmoid Colon:

Two 0.5 cm sessile polyp polypectomy were done by cold snare

Descending Colon:

Normal

Splenic flexure:

Normal

Transverse Colon:

Normal

Hepatic flexure:

Normal

Ascending Colon:

Normal

Appendiceal Orifice:

Normal

Cecum:

Poor bowel

Terminal ileum:

Poor bowel

POST-DIAGNOSTIC

K635 Colonic polyp

PROCEDURE

4523 Colonoscopy

Polypectomy with Cold snare

COMPLICATION : None Complication

ESTIMATED BLOOD LOSS : N/A

BLOOD TRANSFUSION : N/A

PLAN : N/A



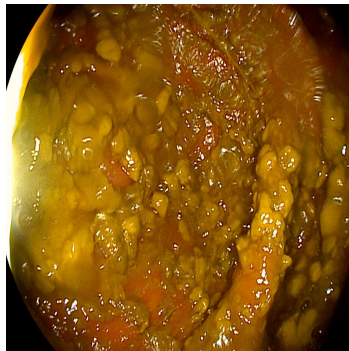

[1]



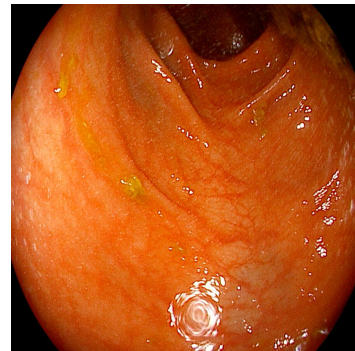

[2]



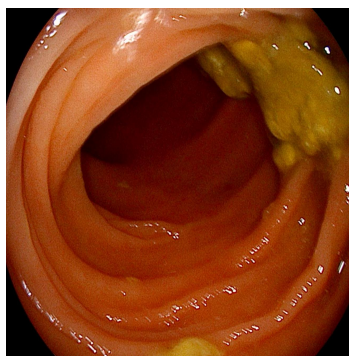

[3]



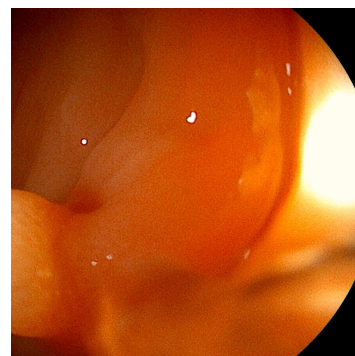

[4]



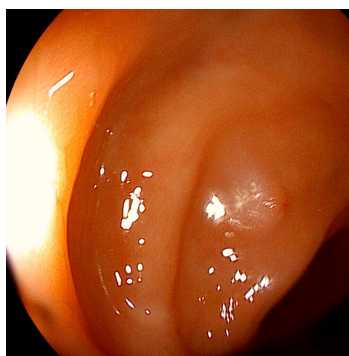

[5]



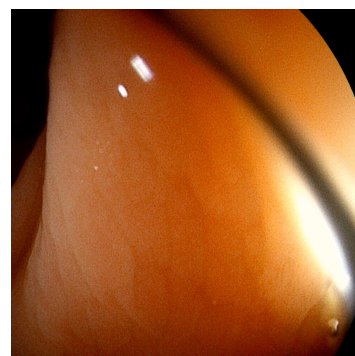

[6]

Signature

นพ.นที พักนา

Reported by EndoCAPTURE