



โรงพยาบาลตากลิ

ถ.หัตถ์นัย บ้านตากลิใหญ่ หมู่ 14 ตำบล ตากลิ อำเภอ ตากลิ จังหวัด นครสวรรค์ 60140

HN : 5922

Name : นางแดง บุญเกิด

Gender : หญิง

Age : 67 ปี

Operation Date : 15-06-2568 (11:46:27)

โครงการคัดกรองมะเร็งลำไส้ (Colonoscopy Screening) Screening Report (Colonoscopy)

ENDOSCOPIST

พญ.อนรรฆวี จง

ASSISTANTS

N/A

ATTENDENT

PATIENT IN: 11:46:27

OPERATION TIME : 11:46:27 - 12:20:23 (33 Minutes)

WITHDRAWAL TIME :

INSERTION TIME :

PLACE :

ENDOSCOPE USED : medica SN 00000 [medica]

BRIEF HISTORY : CRC screening

INDICATION : CRC screening

ANESTHESIA : IV sedation

MEDICATION : N/A

PRE-DIAGNOSTIC : CRC screening

Boston Bowel Prep Score : A (SUCCESS)

BOWEL PREPARATION : Good PEG

TECHNIQUE : CO2 Sufflation

FINDINGS:

Anal canal:	Normal
Rectum:	Normal
Sigmoid Colon:	Normal
Descending Colon:	Normal
Splenic flexure:	Normal
Transverse Colon:	Normal
Hepatic flexure:	Normal
Ascending Colon:	Multiple diverticulosis
Appendiceal Orifice:	Normal
Cecum:	Normal
Terminal ileum:	Normal

POST-DIAGNOSTIC

K573 Diverticulitis/Diverticulosis/Diverticulum

PROCEDURE

4523 Colonoscopy

COMPLICATION : No Immediate Complication

ESTIMATED BLOOD LOSS : N/A

BLOOD TRANSFUSION : N/A

PLAN : N/A



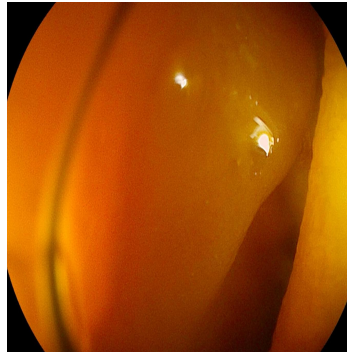

[1]Terminal ileum



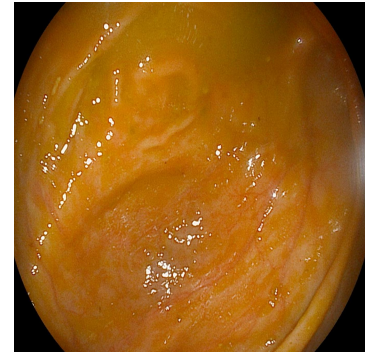

[2]Cecum



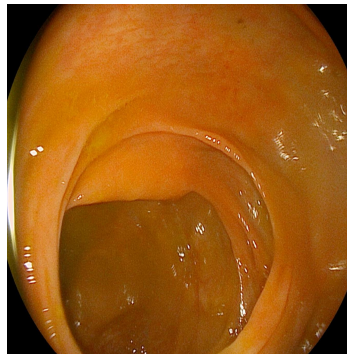

[3]Ascending Colon
Multiple diverticulosis



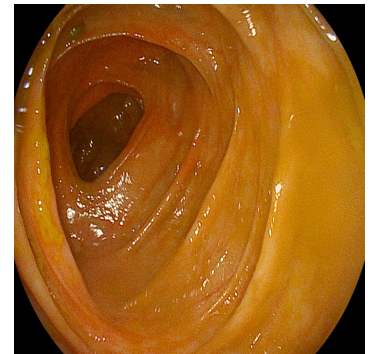

[4]Ascending Colon



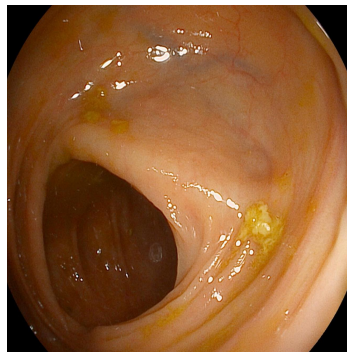

[5]Transverse Colon



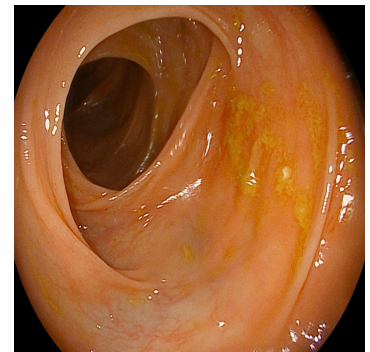

[6]Descending Colon



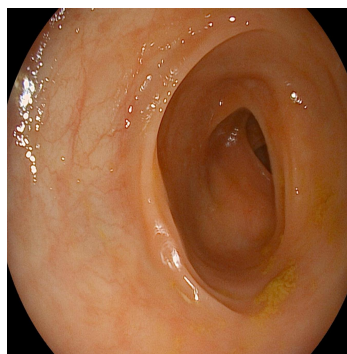

[7]Rectum

Signature

พญ.อนรรฆวี จง

Reported by EndoCAPTURE