



โรงพยาบาลตาคี

ถ.หิสนัย บ้านตาคีใหญ่ หมู่ 14 ตำบล ตาคี อำเภอ ตาคี จังหวัด นครสวรรค์ 60140

HN : 81499

Name : นางบุญมี บุญเกิด

Gender : หญิง

Age : 63 ปี

Operation Date : 15-06-2568 (11:49:27)

โครงการคัดกรองมะเร็งลำไส้ (Colonoscopy Screening)

Screening Report (Colonoscopy)

ENDOSCOPIST

นพ.ประทีป จันทรสิงห์

ASSISTANTS

N/A

ATTENDENT

PATIENT IN: 11:49:27

OPERATION TIME : 11:49:27 - 12:00:56 (11 Minutes)

WITHDRAWAL TIME :

INSERTION TIME :

PLACE :

ENDOSCOPE USED : medica SN 00000 [medica]

BRIEF HISTORY :

INDICATION : CRC screening

ANESTHESIA : IV sedation

MEDICATION : Propofol 100 mg.

Dormicum 1 mg.

Fentanyl 50 mcg.

PRE-DIAGNOSTIC : None Pre-Diagnosis

Boston Bowel Prep Score : -

BOWEL PREPARATION : Good

TECHNIQUE : None

FINDINGS:

Anal canal:	Normal
Rectum:	Normal
Sigmoid Colon:	Normal
Descending Colon:	Normal
Splenic flexure:	Normal
Transverse Colon:	Normal
Hepatic flexure:	Normal
Ascending Colon:	Normal
Appendiceal Orifice:	Normal
Cecum:	Normal
Terminal ileum:	Normal

POST-DIAGNOSTIC

Normal Colonoscopy

PROCEDURE

4523 Colonoscopy

COMPLICATION : No Immediate Complication

ESTIMATED BLOOD LOSS : N/A

BLOOD TRANSFUSION : N/A

PLAN : N/A



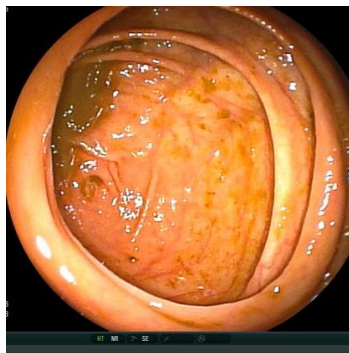

[1]



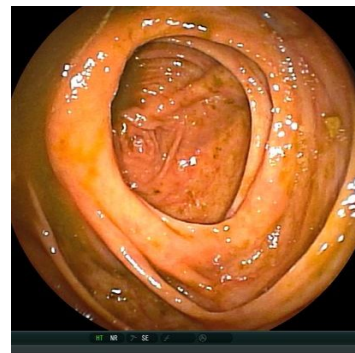

[2]



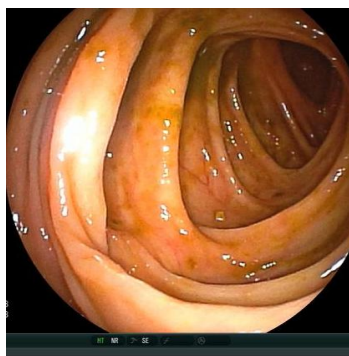

[3]



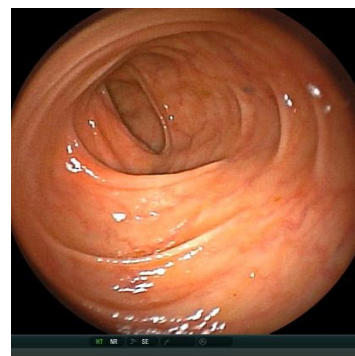

[4]



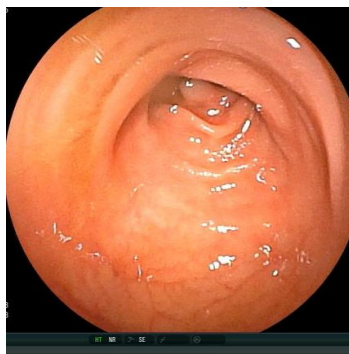

[5]



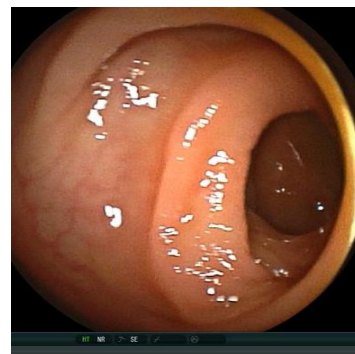

[6]



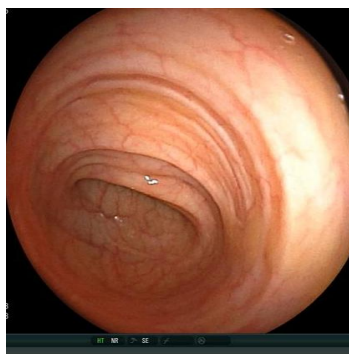

[7]



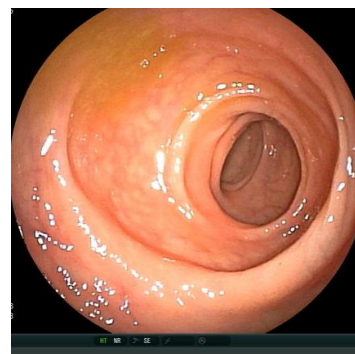

[8]

Signature _____ นพ.ประทีป จันทรสิงห์

Reported by EndoCAPTURE