



โรงพยาบาลตากลิ

ถ.หัตถ์นัย บ้านตากลิใหญ่ หมู่ 14 ตำบล ตากลิ อำเภอ ตากลิ จังหวัด นครสวรรค์ 60140

HN : 829964

Name : นายบุญยัง สอนสวน

Gender : ชาย

Age : 51 ปี

Operation Date : 14-06-2568 (14:45:58)

โครงการคัดกรองมะเร็งลำไส้ (Colonoscopy Screening) Screening Report (Colonoscopy)

ENDOSCOPIST

พญ.อิชฎาพร พานเทียน

ASSISTANTS

N/A

ATTENDENT

PATIENT IN: 14:45:58

OPERATION TIME : 14:45:58 - 15:17:46 (31 Minutes)

WITHDRAWAL TIME :

INSERTION TIME :

PLACE :

ENDOSCOPE USED : medica SN 00000 [medica]

BRIEF HISTORY : FIT test +

INDICATION : Fit Positive

ANESTHESIA : TIVA

MEDICATION : Propofol 110 mg.

Dormicum 2 mg.

Fentanyl 50 mcg.

PRE-DIAGNOSTIC : FIT test +

Boston Bowel Prep Score : B (SUCCESS)

BOWEL PREPARATION : Good PFG

TECHNIQUE : CO2 Sufflation

FINDINGS:

Anal canal:

Normal

Rectum:

Rectosigmoid polyp>
Polypectomy

Sigmoid Colon:

Normal

Descending Colon:

Normal

Splenic flexure:

Normal

Transverse Colon:

Normal

Hepatic flexure:

Normal

Ascending Colon:

Normal

Appendiceal Orifice: IV valve multiple small polyp > Biopsy

Cecum:

Normal

Terminal ileum:

Normal

POST-DIAGNOSTIC

K635 Colonic polyp

PROCEDURE

4523 Colonoscopy

4525 Biopsy

4542 Polypectomy

Polypectomy with Hot snare

SPECIMEN : IC vale polyp, Rectosigmoid polyp
Bottle

COMPLICATION : None Complication

ESTIMATED BLOOD LOSS : N/A

BLOOD TRANSFUSION : N/A

PLAN : N/A



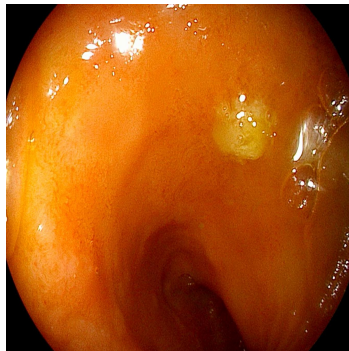

[1]Terminal ileum



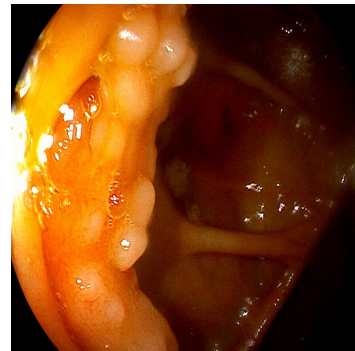

[2]Cecum



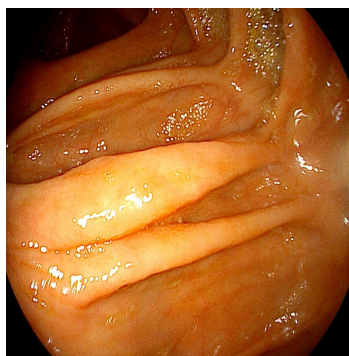

[3]Hepatic flexure



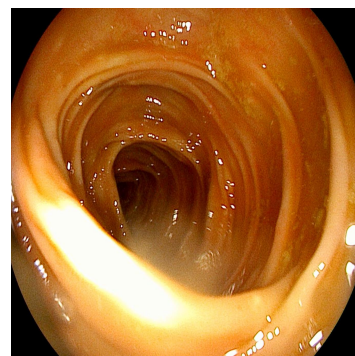

[4]Transverse Colon



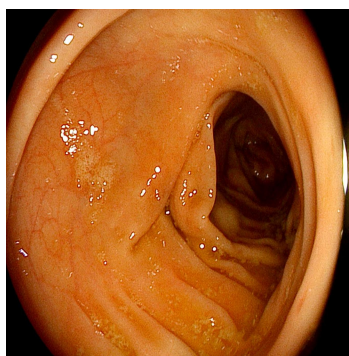

[5]Descending Colon



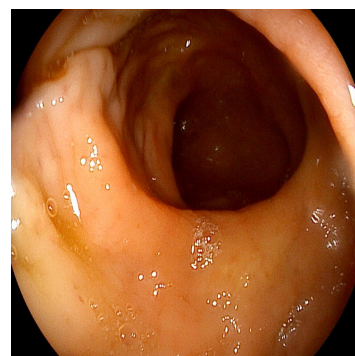

[6]Sigmoid Colon



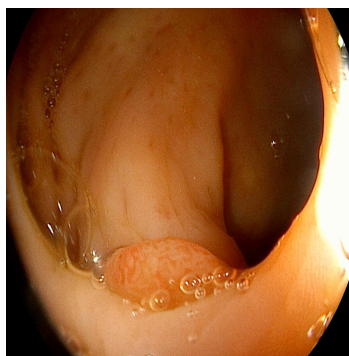

[7]Rectum
rectosigmoid



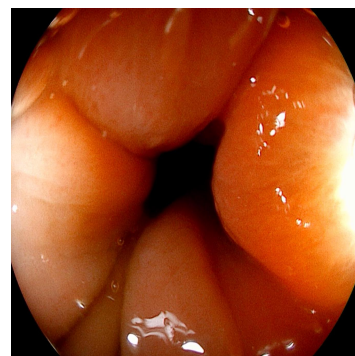

[8]Anal canal

Signature _____ พญ.อิชฎาพร พานเทียน

Reported by EndoCAPTURE