โรงพยาบาลตาคลี
ถ.หัสนัย บ้านตาคลีใหญ่ หมู่ 14 ตำบล ตาคลี อำเภอ ตาคลี จังหวัด นครสวรรค์ 60140

HN : 837116
Name : นายกิมเฮง แซ่อ๊อ
Gender : ชาย
Age : 58 ปี
Operation Date : 14-06-2568 (17:34:23)

โครงการคัดกรองมะเร็งลำไส้ (Colonoscopy Screening)
Screening Report (Colonoscopy)

ENDOSCOPIST พญ.อิษฎาพร พานเทียน
ASSISTANTS N/A
ATTENDENT

PATIENT IN: 17:34:23
OPERATION TIME : 17:34:23 - 18:06:31 (32 Minutes)
WITHDRAWAL TIME :
INSERTION TIME :
PLACE :
ENDOSCOPE USED : medica SN 00000 [medica]
BRIEF HISTORY : FIT test +
INDICATION : Fit Positive
ANESTHESIA : TIVA
MEDICATION : Dormicum
Propofol
Fentanyl
PRE-DIAGNOSTIC : FIT test +
Boston Bowel Prep Score : A (**SUCCESS**)
BOWEL PREPARATION : None
TECHNIQUE : CO2 Sufflation
FINDINGS:

Anal canal:	**Normal**
Rectum:	**Polyp 1 cm > polypectomy + clipping**
Sigmoid Colon:	**Normal**
Descending Colon:	**Normal**
Splenic flexure:	**Normal**
Transverse Colon:	**Normal**
Hepatic flexure:	**Polyp 0.5 cm > EMR polypectomy**
Ascending Colon:	**Normal**
Appendiceal Orifice:	**Normal**
Cecum:	**Normal**
Terminal ileum:	**Normal**

POST-DIAGNOSTIC
K635 Colonic polyp
K621 Rectal polyp
PROCEDURE
4523 Colonoscopy
4542 Polypectomy
Hemoclip 1 pcs. 4836 EMR
Polypectomy with Hot snare

COMPLICATION : No Immediate Complication
ESTIMATED BLOOD LOSS : N/A
BLOOD TRANSFUSION : N/A
PLAN : N/A

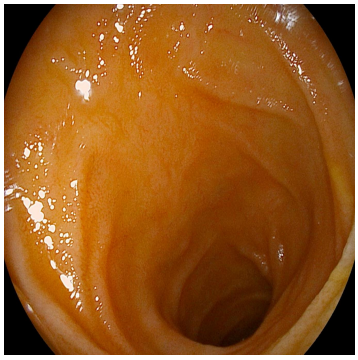
[1]Terminal ileum

[2]Cecum

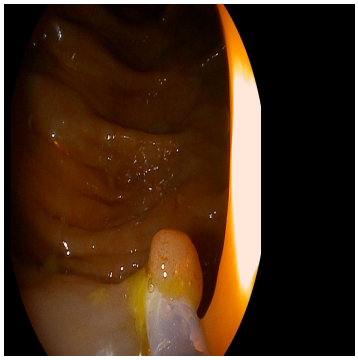
[3]Hepatic flexure

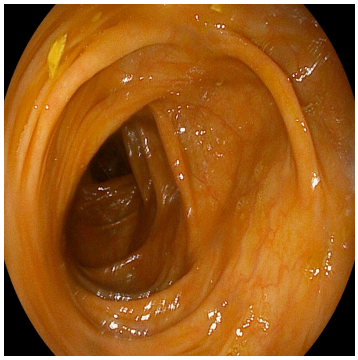
[4]Transverse Colon

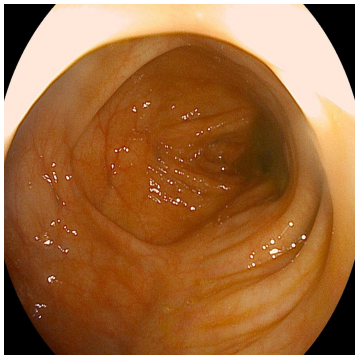
[5]Descending Colon

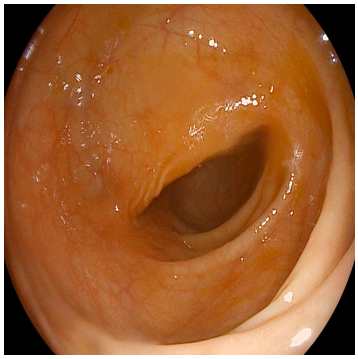
[6]Sigmoid Colon

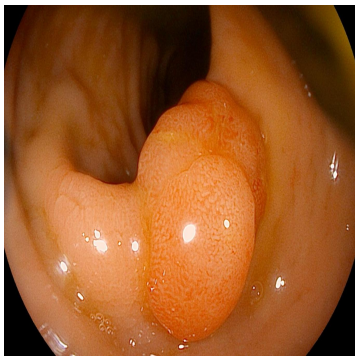
[7]Rectum

[8]Anal canal

Signature_____ พญ.อิษฎาพร พานเทียน

Reported by EndoCAPTURE