



โรงพยาบาลตาดลิ

ถ.หัตถ์นัย บ้านตาดลิใหญ่ หมู่ 14 ตำบล ตาดลิ อำเภอ ตาดลิ จังหวัด นครสวรรค์ 60140

HN : 839273

Name : น.ส.ณัฐณี เขียวประการ

Gender : ชาย

Age : 52 ปี

Operation Date : 14-06-2568 (10:00:37)

โครงการคัดกรองมะเร็งลำไส้ (Colonoscopy Screening)

Screening Report (Colonoscopy)

ENDOSCOPIST

นพ.ปวีร์ ทองอาจรณ์

ASSISTANTS

N/A

ATTENDENT

PATIENT IN: 10:00:37

OPERATION TIME : 10:00:37 - 10:14:45 (14 Minutes)

WITHDRAWAL TIME :

INSERTION TIME :

PLACE :

ENDOSCOPE USED : medica SN 00000 [medica]

BRIEF HISTORY : CRC screening

INDICATION : CRC screening

ANESTHESIA : IV sedation

MEDICATION : Propofol 50 mg.

Dormicum 2 mg.

Fentanyl 80 mcg.

PRE-DIAGNOSTIC : CRC screening

Boston Bowel Prep Score : -

BOWEL PREPARATION : Fair peg

TECHNIQUE : None

FINDINGS:

Anal canal:	Normal
Rectum:	Normal
Sigmoid Colon:	Normal
Descending Colon:	Normal
Splenic flexure:	Normal
Transverse Colon:	Normal
Hepatic flexure:	Normal
Ascending Colon:	Normal
Appendiceal Orifice:	Normal
Cecum:	Normal
Terminal ileum:	Normal

POST-DIAGNOSTIC

I842 Internal hemorrhoids without complication

PROCEDURE

4523 Colonoscopy

COMPLICATION : None Complication

ESTIMATED BLOOD LOSS : N/A

BLOOD TRANSFUSION : N/A

PLAN : N/A



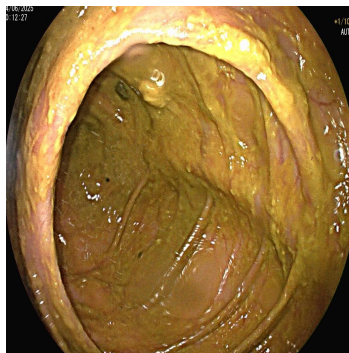

[1]



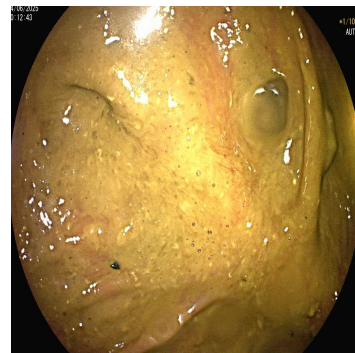

[2]



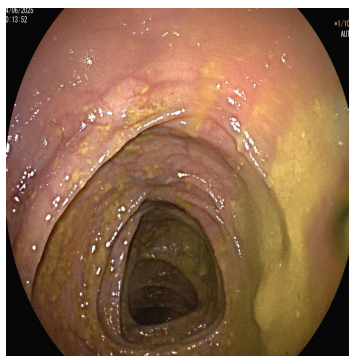

[3]



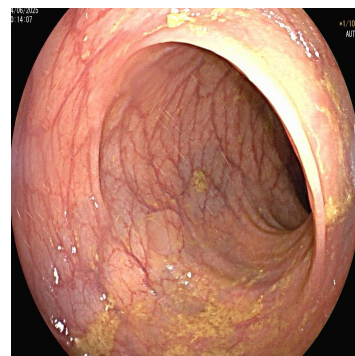

[4]



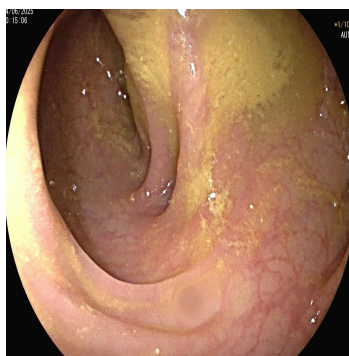

[5]



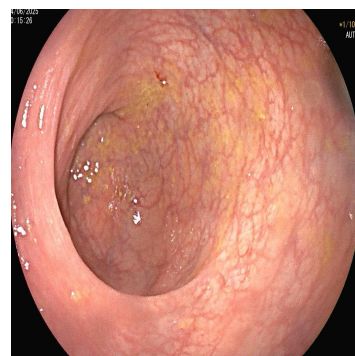

[6]



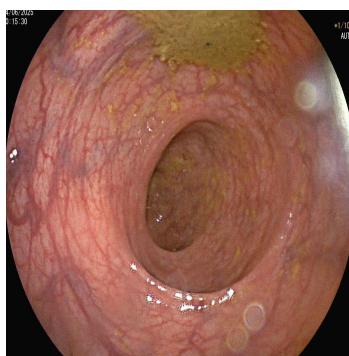

[7]



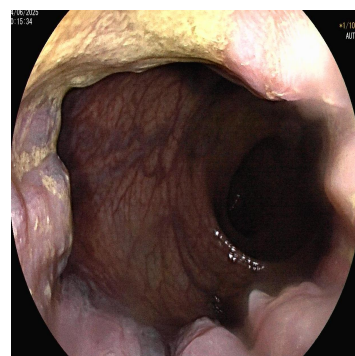

[8]

Signature

✓

นพ.ปวีร์ ทองอาจรณ์

Reported by EndoCAPTURE