



โรงพยาบาลตาคี

ก.หิสนัย บ้านตาคีใหญ่ หมู่ 14 ตำบล ตาคี อำเภอ ตาคี จังหวัด นครสวรรค์ 60140

HN : 850178

Name : นางกานต์ฤพิกตร์ เดียวสุรินทร์

Gender : หญิง

Age : 54 ปี

Operation Date : 14-06-2568 (15:15:27)

โครงการคัดกรองมะเร็งลำไส้ (Colonoscopy Screening)

Screening Report (Colonoscopy)

ENDOSCOPIST

นพ.ประทีป จันทรสิงห์

ASSISTANTS

N/A

ATTENDENT

PATIENT IN: 15:15:27

OPERATION TIME : 15:15:27 - 15:36:29 (21 Minutes)

WITHDRAWAL TIME :

INSERTION TIME :

PLACE :

ENDOSCOPE USED : medica SN 00000 [medica]

BRIEF HISTORY :

INDICATION :

ANESTHESIA : IV sedation

MEDICATION : Propofol 180 mg.

Dormicum 1.5 mg.

Fentanyl 25 mcg.

PRE-DIAGNOSTIC : None Pre-Diagnosis

Boston Bowel Prep Score : -

BOWEL PREPARATION : None

TECHNIQUE : None

FINDINGS:

Anal canal:

Normal

Rectum:

Normal

Sigmoid Colon:

small polyp

Descending Colon:

Normal

Splenic flexure:

Normal

Transverse Colon:

Normal

Hepatic flexure:

Normal

Ascending Colon:

Normal

Appendiceal Orifice:

Normal

Cecum:

Normal

Terminal ileum:

Normal

POST-DIAGNOSTIC

K635 Colonic polyp

PROCEDURE

4542 Polypectomy

COMPLICATION : No Immediate Complication

ESTIMATED BLOOD LOSS : N/A

BLOOD TRANSFUSION : N/A

PLAN : N/A



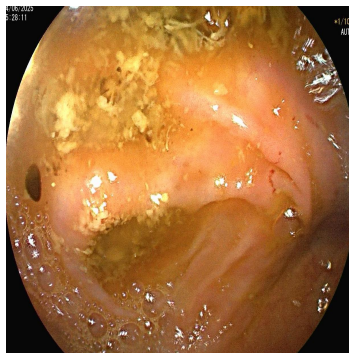

[1]



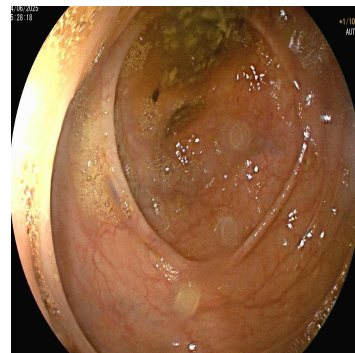

[2]



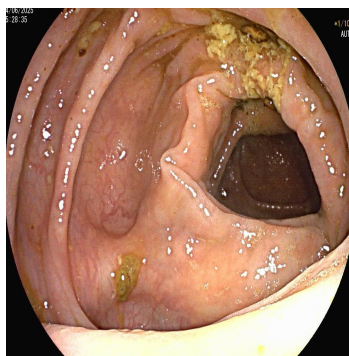

[3]



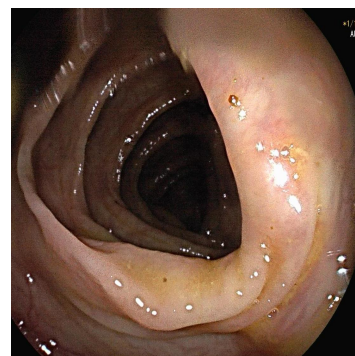

[4]



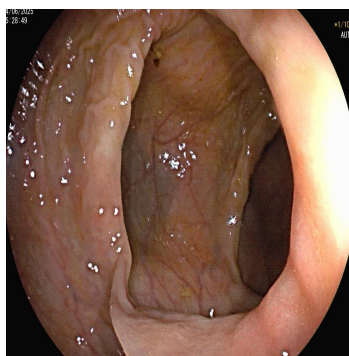

[5]



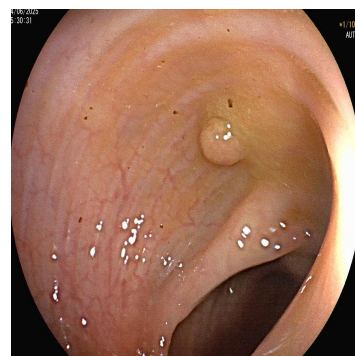

[6] Sigmoid Colon



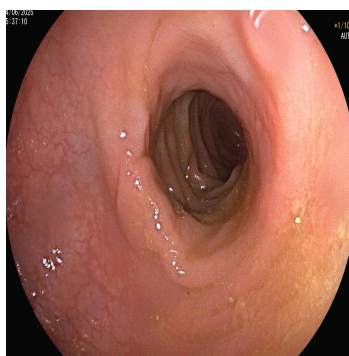

[7]



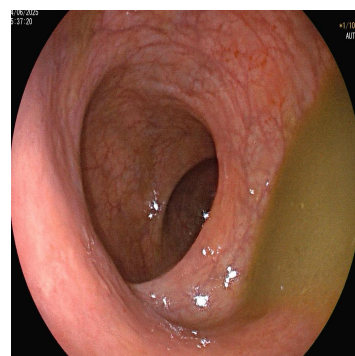

[8]

Signature _____ นพ.ประทีป จันทรสิงห์

Reported by EndoCAPTURE