



โรงพยาบาลตาดลิ

ถ.หัตถ์นัย บ้านตาดลิใหญ่ หมู่ 14 ตำบล ตาดลิ อำเภอ ตาดลิ จังหวัด นครสวรรค์ 60140

HN : 85998

Name : นางสนอง เขียวพริก

Gender : หญิง

Age : 72 ปี

Operation Date : 15-06-2568 (10:44:50)

โครงการคัดกรองมะเร็งลำไส้ (Colonoscopy Screening) Screening Report (Colonoscopy)

ENDOSCOPIST

นพ.นที พักนา

ASSISTANTS

N/A

ATTENDENT

PATIENT IN: 10:44:50

OPERATION TIME : 10:44:50 - 11:00:34 (15 Minutes)

WITHDRAWAL TIME :

INSERTION TIME :

PLACE :

ENDOSCOPE USED : medica SN 00000 [medica]

BRIEF HISTORY :

INDICATION : CRC screening

ANESTHESIA : IV sedation

MEDICATION : N/A

Boston Bowel Prep Score : C (FAILURE)

BOWEL PREPARATION : Poor

TECHNIQUE : None

FINDINGS:

Anal canal:

Internal hemorrhoid

Rectum:

Normal

Sigmoid Colon:

Normal

Descending Colon:

Diverticulum

Splenic flexure:

Normal

Transverse Colon:

Normal

Hepatic flexure:

Normal

Ascending Colon:

Diverticulum

Appendiceal Orifice:

Normal

Cecum:

Normal

Terminal ileum:

Normal

POST-DIAGNOSTIC

K573 Diverticulitis/Diverticulosis/Diverticulum

I842 Internal hemorrhoids without

complication

PROCEDURE

4523 Colonoscopy

COMPLICATION : None Complication

ESTIMATED BLOOD LOSS : N/A

BLOOD TRANSFUSION : N/A

PLAN : N/A



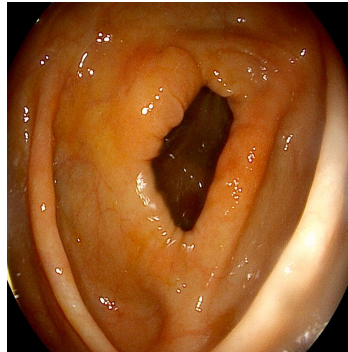

[1]



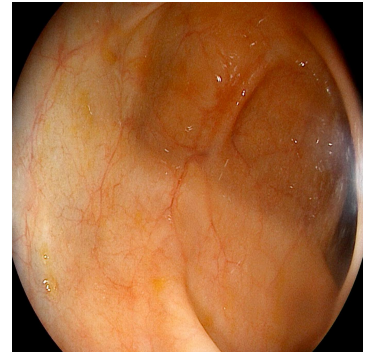

[2]



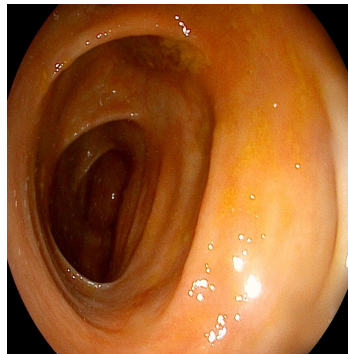

[3]



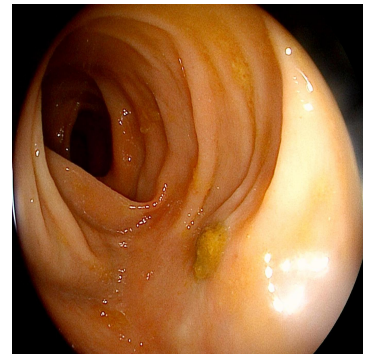

[4]



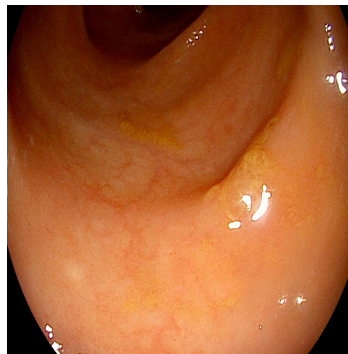

[5]



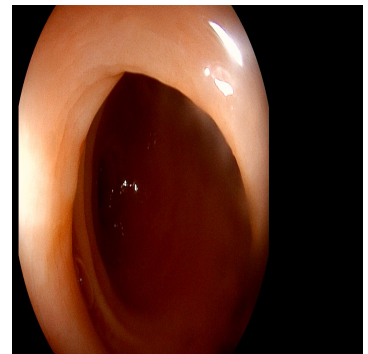

[6]



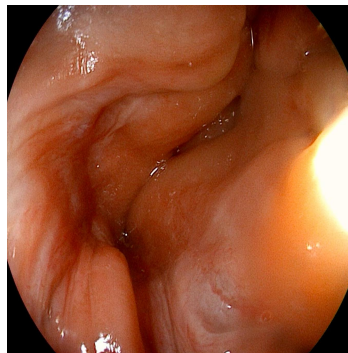

[7]

Signature

นพ.นที พักนา

Reported by EndoCAPTURE