



โรงพยาบาลตาดลิ

ถ.หัตถ์นัย บ้านตาดลิใหญ่ หมู่ 14 ตำบล ตาดลิ อำเภอ ตาดลิ จังหวัด นครสวรรค์ 60140

HN : 876032

Name : นางสาวรณ บุญนาค

Gender : หญิง

Age : 47 ปี

Operation Date : 14-06-2568 (16:16:16)

โครงการคัดกรองมะเร็งลำไส้ (Colonoscopy Screening)

Screening Report (Colonoscopy)

ENDOSCOPIST

นพ.ปวีร์ ทองธารณ์

ASSISTANTS

N/A

ATTENDENT

PATIENT IN: 16:16:16

OPERATION TIME : 16:16:16 - 16:40:54 (24 Minutes)

WITHDRAWAL TIME :

INSERTION TIME :

PLACE :

ENDOSCOPE USED : medica SN 00000 [medica]

BRIEF HISTORY : Iron Deficiency Anemia

INDICATION : Iron Deficiency Anemia

ANESTHESIA : IV sedation

MEDICATION : Propofol 140 mg.

Dormicum 1.5 mg.

Fentanyl 50 mcg.

PRE-DIAGNOSTIC : Iron Deficiency Anemia

Boston Bowel Prep Score : -

BOWEL PREPARATION : Good

TECHNIQUE : None

FINDINGS:

Anal canal:

ulcerlo-proliferative mass
at lower rectum -->
biopsy was done

Rectum:

circumferential nearly
obstruction ulcerlo-
proliferative mass at
recto-sigmoid colon -->
biopsy was done can't
pass scope

Sigmoid Colon: N/A

Descending Colon: N/A

Splenic flexure: N/A

Transverse Colon: N/A

Hepatic flexure: N/A

Ascending Colon: N/A

Appendiceal Orifice: N/A

Cecum: N/A

Terminal ileum: N/A

POST-DIAGNOSTIC

C20 CA Rectum

PROCEDURE

4523 Colonoscopy

4525 Biopsy

COMPLICATION : None Complication

ESTIMATED BLOOD LOSS : N/A

BLOOD TRANSFUSION : N/A

PLAN : N/A



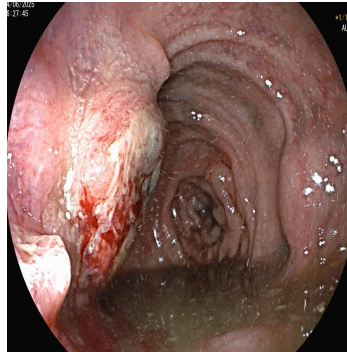

[1]



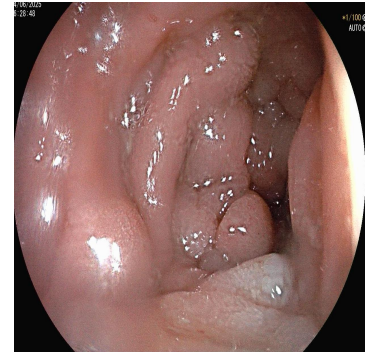

[2]



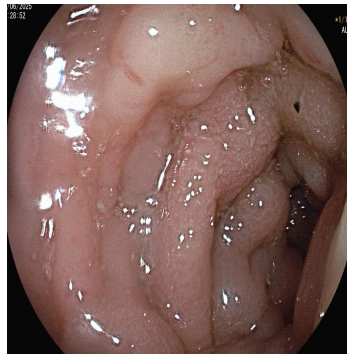

[3]



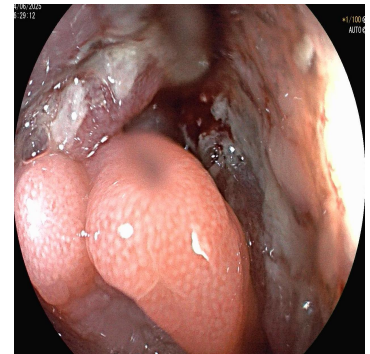

[4]



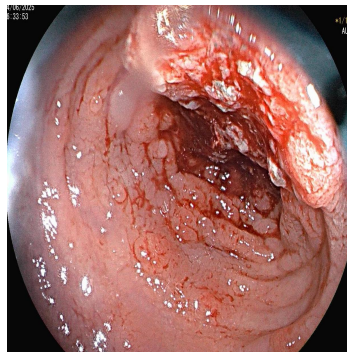

[5]



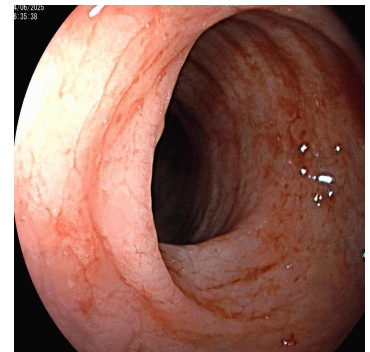

[6]



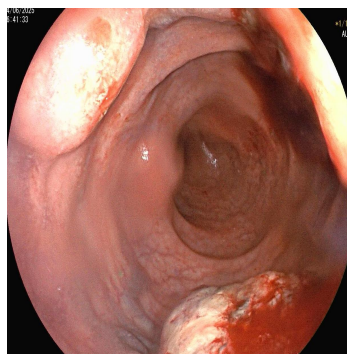

[7]



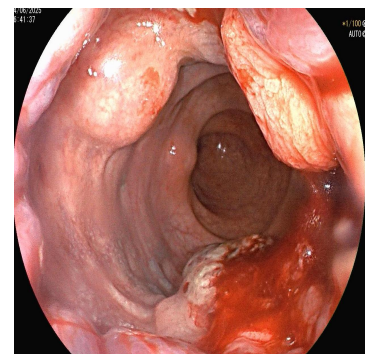

[8]

Signature _____ นพ.ปวีร์ ทองธารณ์

Reported by EndoCAPTURE